



HAL
open science

Efficacité et sécurité de la thermoablation percutanée du carcinome hépatocellulaire chez les patients porteurs de TIPS : une étude monocentrique rétrospective contrôlée

Antoine Dumoutier

► To cite this version:

Antoine Dumoutier. Efficacité et sécurité de la thermoablation percutanée du carcinome hépatocellulaire chez les patients porteurs de TIPS : une étude monocentrique rétrospective contrôlée. Médecine humaine et pathologie. 2022. dumas-03794419

HAL Id: dumas-03794419

<https://dumas.ccsd.cnrs.fr/dumas-03794419>

Submitted on 3 Oct 2022

HAL is a multi-disciplinary open access archive for the deposit and dissemination of scientific research documents, whether they are published or not. The documents may come from teaching and research institutions in France or abroad, or from public or private research centers.

L'archive ouverte pluridisciplinaire **HAL**, est destinée au dépôt et à la diffusion de documents scientifiques de niveau recherche, publiés ou non, émanant des établissements d'enseignement et de recherche français ou étrangers, des laboratoires publics ou privés.

IMPORTANT : OBLIGATIONS DE LA PERSONNE CONSULTANT CE DOCUMENT

Conformément au *Code de la propriété intellectuelle*, nous rappelons que le document est destiné à un **usage strictement personnel**. Les "analyses et les courtes citations justifiées par le caractère critique, polémique, pédagogique, scientifique ou d'information" sont autorisées sous réserve de mentionner les noms de l'auteur et de la source (article L. 122-4 du *Code de la propriété intellectuelle*). Toute autre représentation ou reproduction intégrale ou partielle, faite sans le consentement de l'auteur ou de ses ayants droit, est illicite.

De ce fait, nous vous rappelons notamment que, **sauf accord explicite** de l'auteur de la thèse ou du mémoire, **vous n'êtes pas autorisé** à rediffuser ce document sous quelque forme que ce soit (impression papier, transfert par voie électronique, ou autre). Tout contrevenant s'expose aux peines prévues par la loi.

NANTES UNIVERSITÉ

FACULTÉ DE MÉDECINE

Année : 2022

N°

THÈSE

pour le

DIPLÔME D'ÉTAT DE DOCTEUR EN MÉDECINE

D.E.S de Radiologie et d'Imagerie Médicale

par

Antoine DUMOUTIER

né le 24 août 1994 à Saint-Sébastien-sur-Loire

Présentée et soutenue publiquement le 13 septembre 2022

**EFFICACITE ET SECURITE DE LA THERMOABLATION PERCUTANEE DU
CARCINOME HEPATOCELLULAIRE CHEZ LES PATIENTS PORTEURS DE TIPS :
UNE ETUDE MONOCENTRIQUE RETROSPECTIVE CONTROLEE**

Président : Monsieur le Professeur Éric FRAMPAS

Directeur de thèse : Monsieur le Docteur Aymeric NICOLAS

Membres du jury : Monsieur le Professeur Yann TOUCHEFEU

Monsieur le Docteur Arthur DAVID

Monsieur le Docteur Jérémie MEYER

REMERCIEMENTS

Au président de ce jury, Monsieur le Professeur Éric FRAMPAS : Merci à vous d'avoir accepté de présider ce jury. Merci pour votre enseignement dispensé au cours des années passées, pour votre disponibilité et votre rigueur qui guident mon parcours.

A Monsieur le Professeur Yann TOUCHEFEU : Merci de m'avoir fait l'honneur de participer à ce jury de thèse, pour votre expertise reconnue en oncologie digestive. Soyez certain de ma reconnaissance quant à votre réactivité et votre contribution à la relecture de ce travail.

A Monsieur le Docteur Jérémy MEYER : Merci pour ta participation à ce jury. Par tes compétences professionnelles et tes valeurs humaines, tu es pour moi l'exemple du compagnonnage médical qui m'est si cher, ta présence aujourd'hui m'honore.

A Monsieur le Docteur Arthur DAVID : Merci de m'avoir fait confiance pour mener à bien ce travail. Merci pour ta disponibilité, ta gentillesse et ta pédagogie. Quelques lignes ne suffiront pas à résumer ma gratitude, mais c'est par toi que m'est venu le goût de la radiologie, plus particulièrement de son versant interventionnel, j'en mesure la chance aujourd'hui et aspire modestement à marcher dans tes pas.

A mon directeur de thèse, Monsieur le Docteur Aymeric NICOLAS : Merci Aymeric pour ton engagement total dans ce travail. Ta disponibilité, tes connaissances et ta pertinence ont grandement façonné ce manuscrit. Tes compétences, ta perspicacité et ta simplicité laisseront une trace indélébile dans ma vie professionnelle, assurément une voie à suivre.

A Monsieur le Professeur Bernard PLANCHON, merci pour ces nombreuses années au cours desquelles vous m'avez fait l'honneur de partager vos connaissances. Vous avez considérablement élargi mon regard sur la médecine et êtes l'un des principaux architectes du médecin que je suis. Voyez en ces lignes la reconnaissance d'un disciple envers son mentor.

A Monsieur le Professeur Pierre POTTIER, merci pour votre investissement qui aura marqué ma formation. Merci de m'avoir ouvert les portes de la pédagogie qui restera une passion commune.

A Stéphanie et Christophe, merci à vous deux pour m'avoir transmis le goût de la radiologie interventionnelle au travers de votre excellence. Chacun à votre manière vous avez su faire grandir la passion qui m'anime pour cette discipline. Merci infiniment pour votre gentillesse et votre patience envers l'élève que je suis.

A Adèle, Aurelia, Goulven, Jeanne, Julie, Nadia et Stéphanie, merci pour votre accueil, votre bonne humeur et votre professionnalisme.

A l'équipe de radiologues interventionnels du CHU de Nantes, bien que pour certains nos chemins ne se sont encore que peu croisés, chaque moment passé avec vous renforce mon impatience de travailler à vos côtés.

A l'ensemble des radiologues du service de radiologie centrale et générale, de radiologie pédiatrique et de neuroradiologie du CHU de Nantes, merci pour votre accueil, votre professionnalisme et votre sympathie, et plus particulièrement :

A Renan, merci pour ta bienveillance, ton écoute et la transmission de ton savoir en particulier en imagerie thoracique. Ta capacité à lire dans les septas me laisse toujours pantois, et ce mélange de science et d'intuition est pour moi une grande source d'inspiration.

A Claire, merci pour ta gentillesse, ta patience et ta méticulosité. Ta minutie est pour moi un repère vers lequel j'essaie de tendre sans que cela n'entrave jamais le plaisir de nos discussions, souvent plus légères !

A Olivier, merci pour ta sympathie, ta sincérité et ton rationalisme. Ta sérénité et ton flegme suscitent mon admiration, ton activité me passionne, c'est un privilège d'apprendre à tes côtés.

A Benjamin, Pierre-Louis et Romain, merci de m'avoir permis de découvrir la neuroradiologie, notamment au travers de votre versant interventionnel. Merci aussi pour tous ces midis passés autour du baby-foot. J'en profite pour m'excuser auprès de toi, Romain, pour t'avoir fait ramasser la poussière sous le baby.

A tous les manipulateurs et aides-soignants des services de radiologie du CHU de Nantes, et plus particulièrement à Seb et Arnaud pour qui les relations professionnelles se sont changées en amitié.

A l'ensemble du service de radiologie du CHD de La Roche-sur-Yon, merci de m'avoir accueilli au tout début de mon parcours et de m'avoir formé, et notamment à Philippe, qui gardera une place particulière.

A l'ensemble du service de radiologie du CH de Saint-Nazaire, aux radiologues, Caroline, Jean-François et Marc, et à toute l'équipe de manipulateurs et manipulatrices.

A tous les assistants et chefs de clinique qui m'ont aidé à grandir et progresser, toujours avec beaucoup de prévenance, en premier lieu à Arnaud, mais aussi à Alexandre, Alizé, Bruce, Jérémy, Nicolas et Pierre-Marie.

A mes aînés, tout particulièrement Antoine, Rim et Théophile, avec qui je partage les mêmes appétences radiologiques et qui influencent grandement mon parcours.

A mes amis et co-internes de la promotion 2018, Charles, Geoffrey, Jérôme, Irène, Maty et Thibault, si les moments passés ensemble ont été trop rares, vous retrouver est chaque fois un grand plaisir.

A l'ensemble de mes co-internes, merci pour ces moments passés ensemble, où travail et sourires ont toujours su parfaitement se mêler. Merci tout particulièrement à Basile et Nathanaël, notre semestre nazairien conservera une saveur particulière, et vous rencontrer fut un véritable plaisir.

A Nicolas et Romain, vous citer seulement comme collègues eût été une hérésie, vous citer uniquement comme amis un non-sens. Merci à vous deux pour tout ce que vous m'avez appris et continuez à m'apprendre. Merci surtout pour être devenus de si bons amis. Si nos chemins professionnels se séparent je sais que la route de notre amitié est encore longue.

A Abderrahmane, merci à toi, mon binôme de toujours, mon ami de chaque instant. Sache que personne ne t'a remplacé pour la gestion de mon agenda, ce qui demeure problématique. Travailler à tes côtés fut un honneur et un plaisir.

A Kevin, merci à toi, mon compagnon de galère, de rando, de pêche (si on peut appeler ça comme ça). Notre amitié est aussi précieuse que chaque cheveu qui orne ton crâne.

A Pierre, merci à toi, mon confident. Tes bouclettes ayant disparues mais tes cheveux étant toujours présents la métaphore capillaire ne me vient pas... c'est donc vers ta discrétion que se tourne ma comparaison avec notre amitié : Inestimable.

A Stéphane, merci à toi, mon ami des premiers instants. Simple et vraie, ta personnalité comme notre relation, font de nos trop rares moments passés ensemble une soupe essentielle.

A Thomas, merci à toi, mon acolyte, mon compère. Merci pour tous ces moments partagés (souvent avec légèreté) qui ont cimenté notre amitié, et pour ceux à venir, peut-être plus sobres mais tout aussi heureux qui, nul doute, étofferont encore notre relation.

A tous mes autres amis, et plus particulièrement Axel, Clément, Corentin, Emilie, Guillaume, Mathieu, Nicolas, Pia, Sindy. Merci également à Ann-Rose pour son aide précieuse à la correction.

A Valérie, Pascal, Méline, Manuel, Marceau et Gaspard, merci pour votre accueil et ces moments partagés ensemble qui me sont si chers.

A mes cousins à qui j'ai emboîté le pas, Elodie, Florent et Guillaume, et à Léo à qui je souhaite le même parcours.

A Parrain et Edith, merci pour votre bienveillance et votre soutien.

A Papy Jean-Marie, je suis fier et heureux de partager ces moments avec toi.

A ma sœur, Camille, merci pour ta patience au cours de ces dernières années. Merci aussi pour ta perspicacité, ta franchise et ta répartie, souvent rafraichissantes.

A mes parents, merci pour votre soutien inconditionnel sans lequel rien n'aurait été possible. Merci pour votre amour, votre bienveillance et l'éducation que vous m'avez apportée.

A Camille, merci pour ta patience, ta compréhension et ta prévenance. Rien ne serait pareil sans toi, mon plus grand soutien.

TABLE OF CONTENTS

REMERCIEMENTS	3
LIST OF ABBREVIATIONS	11
PREAMBLE	13
I – Cirrhosis	14
I – 1. Epidemiology	14
I – 2. Etiologies	15
I – 3. Physiopathology	16
I – 4. Hepatic insufficiency	21
I – 5. Portal hypertension	22
II - Hepatocellular carcinoma	28
II – 1. Epidemiology	28
II – 2. Carcinogenesis	28
II – 3. Screening	29
II – 4. Diagnosis	30
II – 5. Treatment	35
III – TIPS	39
III – 1. Background	39
III – 2. Indications	40
III – 3. Contraindications	42
III – 4. Technique and complications	43
III – 5. Physiological changes	44
IV - Percutaneous ablation	46
IV – 1. Background	46
IV – 2. Physical principles	46
IV – 3. Technique and complications	47
IV – 4. Radiofrequency vs Microwaves	49
IV – 5. Thermoablation vs Surgery	50
IV – 6. Combined therapy : TACE and thermoablation	51

EFFICACY AND SAFETY OF PERCUTANEOUS THERMOABLATION OF HEPATOCELLULAR CARCINOMA IN PATIENTS WITH TIPS : A SINGLE-CENTRE RETROSPECTIVE CONTROLLED STUDY	53
I - Introduction	54
II - Methods	56
III - Results	60
IV - Discussion	70
V - Conclusion	75
REFERENCES	76
ANNEXES	100

LIST OF ABBREVIATIONS

AAV2 : Adeno-Associated Virus 2
AFP : Alpha-Feto-Protein
Akt : Protein kinase B
ALAT : Alanine Aminotransferase
ALP : Alkaline Phosphatase
ASAT : Aspartate Aminotransferase
APOE : Apolipoprotein E
BCLC : Barcelona Clinic Liver Cancer
CD : Cluster of Differentiation
CI : Confidence Interval
CT : Computed Tomography
DAMP : Damage-Associated Molecular Patterns
DFS : Disease Free Survival
EASL : European Association for the Study of the Liver
EFNA1 : Ephrin A1
ENT : Ear, Nose, Throat
GGT : Gamma-glutamyltransferase
GI : Gastro-Intestinal
GST : Glutathione S-Transferase
HBV : Hepatitis B Virus
HCV : Hepatitis C Virus
HCC : Hepatocellular Carcinoma
HDL : High Density Lipoprotein
HSD_{17B13} : 17 β -Hydroxysteroid dehydrogenase type 13
HVPG : Hepatic Venous Pressure Gradient
IL : Interleukin
INR : International Normalized Ratio
IRE : Irreversible Electroporation
LDL : Low Density Lipoprotein

LIRADS : Liver Imaging Reporting And Data System
MELD : Model for End-Stage Liver Disease
MRI : Magnetic Resonance Imaging
NAFLD : Non-Alcoholic Fatty Liver Disease
NASH : Non-Alcoholic Steato-Hepatitis
NO : Nitric Oxide
OECD : Organisation for Economic Co-operation and Development
OR : Odds Ratio
OS : Overall Survival
PACS : Picture Archiving and Communication System
PAMP : Pathogen-Associated Molecular Patterns
PAPm : Mean Pulmonary Artery Pressure
PDGF : Platelet-Derived Growth Factor
PEIT : Percutaneous Ethanol Injection Therapy
PI3K : Phosphoinositide 3-Kinase
PNPLA3 : Patatin-like phospholipase domain-containing protein 3
PRR : Pattern Recognition Receptor
PS : Performance Status
PT : Prothrombin Time
PTFE : Poly-Tetra-Fluoro-Ethylene
SIR : Society of Interventional Radiology
TACE : Trans-Arterial ChemoEmbolization
TARE : Trans-Arterial RadioEmbolization
TGF : Transforming Growth Factor
TIPS : Transjugular Intrahepatic Portosystemic Shunt
TNF : Tumor Necrosis Factor
TNM : Tumor Node Metastasis
US : UltraSound
VEGF : Vascular Endothelial Growth Factor
Wnt : Wingless and Int-1

PREAMBLE

I – Cirrhosis

I – 1. Epidemiology

Liver cirrhosis is a worldwide preoccupation and a heavy burden in both low-income countries and high-income countries. Mortality has been increasing in the last decades causing more than 1.3 million deaths in 2017¹. The Global Burden of Disease Study 2017 estimated over than 120 million prevalent cases of cirrhosis worldwide¹. Poynard and *a*² have estimated a prevalence of around 2.8% concerning advanced fibrosis in a general population aged 40 years or older in France.

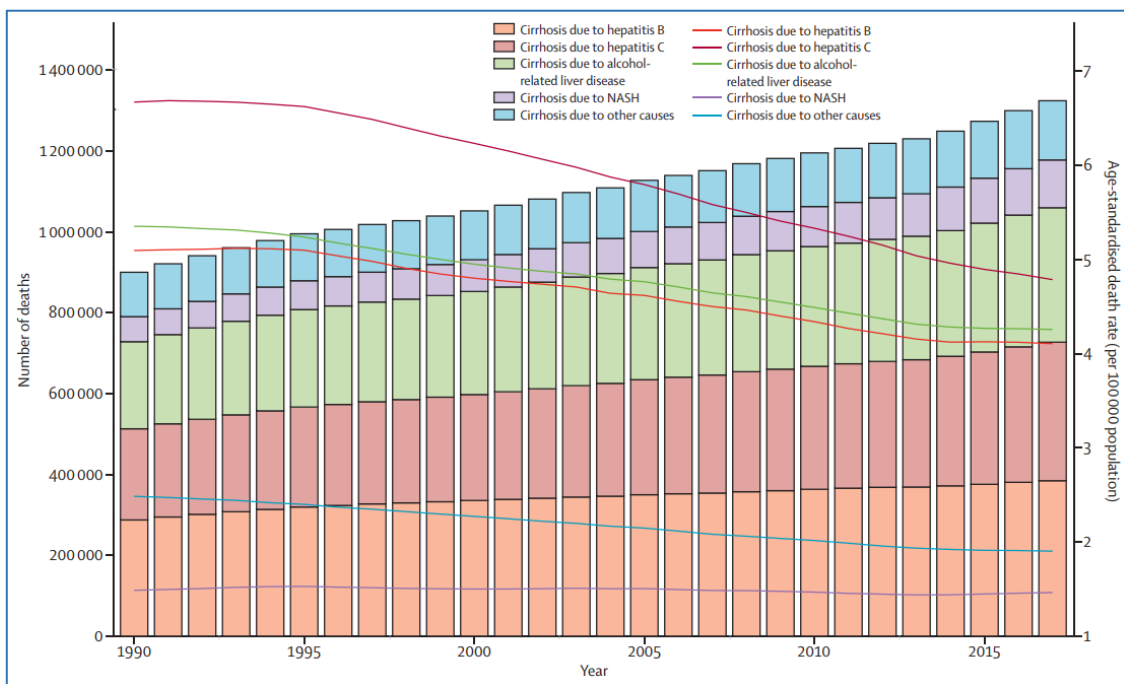

Figure 1 : Number of deaths and age-standardised death rates at the global level by cause of cirrhosis, 1990–2017
Bars refer to number of deaths in each year. Lines refer to age-standardised death rate in each year
From GBD 2017 Cirrhosis Collaborators¹

To our knowledge, there are very few medico-economic data on the impact of cirrhosis. Spanish authors encountered a difference of nearly 700 € per year of medical expense between an early fibrosis stage patient and an advanced fibrosis stage patient known for Non-Alcoholic Fatty Liver Disease (NAFLD)³. We also know that 7614 liver transplantations were performed in 2017 in Europe, more than half due to cirrhosis, and a liver transplantation

cost is estimated over 100 000 U\$ in OECD countries⁴ (only costs related to the liver transplantation and the initial hospital stay following transplantation).

In 2019 in France, 120 million euros were dedicated to beating addictions related to psychoactive substances, including 8.9 million in the fight against alcohol⁵. Alcohol misuse represents an annual medical cost of 8.6 billion euros and an estimated social cost of 120 billion euros in 2010⁶.

1 – 2. Etiologies

The etiologies of cirrhosis are extremely broad although dominated by 3 main causes : alcohol misuse, viral hepatitis, and Non-Alcoholic SteatoHepatitis (NASH).

Alcoholic cirrhosis is a complication that affects between 5 to 10% of patients with alcohol misuse (the risk increases substantially above 3 drinks per day), while patients with a metabolic syndrome have a risk of progression to cirrhosis of 1 to 2%. Very often these two risks co-exist and potentiate each other¹.

Viral hepatitis will be responsible for a chronic infection in 5 to 90% of cases depending on the age of the patient for hepatitis B, and in nearly 80% of cases of hepatitis C. Progression to cirrhosis occurs in up to 40% of untreated patients with hepatitis B and up to 20% with hepatitis C¹.

Other causes are based on genetic predisposition, such as hemochromatosis, which causes iron overload, particularly in the liver, and which can cause cirrhosis in 2 to 4% of cases; Wilson's disease, which causes copper overload; and alpha-1 antitrypsin deficiency. A small percentage of cirrhosis is also induced by dysimmune causes, such as autoimmune hepatitis, primary biliary cirrhosis or sclerosing cholangitis.

However, the risk of progression to cirrhosis differs in each individual and genetic factors could influence the hepatic response to these various aggressions. Indeed, several single-nucleotide polymorphisms have been identified⁷, the I148M variant of PNPLA3 has the largest effect, increasing the risk of non-alcoholic fatty liver disease, NASH, alcoholic cirrhosis, and hepatocellular carcinoma by two to three times^{8,9}. Few variants, for example in the HSD17B13 gene, EFNA1 gene or APOE gene seem to be protective against cirrhosis^{7,10}.

In Western Europe, almost 48% of male patients who died from cirrhosis were affected by alcohol intoxication¹, while 21% were related to a hepatitis C viral infection, 9% to a hepatitis B viral infection and 12% to NASH (This data is expected to increase as NAFLD is now considered the principal liver disease¹¹). Almost 15% of cirrhotic patients died from another cause of liver disease.

These percentages are very heterogeneous at an international level : according to global data, hepatitis B and C as well as alcohol are each responsible for about 25% of death due to cirrhosis, while in West Africa hepatitis B accounts for nearly 50% of cases and in East Asia hepatitis C is responsible for over 40% of cases¹.

1 – 3. Physiopathology

The different etiologies responsible for cirrhosis generate hepatic aggression, both parenchymal and vascular, resulting in inflammatory phenomena. This inflammation is at the origin of hepatocyte destruction but also the remodelling of sinusoidal vascularisation associating defenestration or capillarization¹²⁻¹⁴, which leads to hypoxaemia and then fibrogenesis¹⁵ and vasoconstriction¹⁶⁻¹⁸.

Hepatocyte destruction is one of the factors responsible for hepatocellular insufficiency, which is clinically expressed, for example, by hepatic encephalopathy. The various elements of sinusoidal remodelling are responsible for an increase in vascular resistance within the portal network, which is called portal hypertension. This leads to angiogenesis which allows the opening of intrahepatic but also extrahepatic porto-systemic shunts.

Once the cirrhosis stage is reached, several elements such as chronic inflammation, immunosuppression and a modification of gut microbiota¹⁹ conducive to bacterial translocations will reinforce the above-mentioned phenomena by promoting splanchnic vasodilatation.

1 – 3.a. Hepatic sinusoid

The liver sinusoid is a vascular structure that can be considered as the hepatic capillary. Nevertheless, it has many differences from a "classical" capillary. The liver sinusoid is a vascular bed where the portal flow and the hepatic arterial flow meet. It is bordered by a barrier comprising an endothelium which is made up of sinusoidal endothelial cells which have the particularity of being riddled with "cytoplasmic holes" allowing exchanges with the hepatocytes. This is what confers the hepatic sinusoid the property of a fenestrated/discontinuous capillary. This barrier is also made up of Kupffer cells, which adhere to the endothelium within the sinusoidal lumen. Below this endothelium there is a space called the space of Disse which separates the endothelium and the hepatocytes. Within the space of Disse are star cells also called Ito cells.

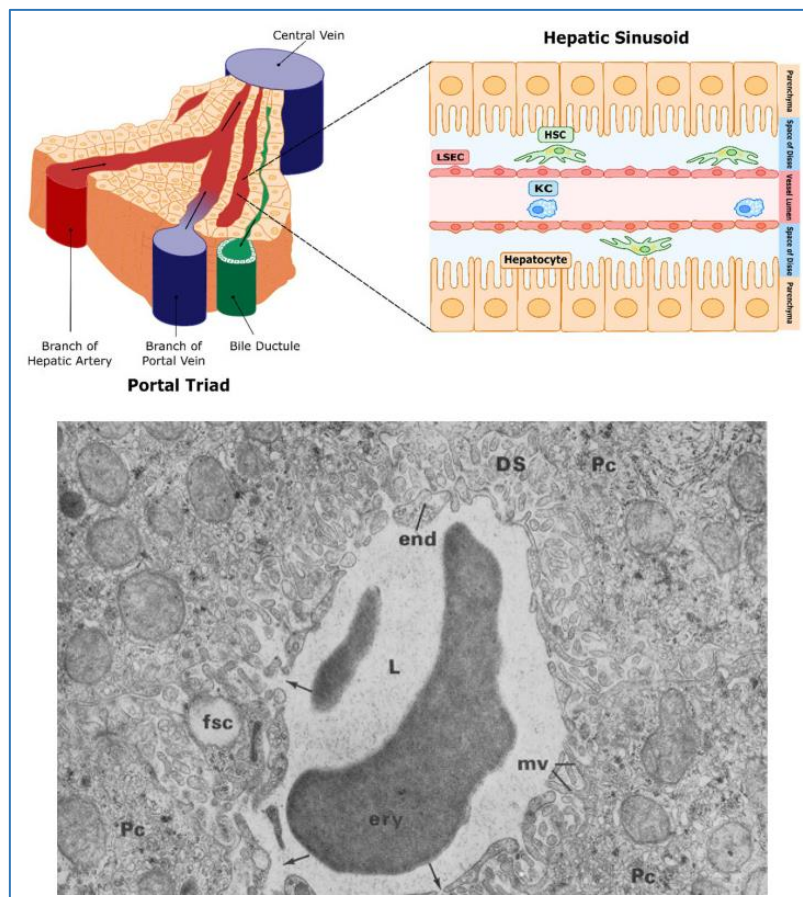

Figure 2 (top) : Representation of an hepatic acinus (left) and an hepatic sinusoid (right), from Gibert-Ramos and al²⁰

HSC : Hepatic stellate cell; LSEC : Liver sinusoidal endothelial cell; KC : Kupffer cell

Figure 3 (bottom) : Electron microscopic study of an hepatic sinusoid (x16 000), from Wisse and al¹⁴

L : Sinusoid lumen; ery : Erythrocyte; end : Liver sinusoidal endothelial cell; mv : Microvilli from hepatocyte ; DS : Space of Disse; Pc : Parenchymal cell (hepatocyte)

Sinusoidal endothelial cell

Sinusoidal endothelial cells contain pores or windows measuring approximately 100 nm and occupying 20% of the cell surface, these pores are not randomly arranged on the cell surface but grouped together in the form of “sieve plates”¹⁴.

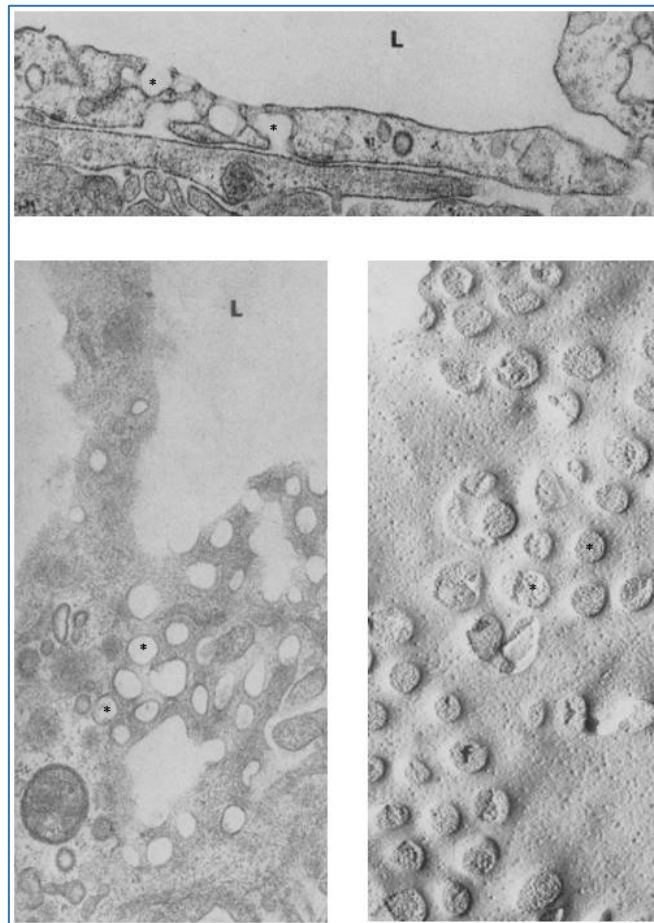

Figure 4 (top) : Electron microscopic study of an hepatic sinusoid (x37 000), longitudinal view of pores(*) and sieve plates on an hepatic endothelial cell

Figure 5 (bottom left) : Electron microscopic study of an hepatic sinusoid (x40 000), transversal view of pores(*) and sieve plates on an hepatic endothelial cell

Figure 6 (bottom right) : Electron microscopic study of an hepatic sinusoid (x41 500), transversal view of pores(*) and sieve plates on an hepatic endothelial cell
From Wisse and al¹⁴

These cells have multiple roles, the first being the patency of certain molecules allowed by the fenestration and the absence of a basement membrane. This includes lipid clearance and that of molecules such as chylomicrons, HDL or LDL, or thus many nanoparticles and metabolites²¹⁻²³.

It also has an immune role through its participation in viral and antigenic clearance as well as that of certain immunoglobulins such as IgG^{24,25}. This immune valence is also reflected in the expression of PRR (Pattern Recognition Receptor) allowing the recognition of PAMP (pathogen-associated molecular patterns) and DAMP (damage-associated molecular patterns) and thus the initiation of mechanisms related to innate immunity. Endothelial cells also play a key role in adaptive immunity by acting as antigen-presenting cells or by participating in the activation of CD4+ and CD8+ T cells^{26,27}.

Kupffer cell

Kupffer cells adhere to endothelial cells on their endoluminal side and are part of the macrophages whose main role is to phagocytose foreign debris and particles from the portal system as they pass through the liver. They assist endothelial cells in their role of lipid, protein and nanoparticle clearance. They are also involved in the phagocytosis of apoptotic cells in the circulation such as erythrocytes. These cells naturally play an anti-inflammatory role by filtering the passage of immunoreactive substances from the gastrointestinal tract but also by producing anti-inflammatory molecules such as IL-10²⁸.

Hepatic stellate cell

Hepatic stellate cells, also known as Ito cells, are located in the space of Disse. Their basal function is not well understood, but it seems that they play a role of antigen presenting cells. Their role in the pathophysiology of hepatic fibrosis is much better identified as they are one of the key elements²⁹.

Hepatocyte

Hepatocytes are the main hepatic parenchymal cells, accounting for about 80% of liver mass. They are cubic cells of about 30µm on a basal side and have multiple villi to increase their exchange surface.

They have a central role in the production and storage of certain proteins, including albumin, fibrinogen and certain coagulation factors. They metabolise numerous lipid or carbohydrate structures from the portal network to produce cholesterol, fatty acids and bile salts. Finally, hepatocytes have a fundamental role in the metabolism and detoxification of

certain exogenous molecules such as drugs, but also of many endogenous molecules such as steroids or the transformation of ammonia into urea prior to its elimination.

1 – 3.b. Cellular remodelling

Sinusoidal endothelial cell

The changes associated with liver disease, particularly cirrhosis, result in a reduction in cytoplasmic pores, which is referred to as defenestration or capillarisation. In addition, patients with cirrhosis develop a subendothelial basement membrane³⁰. During aggression, endothelial cells are also capable of secreting a pro-fibrosing substance, IL-33, which initiates the activation of star cells³¹. These phenomena lead to impaired substrate exchange and are considered major contributing factors for hepatic dysfunction in liver cirrhosis³².

Kupffer cell

Kupffer cells can be stimulated by many phenomena, such as alcohol, liver infections or high-fat diets which polarize phenotype Kupffer cell production from M2-cells (anti-inflammation) to M1-cells (pro-inflammation). This results in the production of substances such as TGF- β , TNF- α or Fas ligand that will attack hepatocytes, initiate star cell activation and promote an overall inflammatory atmosphere conducive to fibrinogenesis³³⁻³⁵.

Hepatic stellate cell

Under the action of multiple substances, such as TGF- β , TNF- α , IL-1 or PDGF, stellate cells will go from a quiescent state to an activated state which is characterised by cell proliferation, a transformation into myofibroblasts and the production of collagen and other extra-cellular matrix building blocks³⁶.

Hepatocyte

Hepatocytes are the target of multiple hepatotoxic agents which, regardless of their origin, will promote hepatocyte apoptosis and trigger cell regeneration phenomena. Hepatocytes undergoing damage will be at the origin of the synthesis and release of oxidative and pro-fibrosing substances participating in the activation of star cells³⁷.

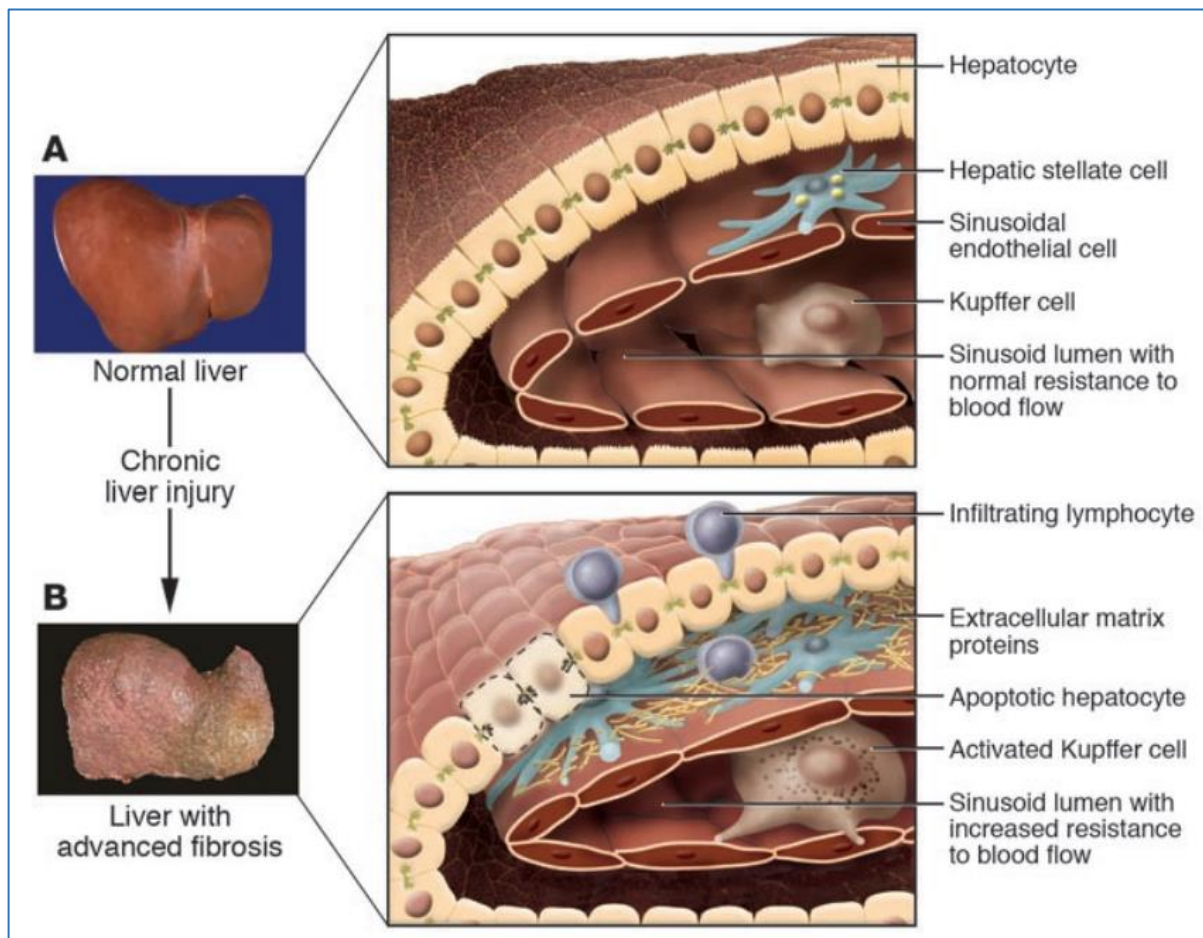

Figure 7 : Modification in an hepatic sinusoid architecture in a liver with fibrosis, from Brenner and al³⁸

I – 4. Hepatic insufficiency

Hepato-cellular insufficiency is a set of symptoms reflecting the failure of hepatocytes, which may be haematological, neuro-psychological, mucocutaneous or endocrine.

I – 4.a. Haematological manifestations

Clinically they are not always noticeable but can be expressed for example, by ecchymosis, haematomas or epistaxis. They are most often part of a context of a lowered prothrombin level, itself secondary to the decrease in the concentration of coagulation factors, primarily factor V which is the only non-vitamin K-dependent factor of the extrinsic path.

[1 – 4.b. Neuropsychological manifestations](#)

The most represented neuro-psychological disorder is hepatic encephalopathy, secondary to the accumulation of neurotoxic substances insufficiently metabolised by the hepatocytes. It is distinguished in 4 clinical stages, ranging from flapping tremor to coma, passing through stages of confusion.

[1 – 4.c. Mucocutaneous manifestations](#)

Stellate angiomas with a thoracic tropism are common. The extremities are also affected, with palmar erythrosis and onychonychia being described. These symptoms may also be associated with foetor hepaticus and mucocutaneous jaundice.

[1 – 4.d. Endocrine Manifestations](#)

Cirrhosis causes disorders in the metabolism of steroidal molecules, resulting in changes in secondary sexual characteristics : gynecomastia, hypogonadism, and depilation in men; breast atrophy and secondary amenorrhea in women.

[1 – 5. Portal hypertension](#)

A portal venous system is considered to be the accumulation of blood from one capillary system to a second capillary system, through the veins, without passing through the heart.

The largest in the human body is the portal-hepatic system, which is often referred to as the portal system, although it is not the only one. The portal venous system is responsible for carrying much of the blood from the gastrointestinal tract (from stomach to upper third of the rectum) to the liver. It is also responsible for splenic, pancreatic, vesicular and mesenteric fat venous drainage. Anatomically, the portal vein consists in the confluence of the superior mesenteric vein and the spleno-mesenteric confluence, which corresponds to the union of the inferior mesenteric vein and the splenic vein. Other smaller veins join these venous confluences, such as the right and left gastric veins, the para-umbilical vein and the cystic vein.

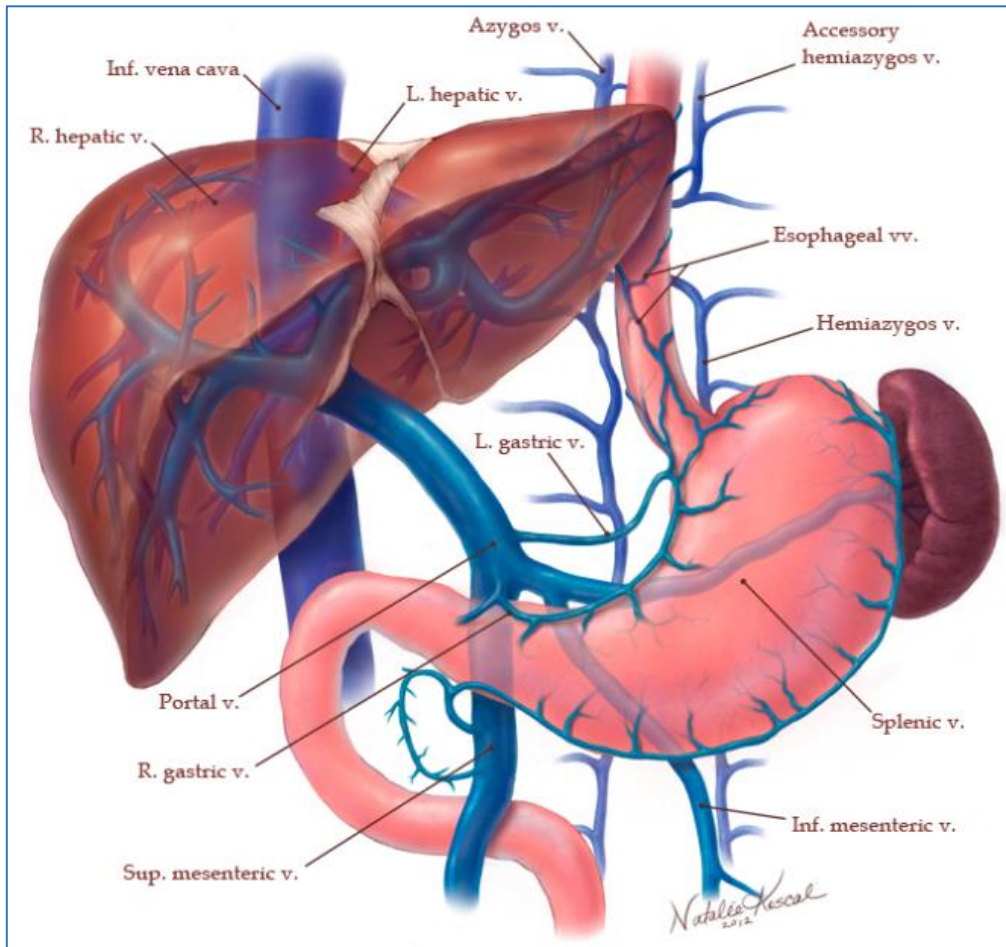

Figure 8 : Portal anatomy, from medicalart.johnshopkins.edu, by Natalie Koscal

Portal hypertension results in an increase in the pressure gradient between the inferior vena cava and the portal vein, which is known as the porto-systemic pressure gradient. This gradient is normally between 1 and 5 mmHg. The clinical repercussions of portal hypertension can be expressed over 12 mmHg³⁹.

1– 5.a. Etiologies

The causes of portal hypertension can be divided into 3 groups :

- Suprahepatic block : This is most often due to the occlusion of the suprahepatic veins, often as a result of thrombosis, known as the Budd-Chiari syndrome. Portal hypertension secondary to stenosis/occlusion of the superior vena cava, right heart disease or constrictive pericardial damage may also be present;

- Infrahepatic block : This is most often due to thrombosis or compression of the portal vein;
- Intrahepatic block : Within intrahepatic blocks, the most frequent cause by far is cirrhosis with sinusoidal involvement. However, there are pre-sinusoidal (bilharzia, granulomatosis, primary biliary cirrhosis, idiopathic portal hypertension) and post-sinusoidal (veno-occlusive disease) disorders;



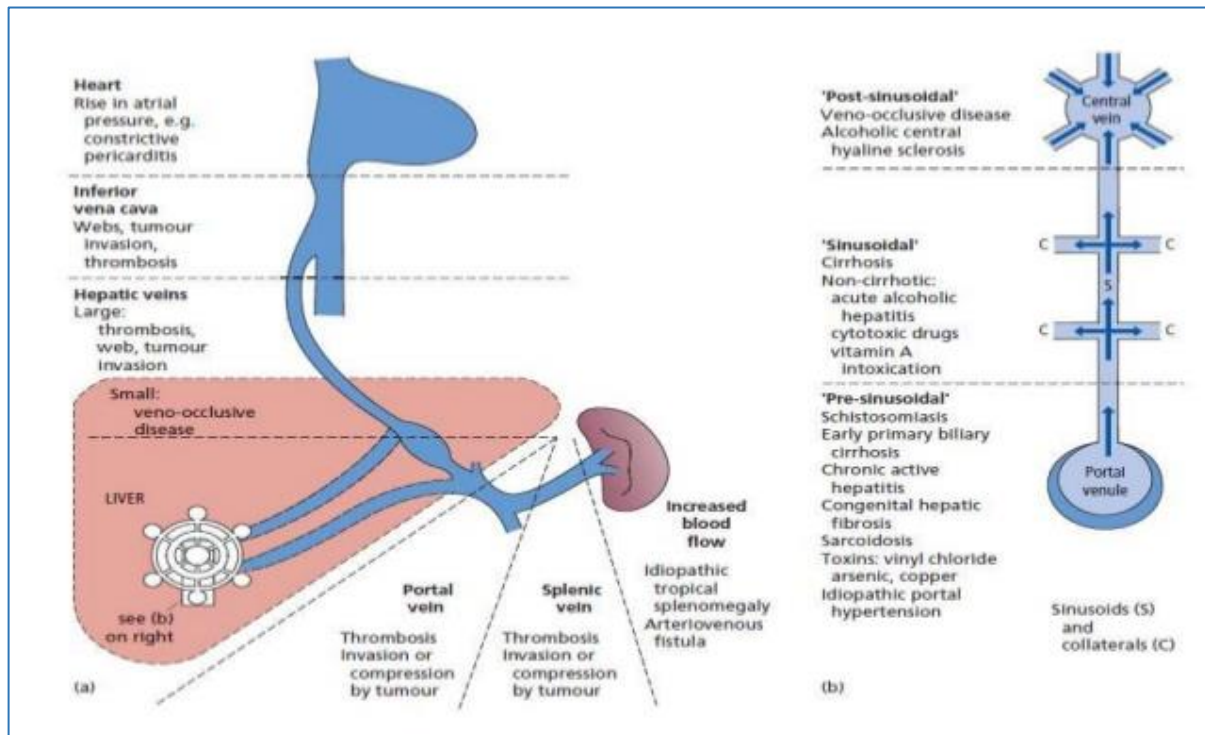

*Figure 9 : Etiologies of portal hypertension, from humanbodyanddiseases.com
(a) Suprahepatic and Infrahepatic etiologies
(b) Intrahepatic etiologies*

1 – 5.b. Physiopathology

For a long time, the mechanism of portal hypertension in cirrhosis was explained by an increase in portal pressure secondary to hepatic fibrosis and regenerative nodules. However, this increase in pressure now appears to be multi-factorial, combining fibrosis remodelling, contraction of activated hepatic star cells⁴⁰ and endothelial dysregulation with changes in the secretion of vasoactive substances (decrease in the vasodilator substance NO and increase in vasoconstrictor substances such as endothelin, thromboxane and VEGF)^{18,41}.

Portal hypertension is also involved in the vasodilatation of the splanchnic network, resulting in increased portal flow. Variations of systemic flow in cirrhosis is still debated, first theories claimed that cirrhosis was associated with peripheral vasodilatation and a hyperdynamic circulation^{42,43}. Nonetheless, decreased blood flow has been demonstrated in the peripheral limbs, renal and cerebral macrovasculature of patients with liver disease^{44,45}. Newby and Hayes propose a contrary theory according to which splanchnic vasodilatation would be responsible for "arterial steal" and porto-systemic shunts would be responsible for "venous steal". The whole would generate the activation of peripheral vaso-constrictive phenomena such as the renin-angiotensin-aldosterone system, notably responsible for tissue hypoperfusion⁴⁶, which can lead to failure, as seen in the hepato-renal syndrome. It will also result to hydro-sodium retention.

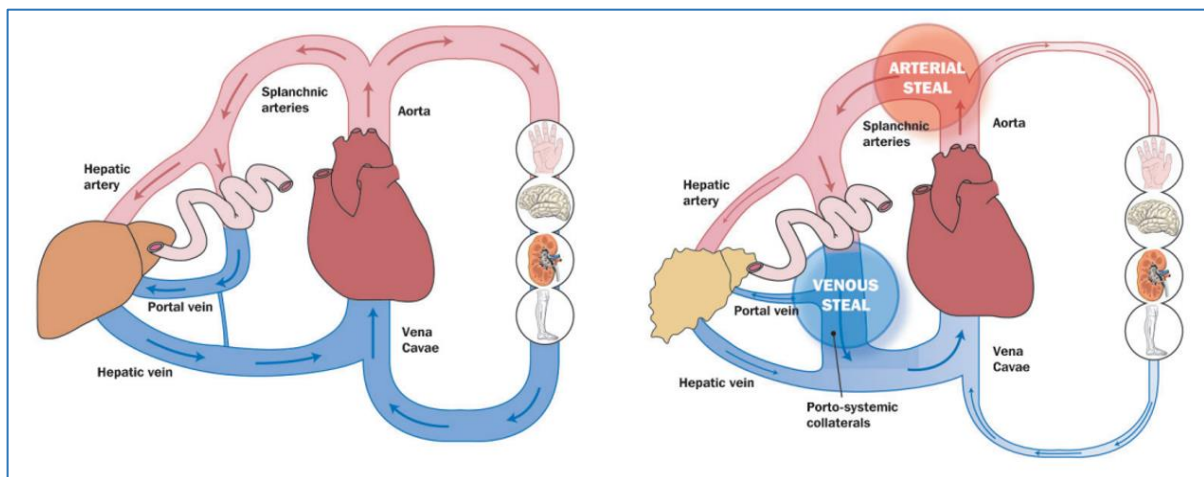

Figure 10 : Representation of splanchnic steal phenomena according to Newby and Hayes theory, with normal circulation (on the left) and steal phenomena in patients with cirrhosis and portal hypertension (on the right), from Newby and al⁴⁶

1 – 5.c. Symptoms and complications

One of the main symptoms is ascites, which is intraperitoneal transudate that can result in an increase in abdominal circumference.

One of the main consequences of portal hypertension is also the appearance of porto-systemic venous shunts, due to the hyperpressure but also to the secretion of substances such as VEGF allowing angiogenesis³⁹. Clinically this can be seen in the form of subcutaneous shunts, or endoscopically by oesophageal varices.



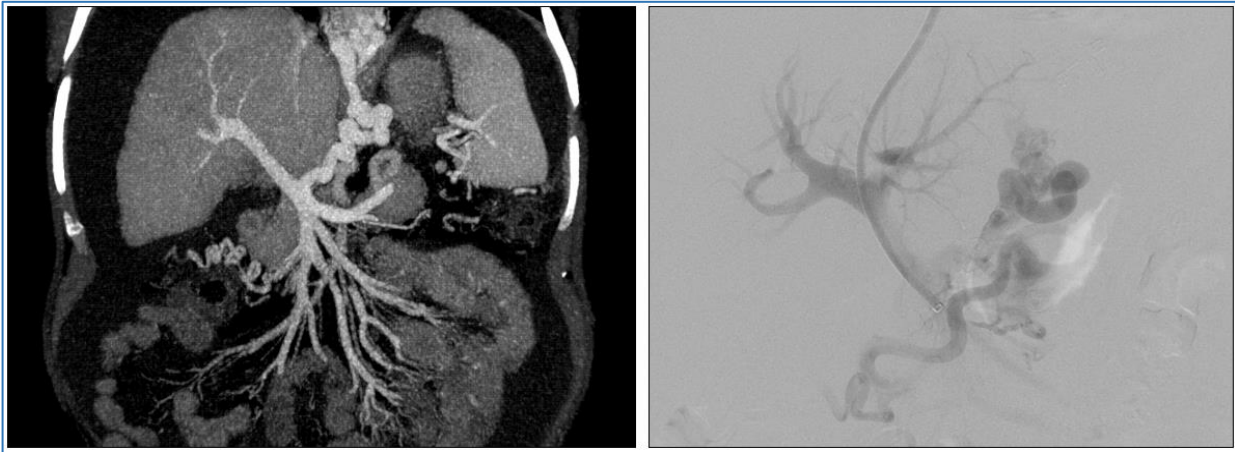

Figure 11 : Portal hypertension : Porto-systemic venous shunts via gastric and oesophageal varices seen in CT (left) and portography (right).

Venous congestion is also responsible for an increase in splenic volume, regularly resulting in splenomegaly. The latter may be the cause of cell and platelet consumption, known as hypersplenism, which can lead to anaemia and/or thrombocytopenia.



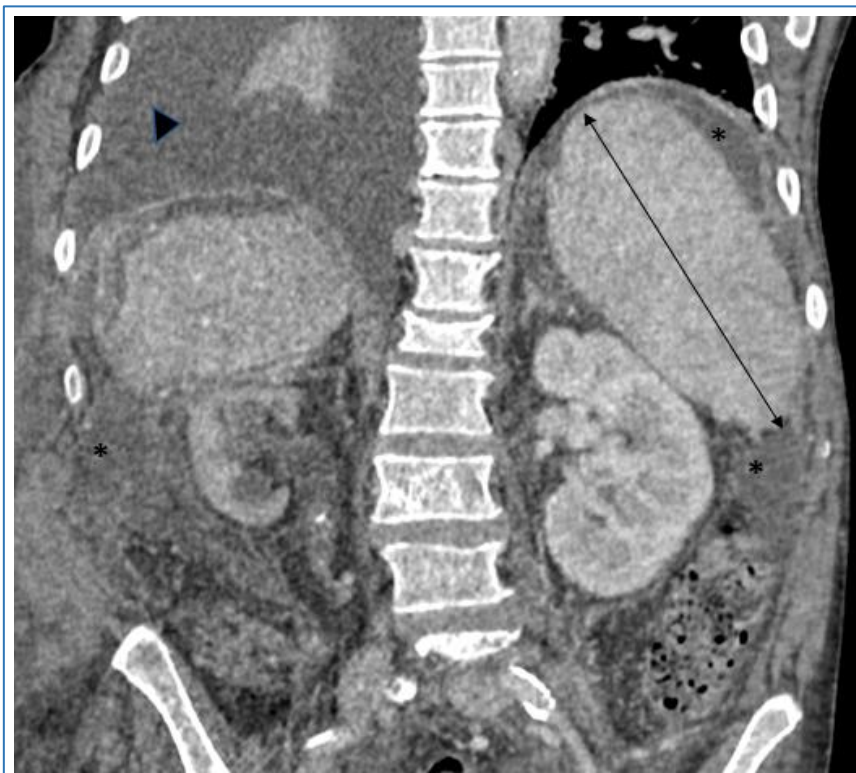

Figure 12 : Portal hypertension : Pre-TIPS scan of one of the patients in our cohort showing right hydrothorax (arrowhead), diffuse ascites (asterisks) and splenomegaly (arrow).

The complications can be just as diverse :

- Thrombotic, primarily involving the portal trunk, it is favoured by a disequilibrium of Virchow's triad with venous stasis and potential endothelial damage.
- Haemorrhagic, in most cases related to ruptures of oesophageal varices.
- Neuro-psychological, in addition to hepatocellular insufficiency, porto-systemic shunts contribute to the increase in ammoniaemia.
- Finally, nephrological, since the activation of the renin-angiotensin-aldosterone system contributes to water retention and hyponatremia. But above all, when the adaptive mechanisms are exceeded, renal arterial and arteriolar vasoconstriction can lead to failure and hepato-renal syndrome.

Management of these complications includes preventive and active therapies such as β -blockers, diuretics, lactulose, embolisation or ligation of oesophageal varices, TIPS.

II - Hepatocellular carcinoma

II – 1. Epidemiology

According to the 2020 GLOBOCAN report, liver cancer is the 7th most common cancer in terms of incidence and the 2th most common in terms of mortality, causing around 830,000 deaths annually⁴⁷. Hepatocellular carcinoma (HCC) accounts for approximately 90% of primary liver cancers⁴⁸.

The main risk factors for HCC are well-defined, with cirrhosis as the main risk factor, but also alcohol abuse, viral infections such as HBV, HCV⁴⁹ or adeno-associated virus 2 (AAV2)⁵⁰, metabolic syndrome, smoking and inhalation of aflatoxin B1 (a fungal carcinogen). The risk of developing HCC at 5 years in a cirrhotic patient varies from 4 to 30% depending on the etiology of the cirrhosis⁵¹.

Many articles dealing with the subject show that adult patients with HCC are almost exclusively sporadic, with the presence of at least one non-genetic risk factor for HCC, such as alcohol abuse or chronic infection with HCV or HCV. Nevertheless, some susceptibility genes for encoding glutathione S-transferases (GSTs) such as GSTM1 and GSTT1 may be over-represented in patients with HCC⁵².

II – 2. Carcinogenesis

Several mechanisms affecting carcinogenesis in HCC are suspected :

Carcinogenesis seems to be induced by changes in the microenvironment. Indeed, the activation of hepatic star cells leads to the production of pro-inflammatory and oxidative molecules that can alter hepatocyte proliferation and promote tumour formation.

The cirrhotic state is therefore responsible for a decrease in the proliferation capacity of hepatocytes, and certain studies in animals show that the molecules responsible for the decrease in proliferation accelerate carcinogenesis^{53,54}. Indeed, the molecule p21 is overexpressed in cirrhotic patients and interferes with p53 inducing cell cycle arrest and senescence in response to telomere shortening^{53,55}.

Telomere shortening limits the capacity of cell proliferation and regeneration resulting in the presence of multiple senescent hepatocytes. When telomeres reach a limit in length, chromosomal damage can therefore be the cause of senescence but also cell cycle arrest and apoptosis^{53,56,57}.

Finally, there are also hypotheses based on changes in the macro-environment, according to which the liver mass must match the available space in the abdomen. Thus, the loss of liver mass observed in cirrhosis should be compensated for and would be associated with the secretion of growth factors that could promote carcinogenesis⁵³.

These modifications are involved in both the activation and the removal in inhibition of carcinogenic pathways such as Wnt/ β -catenin or PI3K/Akt^{53,58}.

II – 3. Screening

The diagnosis of HCC can be made in three ways. Firstly, by an incidental finding on imaging performed in another indication; secondly in a symptomatic context (abdominal pain, altered general condition, deterioration in liver function); and thirdly, more frequently as part of regular surveillance in patients with cirrhosis or chronic HBV infection.

Indeed, several studies have demonstrated survival benefit in association with HCC surveillance, early detection, and the possibility of curative treatment. One of the most significant studies is a Chinese study of more than 18,000 patients which found a 37% reduction in mortality in a population receiving regular imaging follow-up^{59,60}.

Thus, after analysis of several studies regarding the benefit for the patient but also the annual cost of examinations, the recommendations have agreed on ultrasound imaging monitoring of cirrhotic patients⁶¹. Regarding the frequency of monitoring, it has been clearly demonstrated that there is a gain in survival when monitoring is performed every 6 months compared to annual monitoring, whereas monitoring every 3 months does not show any impact on survival.

However, these recommendations are regularly challenged by new data in the literature, in particular the relevance of sonography monitoring whose sensitivity, in addition to being operator-dependent, is very much reduced in obese and poorly echogenic patients who are over-represented in NASH patients. Thus, although it seems clear that cross-sectional

imaging techniques such as CT or MRI outperform sonography in terms of sensitivity^{62,63}, their inclusion in recommendations is tempered by their accessibility, exposure to ionising radiation and the injection of a contrast agent as well as by certain medico-economic studies.

Today the European recommendations are therefore : biannual US-imaging monitoring, for cirrhotic patients, non-cirrhotic HBV patients at intermediate or high risk of HCC²⁶ and non-cirrhotic F3 patients.

One of the major areas of research concerns the improvement of screening using blood biomarkers. Currently, the measurement of a marker called alpha-feto-protein has become a frequent practice. Indeed, in association with ultrasound screening, it would increase diagnostic performance between 6 and 18%⁶⁴. However, it is also associated with an increase in false positives and an 80% increase in the economic cost of HCC diagnosis⁶⁵, which thus makes it impossible to establish recommendations for AFP analysis in all patients according to the EASL.

Johnson and *al*⁶⁶ proposed the development of a new score called GALAD composed of 5 factors : gender (G), age (A), AFP-L3 (L), AFP (A) and des-gamma-carboxy prothrombin (D), which, according to their statistics, allows the detection of early HCC with a sensitivity of 86% and specificity of 89%. Several studies confirm this high diagnostic performance which could allow a more important place for these biological markers in HCC screening as a replacement or complement to current radiological strategies⁶⁷⁻⁶⁹. Nonetheless, at present, none of these tests can be recommended for surveillance of patients at risk of developing de novo HCC⁷⁰.

II – 4. Diagnosis

The role of imaging in the diagnosis of HCC has been central since the early 2000s when the non-invasive diagnosis of HCC was accepted in response to a well-defined and typical diagnostic pattern^{71,72}. This non-invasive diagnosis is validated exclusively in cirrhotic patients based on a higher pre-test probability of developing HCC than in the general population but also on histological and pathophysiological data regarding hepatic vascular and tumour changes^{73,74}.

Non-invasive diagnosis of HCC now requires injected imaging, which, regardless of the modality, generally finds the same pattern, *i.e.* a hypervascular nodule at the late arterial time (wash-in), followed by wash-out at the portal or late time (EASL criteria).

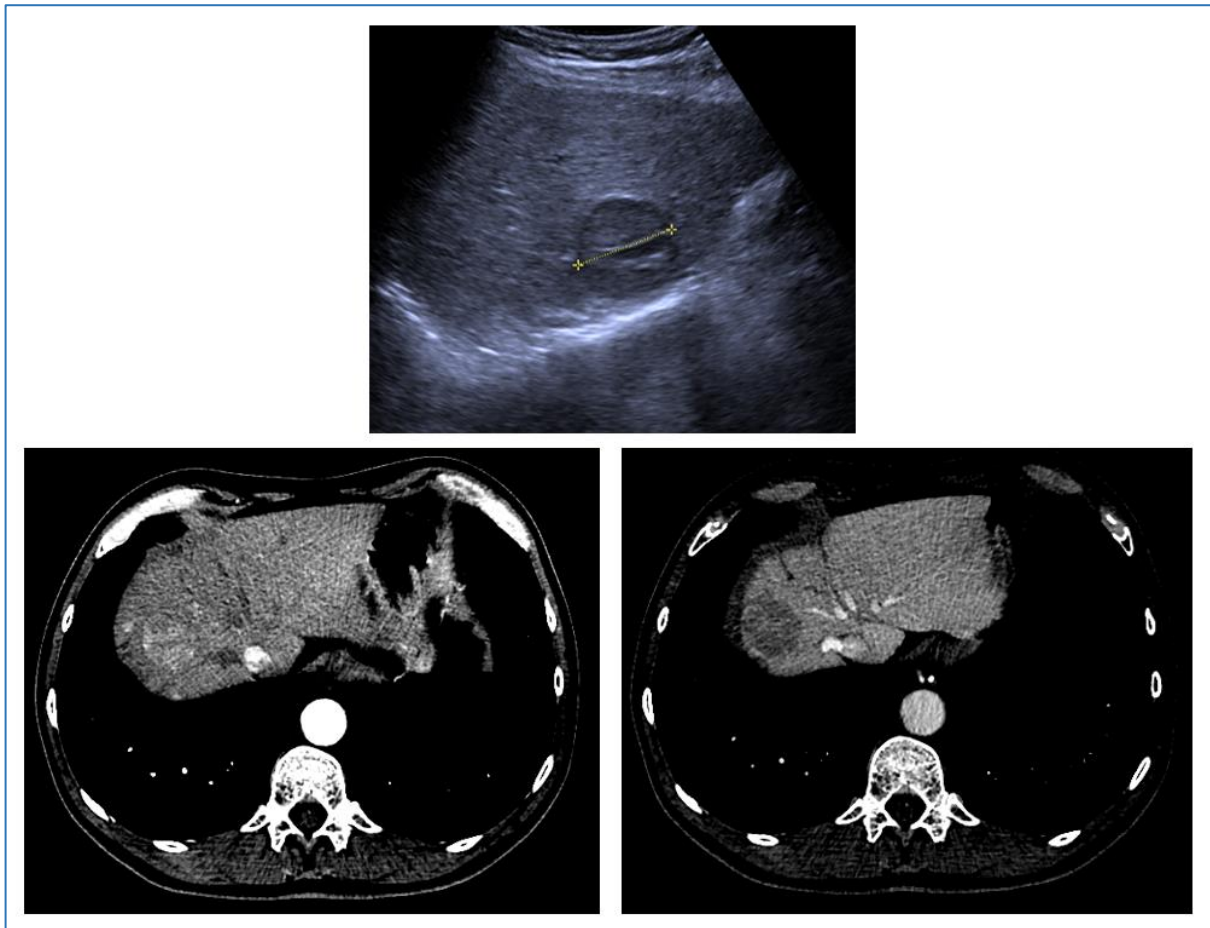

Figure 13 : 66-year-old patient known for alcoholic cirrhosis: Discovery of a hypoechoic nodule >10mm during ultrasound surveillance (top) which justified a multiphase CT scan showing a hypervascular liver nodule in arterial time (bottom left), with a washout in portal time (bottom right) This nodule is highly suspicious of HCC.

Although CT has a natural place in the diagnosis, this is considered even more so for MRI which has a slightly higher sensitivity⁷⁵, while providing additional semiological elements in favour of HCC (T2 hypersignal, Diffusion hypersignal). In addition, MRI allows the use of hepatobiliary contrast products which provide additional diagnostic elements in the hepatobiliary phase where HCC nodules are supposed to appear in hyposignal. Several studies report better sensitivity of the latter compared to conventional contrast agents^{76,77}. Nevertheless, some of these contrast agents appear to be associated with respiratory motion artefacts during the arterial phase resulting in degraded image quality⁷⁸.

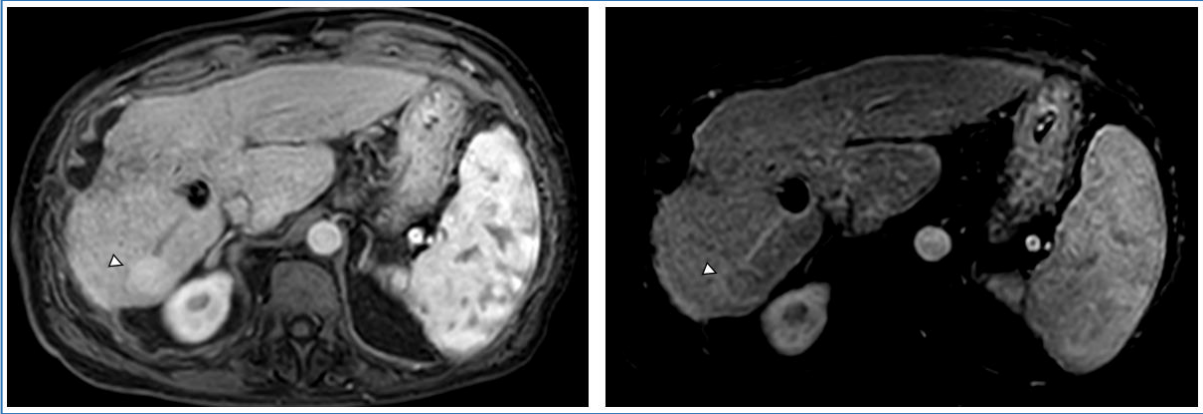

Figure 14 : 68-year-old patient followed for alcoholic and dysmetabolic cirrhosis: MRI discovery of a hypervascular liver nodule (arrowhead) at arterial time (left) with washout at portal time and capsular enhancement (right)

While the place of morphological cross-sectional imaging is well codified, that of contrast sonography is still under debate. Indeed, the EASL has long tempered its use due to increased diagnostic confusion between HCC and cholangiocarcinoma than that with cross-sectional imaging. However, more recent studies have established diagnostic criteria appropriated to the modality, namely a later and more moderate washout in HCC than in cholangiocarcinoma^{79,80}. Thus, while the EASL includes it in its diagnostic algorithm as a second-line modality, several national scientific societies adopt this modality in their algorithms at the same level as cross-sectional imaging (with regard to characterisation and not detection).

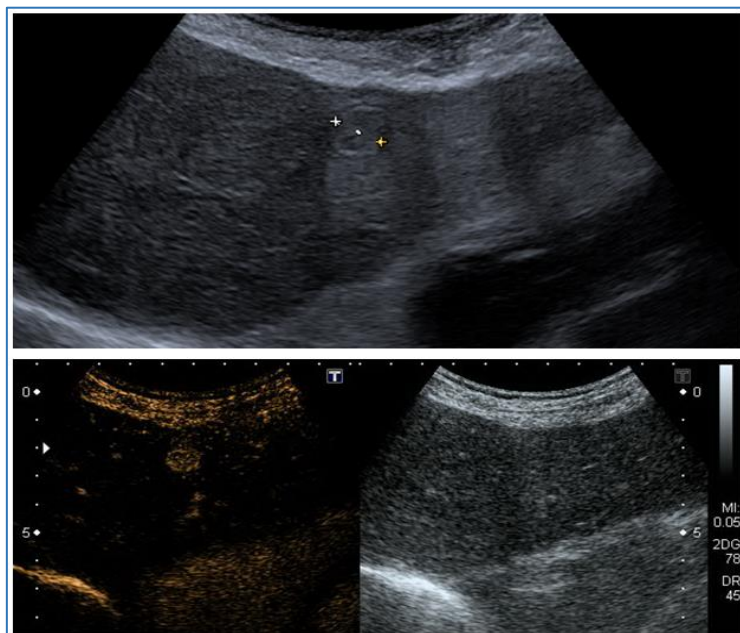

Figure 15 : A 63 year old patient with viral cirrhosis, whose ultrasound revealed a hypoechoic nodule >10mm (top). In the absence of a contributory result on cross-sectional imaging, a contrast ultrasound was performed and found a hypervascular nodule (bottom) without typical washout. Biopsy will provide histological evidence of HCC.

Of course, histopathological diagnosis remains important in the diagnosis of HCC, especially in non-cirrhotic patients but also in cases of non-typical HCC features on imaging⁷⁰.

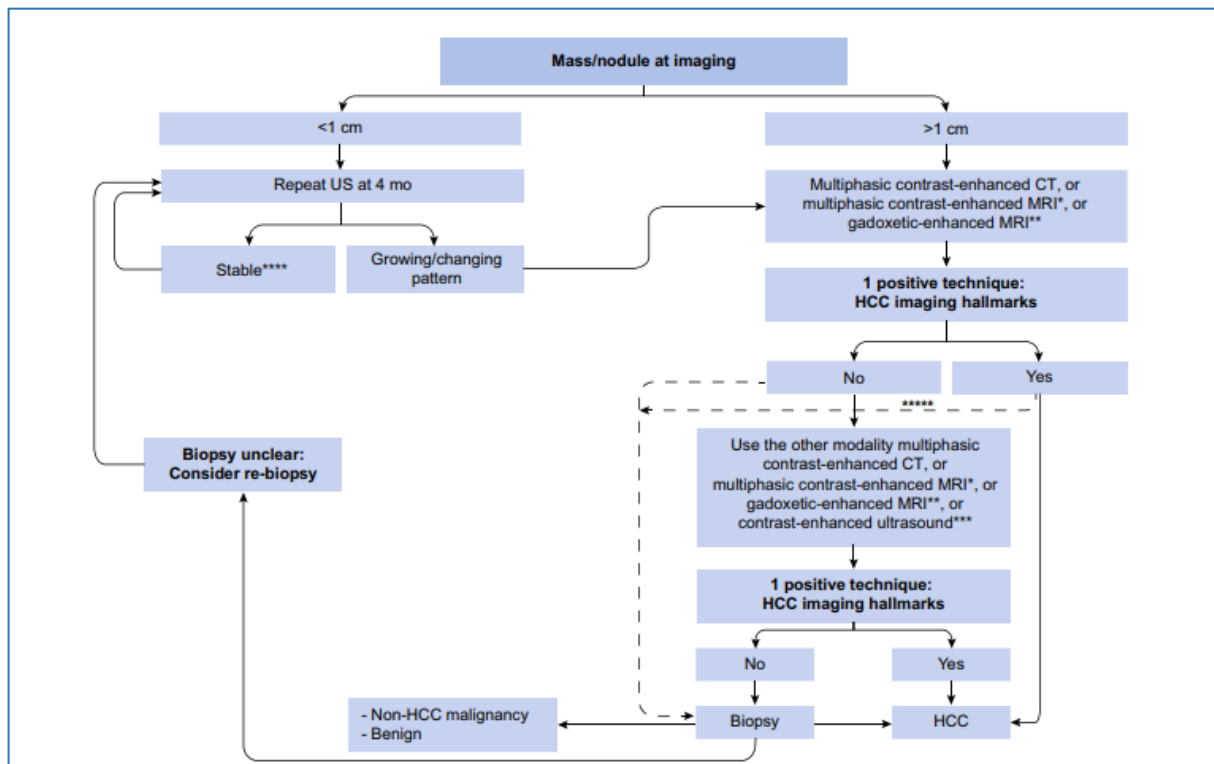

Figure 16 : Diagnostic algorithm for HCC in cirrhotic liver referring to EASL 2018 recommendations, from EASL Clinical Practice Guidelines⁷⁰

This algorithm is based on EASL criteria (wash-int/wash-out), however a different classification, entitled LI-RADS, is increasingly found in current practice. This classification also uses the hypervascularisation criterion and the (non-peripheral) wash-out criterion in addition to three other diagnostic criteria, namely the size of the nodule, the presence of capsular enhancement and growth above a progression threshold. These criteria are not recognised by the EASL, which therefore does not recognise the use of the LI-RADS classification whilst defining recommendations⁸¹. The LI-RADS classification also includes ancillary criteria, some of which are malignant (nodule-in-nodule appearance, mosaic appearance, moderate T2 hypersignal), and others benign (intense T2 hypersignal, stability in size at 2 years); these criteria may weight the classification of a nodule favourably or unfavourably. Thus, we obtain a LI-RADS classification ranging from LR-1 (definite benignity) to LR-5 (definite HCC). In addition to these differences in classification, there are also differences of opinion regarding the need for treatment or monitoring. Thus, according to the EASL only typical HCC nodules are eligible for immediate treatment, otherwise histological evidence is required.

Arterial phase hyperenhancement (APHE)		No APHE		Nonrim APHE		
Observation size (mm)		< 20	≥ 20	< 10	10-19	≥ 20
Count additional major features: • Enhancing "capsule" • Nonperipheral "washout" • Threshold growth	None	LR-3	LR-3	LR-3	LR-3	LR-4
	One	LR-3	LR-4	LR-4	LR-4 LR-5	LR-5
	≥ Two	LR-4	LR-4	LR-4	LR-5	LR-5

LR-4 / **LR-5** Observations in this cell are categorized based on one additional major feature:
 • LR-4 – if enhancing "capsule"
 • LR-5 – if nonperipheral "washout" **OR** threshold growth

Ancillary features favoring malignancy	Ancillary features favoring benignity
<p>Favoring malignancy in general, not HCC in particular</p> <ul style="list-style-type: none"> • US visibility as discrete nodule • Subthreshold growth • Restricted diffusion • Mild-moderate T2 hyperintensity • Corona enhancement • Fat sparing in solid mass • Iron sparing in solid mass • Transitional phase hypointensity • Hepatobiliary phase hypointensity <p>Favoring HCC in particular</p> <ul style="list-style-type: none"> • Nonenhancing "capsule" • Nodule-in-nodule • Mosaic architecture • Blood products in mass • Fat in mass, more than adjacent liver 	<ul style="list-style-type: none"> • Size stability > 2 yrs • Size reduction • Parallels blood pool • Undistorted vessels • Iron in mass, more than liver • Marked T2 hyperintensity • Hepatobiliary phase isointensity

Figure 17 : Li-Rads classification (2018), using major and ancillary criteria to classify nodule from LR-1 to LR-5, from ACR Li-Rads V2018 core.

According to LI-RADS, a multidisciplinary discussion in a treatment perspective is suggested for nodules classified as LI-RADS 5, but also for LR-4 nodules (probable HCC) for which biopsy is optional.

For LR-3 nodules (intermediate probability of malignancy), LI-RADS recommends repeat imaging between 3 and 6 months, whereas for nodules >1cm the EASL considers biopsy.

II – 5. Treatment

The different treatments for HCC depend on a prior staging of the disease, where the extent of the HCC, the liver function and the general condition of the patient all impact on the patient's survival.

Unlike most solid tumours, the TNM classification is not used in current practice, particularly as it is defined by the presence or absence of microvascular invasion, which can only be assessed in the event of surgical resection of the tumour⁷⁰.

From these different criteria derives the BCLC (Barcelona Clinic Liver Cancer) classification⁸², updated in 2022⁸³, which is intended as an aid to therapeutic decision-making. A distinction is therefore made between :

- Very early stage (BCLC 0) : This is a single HCC, 20 mm or less, without macrovascular invasion, without extrahepatic extension, with preserved liver function and PS-0.

These patients are eligible for curative treatment : if the patient is not eligible for liver transplantation, ablation will be offered; if eligible, surgical resection or transplantation will be offered.

- Early stage (BCLC A) : This is a single HCC of any size, or up to 3 HCC nodules with none larger than 3cm, with no macrovascular invasion, no extrahepatic extension, preserved liver function and PS-0.
 - For single nodules : Ablation is an important option for nodules less than or equal to 30 mm, beyond this size, its indications are still under discussion. Transplantation and surgical resection are also major treatments, the presence of clinically detectable portal hypertension is a major decision criterion, its absence is in favour of surgical resection while its presence is in favour of liver transplantation⁸⁴.
 - For multiple nodules (≤ 3 nodules each ≤ 3 cm) : Priority is given to liver transplantation due to a high risk of recurrence after surgical resection or ablation, however the latter two options are considered in case of contraindication to transplantation.

- **Intermediate stage (BCLC B)** : This is multifocal HCC that does not meet the definition of BCLC A, with no macrovascular invasion, no extrahepatic extension, preserved liver function and PS-0.

For patients eligible for liver transplantation, this is the first-line treatment option.

For patients not eligible for liver transplantation :

- In case of well-defined nodules, accessible to selective treatment, with preservation of portal patency, treatment with trans-arterial chemoembolisation (TACE) is preferred.
- In the case of diffuse, infiltrative, extensive HCC, the treatment option is systemic therapies.

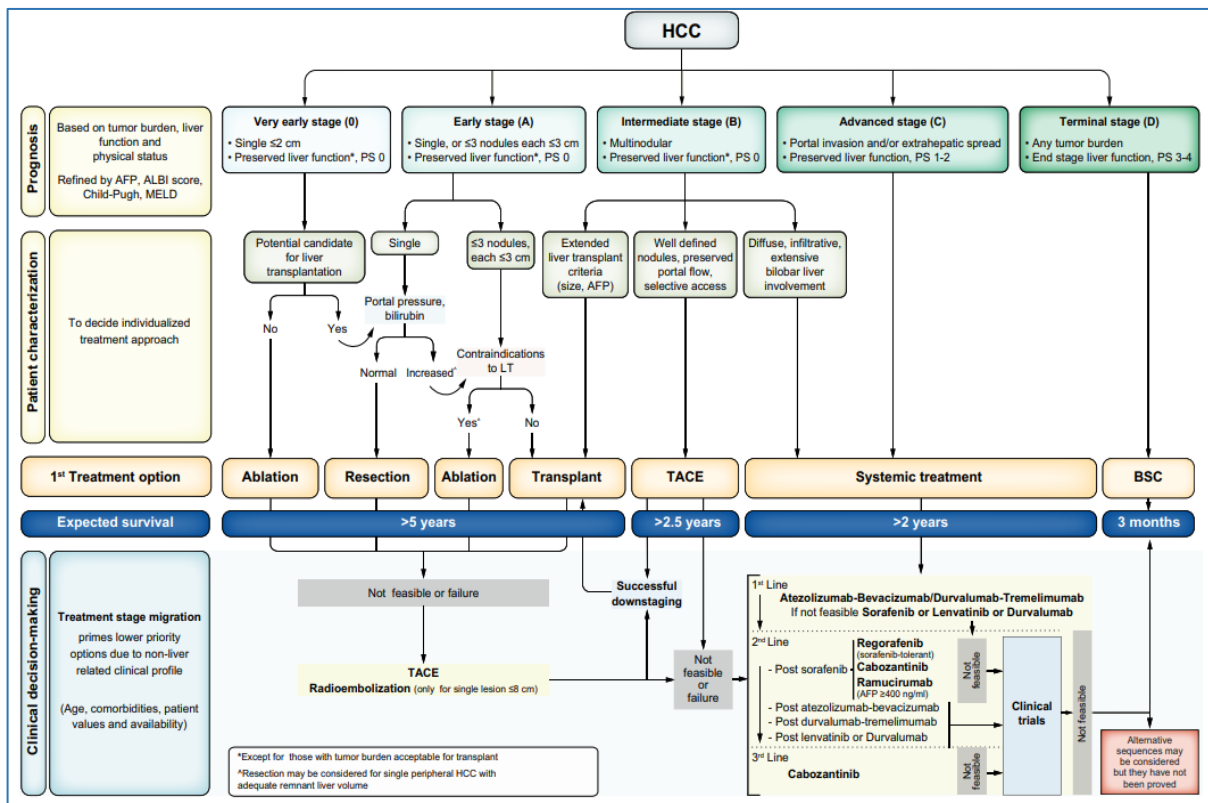

Figure 18 : BCLC staging and treatment strategy in 2022 concerning HCC.

- **Advanced stage (BCLC C)** : These are HCCs with macrovascular progression, often portal or extrahepatic extension, with relatively preserved liver function and a PS≤2.

Treatment is based on systemic therapies : Atezolizumab-Bevacizumab combination is now recommended as first-line due to a survival benefit compared to Sorafenib^{83,85} in eligible patients : preserved liver function and low risk of upper GI bleeding. The combination of Tremelimumab and Durvalumab also shows a survival benefit compared to Sorafenib^{83,86}. These two combinations are now the first line of treatment for BCLC C - HCC. Sorafenib is indicated as a second-line treatment, or as a first-line treatment in cases where the above-mentioned therapeutic combinations are contraindicated.

- End stage (BCLC D) : These are patients with severely impaired liver function and/or a PS>2, not eligible for liver transplantation.

In these patients no treatment has any survival benefit. Only symptomatic treatments are considered within a palliative management.

Certain therapeutic options, such as radioembolization (TARE), stereotactic radiotherapy or irreversible electroporation (IRE), also seem to have a role to play in the management of patients with HCC.

Although the role of radiotherapy has yet to be defined, it is sometimes carried out in cases of BCLC 0 or A HCC that cannot benefit from conventional therapies, although the current scientific data do not allow it to be included in the recommendations^{87,88}.

Concerning Yttrium-90 radioembolization, for now, its indication is recognised in patients who should benefit from TACE but who present a portal thrombosis. In this population survival after TARE is superior to that after TACE⁸⁹. In its latest publication, BCLC also proposes treatment by radioembolization in BCLC 0 and A patients in the context of a single nodule, when patients are unable to benefit from conventional therapies, in the same way as TACE, with the only constraint being a tumour size ≤ 8 cm^{83,90}.

Regarding IRE, this non-thermal ablation technique causes cell apoptosis by perforating the lipid membranes with electrical impulses. Thus, this ablation technique avoids the heat-sink effect and preserves adjacent structures at risk (biliary and vascular structures)^{91,92}. Although the results concerning feasibility and safety are satisfactory, the results concerning effectiveness are still few but encouraging^{93,94}. It is now a therapy that is

attracting the interest of many teams for the treatment of HCCs that are not accessible to a thermal ablation technique, often because of their proximity to large vascular or biliary structures (typically the hepatic hilum) but which remains absent from international recommendations to this day. In addition, several animal studies suggest that IRE induces an anti-tumour adaptive immune response, which, in combination with immunotherapy, increases tumour necrosis and the immune response both within and outside the treated area^{95,96}.

In addition, although transplantation is the theoretical treatment for some patients, the limited availability of transplants leads to significant delays, which encourages patients to be offered alternative treatments in the meantime in order to keep them within the Milan criteria : they are known as bridge-to-transplant treatments.

III – TIPS

III – 1. Background

At the end of the 1960s, the management of symptomatic portal hypertension, in particular its haemorrhagic complications was already a concern. Surgical porto-caval shunts were practised but the morbidity and mortality were significant⁹⁷. Therefore, certain surgical shunt techniques were developed, such as the veno-venous shunt between the umbilical vein and the saphenous vein or the jugular vein^{98,99}.



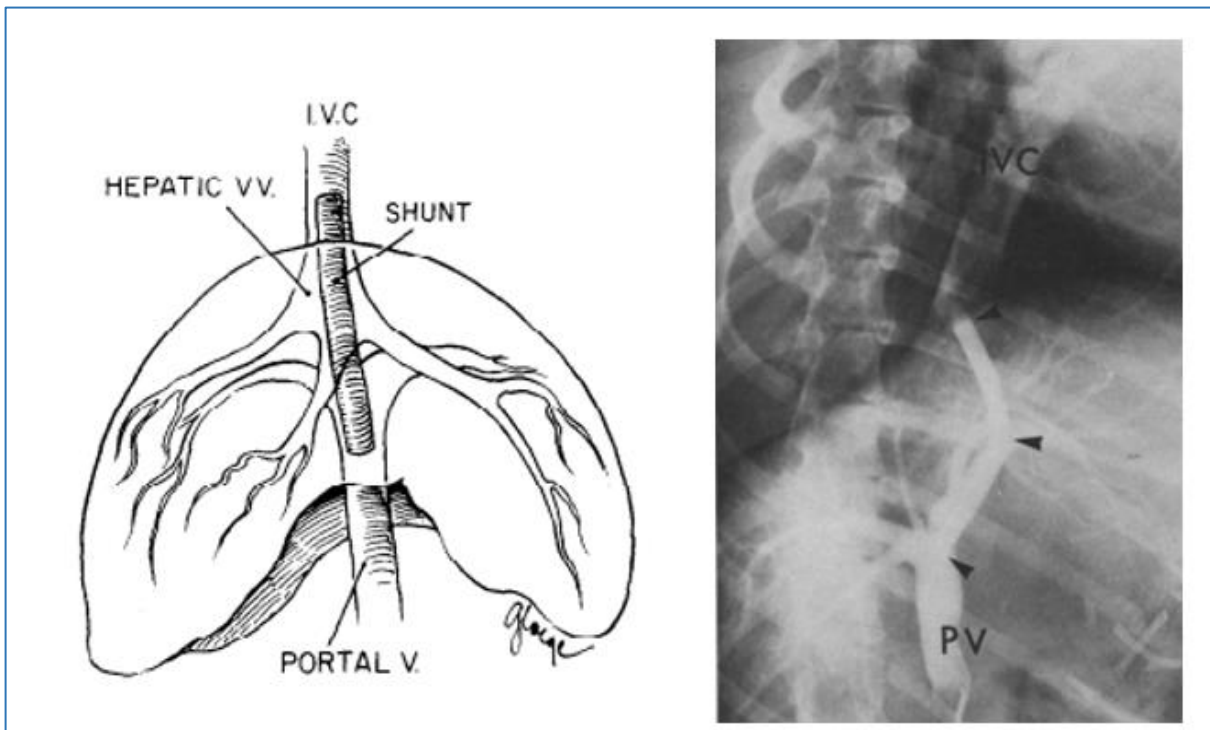

*Figure 19 : TIPS : Diagram of an internal porto-caval shunt in a dog (left) and a portal phlebography after the placement of an internal porto-caval shunt (arrowheads) in a dog (right), from Rösch and al¹⁰⁰
PV : Portal Vein ; IVC : Inferior Vena Cava ;*

In the early 1970s, a new technique was developed by Rosch from an animal model and cadavers. This technique, involved the creation of a porto-caval shunt by an endovascular, transjugular route, between a hepatic vein and a portal branch¹⁰⁰. The first attempts were carried out using a non-expandable prosthesis and were frequently complicated by thrombosis¹⁰¹. The performance of TIPS was subsequently improved by multiple technical revolutions, such as balloon angioplasty during the 1970s¹⁰², which was often iterative, and

then by the arrival of self-expanding metal prostheses in the 1980s, which provided better haemodynamic and therefore clinical characteristics¹⁰³. Finally, in the early 2000s, the material innovations and the development of expanded-polytetrafluoroethylene (e-PTFE) that covered stents further reduced the rate of TIPS dysfunction^{104,105}.



Figure 20 : Evolution of TIPS : Spring coil tubing coated with silicone-based co-polymer used by Rösch in animal experimentation (left) and Gore Viatorr expanded polytetrafluoroethylene covered stent (right), from Rösch and al¹⁰⁰ and Gore Medical internet website.

III – 2. Indications

III – 2.a. Acute bleeding of varicose origin

- Rescue TIPS : While the treatment of upper GI bleeding of varicose origin relies primarily on drug therapy and/or endoscopic treatment, TIPS is indicated for acute variceal bleeding when the above treatments fail¹⁰⁶⁻¹⁰⁸.
- Early-TIPS : The Baveno VII conference and several British scientific societies recommend TIPS within 72 hours of oesophageal or gastric variceal bleeding in patients with CHILD C10 to C13 or Child-Pugh class B >7 with active bleeding at initial endoscopy or HVPg >20 mmHg at the time of haemorrhage¹⁰⁸.

TIPS also has a place in the secondary prevention of variceal bleeding in patients with recurrent bleeding despite treatment with beta-blockers and endoscopic variceal ligation¹⁰⁸.

[III – 2.b. Ascites](#)

The Baveno VII conference has recently expanded the indications for TIPS in patients with refractory ascites and now recommends TIPS in patients with at least 3 large volume paracenteses per year, even if they have no history of varicose veins or bleeding.

[III – 2.c. Bleeding related to portal hypertension gastropathy](#)

There is some low-level evidence to support the use of TIPS in patients with portal hypertension gastropathy, whose bleeding complications require repeated blood transfusions despite beta-blocker and endoscopic therapies¹⁰⁸.

[III – 2.d. Budd-Chiari](#)

In patients with unimproved Budd-Chiari despite anticoagulant therapy and in whom angioplasty, stenting, thrombectomy or thrombolysis are not feasible, TIPS appears to be a legitimate option for operators with some experience of Budd-Chiari^{108,109}.

[III – 2.e. Other indications](#)

Several potential indications are recurrently mentioned in the literature, but the lack of data or contradictory results means that they are still subject to discussion. These include bleeding from ectopic varices¹¹⁰, hepatic hydrothorax¹¹¹, hepatic chylothorax¹¹², chylous ascites¹¹³, hepato-renal syndrome¹¹⁴, hepato-pulmonary syndrome¹¹⁵ and portal occlusion¹¹⁶.

III – 3. Contraindications¹¹⁷

Absolute

- Severe pulmonary arterial hypertension (PAPM >45 mmHg)
- Hepatic encephalopathy grade 2 or higher (West-Haven score), persistent or recurrent despite well conducted medical treatment
- Uncontrolled sepsis
- Untreated biliary obstruction

Relative

- Age >70 years : Strongly increases the risk of death at 90 days after TIPS¹¹⁸
- Sarcopenia : Increases risk of hepatic encephalopathy¹¹⁹
- Pulmonary arterial hypertension (PAPM >35 mmHg)
- Portal thrombosis with portal cavernoma
- Severe hepatic, renal or cardiac failure
- Severe coagulopathy
- Polycystic hepatic disease (technical limitation)
- No vascular access for TIPS placement
- Hepatocarcinoma (technical limitation if central)

The decision to perform TIPS must be taken jointly by a hepatologist and an interventional radiologist, and when possible, in a multidisciplinary meeting. Indeed, its indication is based on a hepatological (liver function, encephalopathy), cardiac (electrocardiogram, echography, or even right catheterisation) and radiological (tumour, permeability and vascular anatomical variations) assessment.

III – 4. Technique and complications

III – 4.a. Technique

TIPS is performed in an angiographic suite under general anaesthesia. Under sterile conditions, the right internal jugular vein is punctured and a large-calibre introducer (usually 10-French) is inserted under ultrasound control. This is followed by catheterisation of a hepatic vein, usually the right hepatic vein, and then the need to cross the liver parenchyma, with a Rösch-Uchida set, in order to puncture a portal structure, usually the right portal branch. While in the early days of TIPS, portal puncture was performed under fluoroscopic guidance, it is now recommended to perform it under imaging control, as many guidance methods have been described. Among these, real-time ultrasound guidance appears to be a technique that is both feasible and safe^{117,120}. Once the liver pathway has been established, it is pre-dilated with a balloon prior to the placement of an 8- or 10-mm poly-fluoro tetra-ethylene (PFTE) covered self-expanding prosthesis which is then post-dilated with a balloon. The result of the procedure is considered satisfactory when the porto-systemic pressure gradient measurement is lowered below 12 mmHg.

This procedure may be combined with embolisation of large varicose veins, particularly gastric or oesophageal, using various embolic agents, such as coils, plugs or a long-lasting synthetic biodegradable cyanoacrylate basis glue (Glubran, GEM, Viareggio, Italy).

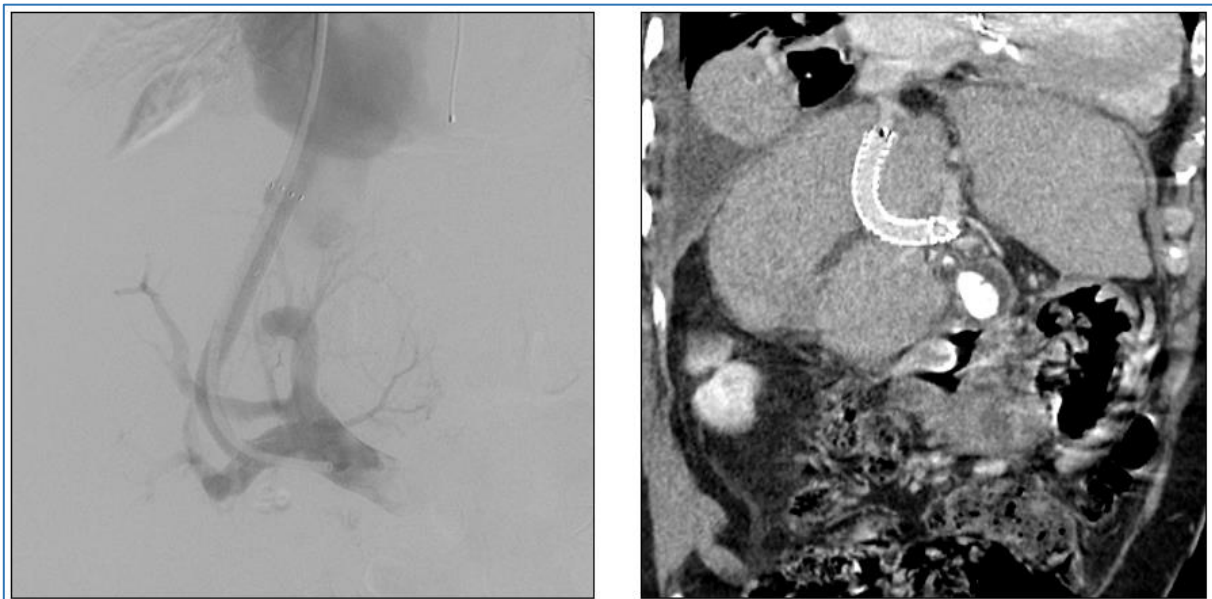

Figure 21 : TIPS: On the left, opacification of the TIPS, the portal network and the right heart cavities by portography. On the right, opacification of the TIPS on a CT scan acquired at portal time.

III – 4.b. Complications

- Per-procedure : These are mainly complications related to the portal puncture where other structures are sometimes punctured (bile ducts, hepatic artery) with a risk of haemobilia, fistula, or subcapsular haematoma. It is also important to puncture an intra-hepatic portal structure to avoid any risk of haemoperitoneum.

These complications are reduced by echo-guided portal puncture, in the same way as accidental carotid puncture. Anecdotally, prosthesis migration and right atrial perforation can also be mentioned.

- Post-procedure : The main complications are TIPS thrombosis, hepatic encephalopathy and liver failure.

III – 5. Physiological changes

The opening of the porto-sus-hepatic shunt via TIPS results in a decrease in pressure and congestion within the porto-mesenteric system. The terminology of shunt also indicates that portal blood is no longer delivered, or in small amounts, to the hepatocytes, and this can be considered as a deportalization of the liver. Several studies have looked at other circulatory changes that occur with the creation of the TIPS. These show a compensatory increase in hepatic arterial flow^{121,122}. It is also noted that deportalization causes the opening of intrahepatic arterioportal shunts¹²³.

This results in an overall increase in extrahepatic haemodynamics, as well as changes in regulation of the renin-angiotensin system and local-regional vasoactive phenomena leading to improved renal function, reduced systemic inflammation and bacterial translocation¹²⁴.

In addition, the placement of a porto-systemic shunt, surgical or TIPS, has raised suspicions since its early days of a role in intrahepatic carcinogenesis. Some authors have demonstrated in animal models an increase in the level of Aflatoxin B1, known for its carcinogenic effects, as well as an increase in dysplastic nodules^{125,126}. Subsequently, some studies have demonstrated an increased risk of HCC development in humans^{127,128}, the mechanisms of which remain unknown, with hypotheses focusing on an increase in hepatic

iron concentration, an increase in growth factors or the impact of vascular changes, either through deoxygenation or compensatory hyperarterialisation. More recent studies contradict these results by not showing an increased risk of HCC in patients with TIPS¹²⁹⁻¹³², however, all the studies available in the literature are retrospective with small numbers and there is a need for large prospective studies to clarify this point.

IV - Percutaneous ablation

IV – 1. Background

The first known use of a thermoablation technique in an oncological situation dates back to 1979, when Hornback et al. attempted to treat several skin and ENT tumours with microwave application¹³³. Percutaneous thermoablation of HCC took off in the 1990s, when surgery became a major part of the treatment of localised HCC, but was only applicable to patients with unilobar involvement, sometimes at the cost of significant morbidity and mortality.

Other alternatives such as chemoembolisation are already in use but pose the problem of treating certain tumour areas that do not bind lipiodol.

Percutaneous ethanol injection therapy (PEIT) under ultrasound guidance has been evaluated, but the heterogeneity of the intra-tumour distribution of ethanol seemed to be an obstacle to this technique.

Several Japanese teams then reported microwave treatment of HCC nodules with good efficacy and fewer complications than surgery, thus opening the discussion of the position of percutaneous ablation in the management of HCC^{134,135}.

Already used for some twenty years in neurosurgery¹³⁶, McGahan et al.¹³⁷ report on their research concerning hepatic radiofrequency in a bovine model, which was shortly afterwards applied by Rossi et al.¹³⁸ for the treatment of human HCC.

IV – 2. Physical principles

Both radiofrequency and microwave ablation involve destroying tumour cells by exposing cancer cells to high temperatures and causing their necrosis. However, the physical principles leading to this temperature rise differ depending on the technique used :

- Radiofrequency requires an electric current produced by a generator and conducted to the ablation probe. The presence of scatter plates on the patient's skin is necessary to close the electrical circuit. The body acts as a resistance within this circuit, allowing

the energy to be dispersed in the form of heat when it encounters the probe (Joule effect). In this way, thermoablation causes cell necrosis by thermocoagulation.

- Microwaves are based on the principle of dielectric heating, which consists of the application of an electromagnetic field produced by a generator and emitted at the end of an ablation probe. This electromagnetic field excites the water molecules, which release some of this energy in the form of heat.

IV – 3. Technique and complications

IV – 3.a. Technique

Percutaneous hepatic thermal ablations are performed in a dedicated room, usually under general anaesthesia.

The first step is to identify the lesion to be treated, either by ultrasound or CT scan. Once the target is defined, one or more needles (depending on the technique used) are positioned within the lesion under the control of imaging. Once the needles are in place, the generator connected to the needles is switched on to initiate heating.

In the case of radiofrequency, according to needle constructors, the heating time can be predefined or can proceed until a significant increase in impedance is achieved, therefore the size of the ablation zone always depends on the needle size in case of monopolar ablation. In the case of microwaves, the heating time is defined beforehand according to the size of the desired ablation zone.

The ablation zone was not only defined to circumscribe the volume of the nodule, but also to include margins of 5-10 mm to match the surgical equivalence of R0 resection. Once the ablation has been carried out, the needle can be withdrawn with a track ablation allowing both the risk of swelling on the puncture path to be limited and the hepatic path to be cauterised to limit the risk of bleeding.

IV – 3.b. Complications

Complications associated with percutaneous hepatic thermoablation procedures are mainly of three types :

- Haemorrhagic : Usually subcapsular haematomas and haemoperitoneum.
- Biliary : The main complication is post-ablation bile duct stenosis. There is also a risk of bilioma or even bilioperitoneum formation.
- Infectious : Usually infection of the necrosis of the ablation area or of a bilioma, equivalent to a liver abscess.

With less frequency, portal thrombosis or complications on neighbouring organs (gallbladder, digestive tract) are observed.



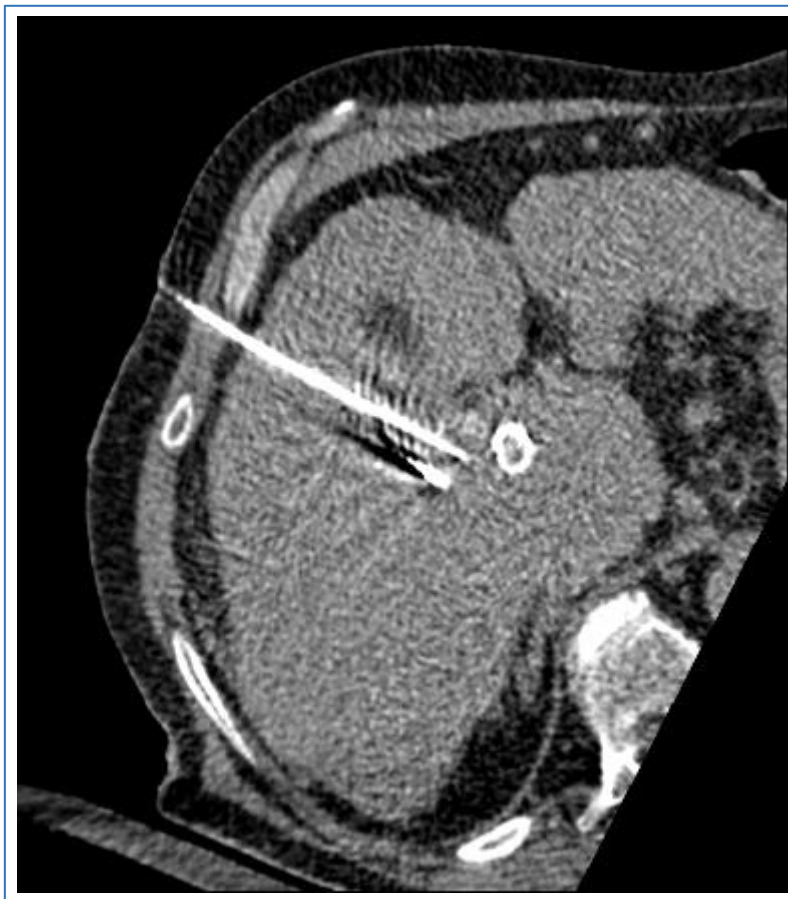

Figure 22 : Radiofrequency thermoablation procedure using two straight needles. The needles are positioned within the nodule to be treated; in this case the nodule is positioned near a TIPS.

IV – 4. Radiofrequency vs Microwaves

IV – 4.a. Radiofrequency

The heating zone produced by this technique is relatively limited to a few millimetres around the electrode, the heating of the more distant zones is more uncertain as it depends on the physical properties of the tissue and in particular its thermal conductivity. It is therefore considered that the heating within the radiofrequency thermoablation zone may be more heterogeneous for larger volumes^{139,140}.

Indeed, one of the main factors influencing thermal conductivity is tissue perfusion. In fact, at the end of the 1980s, several studies showed that the large vessels were responsible for perivascular tissue cooling during thermal ablation treatments¹⁴¹⁻¹⁴⁴. Subsequent work has shown that the overall perfusion of an organ interferes with thermal conductivity and that the greater the perfusion, the smaller the ablation area¹⁴⁵⁻¹⁴⁸. It is now accepted that this effect appears significant around vessels whose diameter exceeds 3 mm : this is the heat-sink effect^{143,149}, potential vector of treatment insufficiency.

Thermal conductivity can also be a problem if it is too high, causing tissue to char too quickly, not allowing sufficient thermal conductivity to the periphery.

Figure 23 : Radiofrequency ablation needles : Leveen umbrella-shaped (up) and Cool-tip straight (down), from Chen and al¹⁵¹

Nevertheless, radiofrequency has the advantage of being used via two types of needles, umbrella-shaped and straight, with the diameter of the ablation zone perpendicular or parallel to the needle axis respectively. In addition, multipolar radiofrequency ablation techniques (several needles) are being investigated in order to overcome some of the shortcomings of the monopolar technique (larger ablation area, less sensitivity to the heat-sink effect)¹⁵⁰.

IV – 4.b. Microwaves

The physical principle of heat emission through microwaves allows the creation of a potentially larger and more uniform heating volume than radiofrequency. Similarly, the ablation zone appears to be less affected by the heat-sink effect and the rate and maximum temperature of heating is superior to radiofrequency¹⁵².

Multiple studies and meta-analyses have investigated the performance of the two techniques mentioned. While the above evidence suggests a superiority of microwave ablation over radiofrequency ablation, corroborated by some authors¹⁵³, many teams fail to demonstrate a significant difference in survival or recurrence^{139,154,155}. There is some evidence to suggest a lower local recurrence rate with microwave treatment for HCC ≥ 3 cm, but scientific evidence on this is variable¹⁵⁶⁻¹⁵⁸.

The prioritisation of one technology over another is still open, and must be adapted to each situation (vascular or biliary proximity, number of lesions to be treated). In the absence of solid scientific evidence, it may also be based on medico-economic arguments which are now rebalancing the debate¹⁵⁹.

IV – 5. Thermoablation vs Surgery

Several studies have looked at the comparison between the management of HCC, through surgical resection and by percutaneous ablation.

While the data argue in favour of the surgical option for single HCC ≥ 3 cm^{160,161}, it is more difficult to conclude for smaller HCC. Some authors report better overall survival and recurrence-free survival in patients treated with surgical resection with HCC meeting the Milan criteria^{162,163}, including patients aged over 70 years¹⁶². Nevertheless, these studies

consider nodules up to 5 cm with proportions of nodules ≥ 3 cm close to 50%. One of the strongest meta-analyses shows equivalent overall survival at 1 and 3 years but less at 5 years in patients treated with radiofrequency¹⁶³. Thus, other authors report similar survival and recurrence-free survival between patients treated with radiofrequency and surgical resection concerning nodules ≤ 3 cm¹⁶⁴, and even higher considering radiofrequency for nodules ≤ 2 cm¹⁶⁵.

However, all these results must be put into perspective because of the often-limited comparability. Patients treated by surgery are often more selected, with preserved liver function and nodules of favourable topography. Whereas patients treated by thermoablation are often patients for whom the surgical option is not retained because of the severity of their liver disease or an unfavourable nodular topography and in which thermoablation is finally the best therapy to be offered.

Therefore, percutaneous thermoablation treatment is particularly valuable when surgical resection is not possible in cases of marked portal hypertension or multiple nodules (BCLC A) with the aim of parenchymal sparing.

The different studies agree on a lower complication rate and length of hospitalisation for percutaneous thermoablation treatments¹⁶⁰⁻¹⁶⁵.

IV – 6. Combined therapy : TACE and thermoablation

The idea of therapies combining thermoablation and TACE came first of all from the unsatisfactory results of thermoablation alone for HCC larger than 3 cm. Complete necrosis is obtained in only 50 to 70% of nodules between 3 and 5 cm and even less than 30% for nodules larger than 5 cm¹⁶⁶.

In addition, several physiopathological hypotheses reinforce the interest in this combined therapy : firstly, the ischaemia induced by TACE would make the tumour cells more sensitive to thermal damage, thus allowing a synergy between the techniques; moreover, the vascular occlusion induced by TACE would allow a reduction in the heat-sink effect and thus a reduction in thermal dispersion, which means an increased thermal ablation surface¹⁶⁷.

Some authors have studied on its interest for nodules smaller than 3 cm, for which no

benefit on survival or recurrence-free survival has been demonstrated in comparison with thermoablation alone, but an increase in minor complications¹⁶⁸.

Most authors have worked on the benefit of the technique for nodules of 3 to 5 cm for which the results appear favourable, with a significant improvement in survival, recurrence-free survival and local control, both in comparison with thermoablation alone and TACE alone^{167,169-171}.

Results for nodules larger than 5 cm with this combined technique are still few^{172,173} but seem to be limited by the ablation zones allowed by the needles used in monopolar ablation. To our knowledge, the combination of TACE and multipolar ablation has not yet been evaluated but could potentially address some of the constraints observed for the combined treatment of HCC over 5 cm.

EFFICACY AND SAFETY OF
PERCUTANEOUS THERMOABLATION OF
HEPATOCELLULAR CARCINOMA IN
PATIENTS WITH TIPS : A SINGLE-CENTRE
RETROSPECTIVE CONTROLLED STUDY

I - Introduction

Cirrhosis is a disease whose prevalence is constantly increasing, in particular due to the rise of NAFLD and NASH in Western populations^{1,174}, because of better detection, but also thanks to a better management of cirrhotic patients which increases their survival.

This pathology is a breeding ground for hepatocellular carcinoma, which is also on the rise according to the latest epidemiological reports^{47,175}. In addition to the neoplastic complication, cirrhosis is an important morbidity and mortality factor because of the symptoms it causes, whether on the side of liver failure or portal hypertension.

In patients with HCC classified as BCLC 0 or A, thermoablation appears to be a treatment of choice, alongside surgical resection and transplantation, particularly when the latter is not an option. Thermoablation can also be considered as a bridge-to-transplant treatment or as a treatment for viable tumour residues after TACE.

In patients in whom portal hypertension becomes symptomatic, and for which medical and/or endoscopic treatments are no longer sufficient to control bleeding or ascites, the implementation of a porto-systemic shunt appears to date as the best therapeutic alternative, which in almost all cases involves the installation of an intra-hepatic prosthesis via a trans-jugular route, putting a portal branch and a hepatic vein in communication : the TIPS.

The use of TIPS is increasing year by year, participating in the better management of cirrhotic patients and this trend should continue due to an extension of its indications recommended by the Baveno VII conference¹⁰⁸.

All these factors suggest that the management of HCC in patients carrying TIPS, especially by thermoablation, is likely to become increasingly common.

Nevertheless, there are still many grey areas in this management, particularly in the relationship between TIPS and HCC, where although the excess risk of de novo HCC appears to be questionable in these patients^{127,131}, the excess risk of recurrence remains to be determined in the absence of study on the subject.

There are also questions about the detection of HCC in livers that have been deportalized by portal thrombosis or TIPS. Indeed, although studies differ on this point, some authors report a change in the radiological characteristics of HCC, potentially associated with less detection by imaging¹⁷⁶⁻¹⁷⁹ and a possible impact on the initial staging of the disease but

also on the capacity for early detection of recurrence, which, in both cases may have a negative impact on survival.

Local treatment of HCC in patients with TIPS is not recent, but is still relevant from the point of view of efficacy and safety in patients whose liver function is more often precarious with a definite impact on their survival.

Due to limited data on thermoablation, the most discussed topic in the literature is the treatment of these patients with TACE, where the questioning concerned particularly the incidence of complications on a deportalized liver, potentially at greater risk of ischaemia. Although often performed selectively, several studies give very different figures on the safety of TACE, sometimes with significantly greater complications, particularly biliary complications¹⁸⁰⁻¹⁸⁶.

It also seems essential to put forward certain questions more specific to thermoablation, as the potential increase of the haemorrhagic risk because of hepatic puncture on a hyperarterialised liver, which is based on a physiopathological reflection but has not been explored in the literature to our knowledge; on the heat-sink effect, a potential vector of treatment insufficiency on nodules located near the TIPS; and on the risk of TIPS thrombosis, although the current data, which are few in number, are reassuring on this last point. The latter elements are indeed sufficiently important concerns to motivate some teams to consider ablative treatments by non-thermal methods such as IRE¹⁸⁷ or thermal treatments under cover of transient occlusion of the TIPS¹⁸⁸.

Finally, the key issue is the efficacy of thermoablation treatment on nodules near and far from the TIPS. However, this parameter seems to be more accepted than proven since it is based on a small number of non-controlled studies, with small number of patients^{179,186,189}.

Thus, to the best of our knowledge, this is the first comparative study of focal HCC treatment by thermoablation in the TIPS patient.

Our aim was to evaluate the efficacy and the safety of thermoablation in patients with HCC and history of TIPS intervention compared to a similar treatment in TIPS-naive patients by analysing survival and complication rates.

II - Methods

- Study and population

This is a single-centre retrospective longitudinal study carried out at the Nantes University Hospital, after a favourable opinion from the Nantes Council of Ethics in the Health Sector.

We screened all patients who were treated by hepatic thermoablation at the Nantes University Hospital between December 2008 and September 2020.

Inclusion criteria were treatment of a lesion suspected of being HCC on imaging criteria or with a histologically proven diagnosis in an adult patient. Exclusion criteria were non cirrhotic patients, clinical or imagery suspicion of another histology than HCC, histological evidence that the treated lesion was neoplastic with a histology other than HCC.

HCC were suspected according to the LI-RADS imaging criteria evaluated on cross-sectional imaging, CT or MRI, with injection of contrast agent and multiphase acquisition. Decision of treatment remained to multidisciplinary discussion.

All patients who met the above criteria and had a TIPS implanted before thermoablation were included in a group called TIPS. We chose to create a control group equal to the TIPS group in number of patients. We included each treated patient consecutively to the patients of the TIPS group meeting same previous criteria and not carrying TIPS in a group called n-TIPS.

- TIPS

All the patients followed up underwent TIPS at the University Hospital of Nantes, in an angiography room with a plane sensor (Innova 4100, General Electric Medical System, Waukesha, Wisconsin, USA), by five interventional radiologists with at least two years of experience in TIPS. The procedures were performed under general anaesthesia using the Rösch-Uchida set (Cook, Bloomington, IN, USA) after puncture of the right internal jugular vein. The portal puncture was performed under ultrasound control in almost all cases. This

procedure allowed for the placement of an 8- or 10-mm self-expanding prosthesis Viatorr covered with PTFE (Gore, Flagstaff, Arizona, USA).

- Thermoablation

Patients underwent thermoablation at the Nantes University Hospital, under general anaesthesia. The guidance could be ultrasound using a 5 MHz convex probe of a GE LOGIC E9 device (GE Healthcare, Hatfield, UK) and/or CT using a SIEMENS SOMATON scanner (Siemens Healthcare SA, Zurich, Swiss) and was performed either by radiofrequency, using Cooltip needles (Medtronic, Brampton, Ontario, Canada) or Leveen needles (Boston Scientific, Marlborough, MA, USA); or by microwave using Amica needles (Mermaid Medical HQ, Stenløse, Denmark).

The operators belonged to an interventional radiology team consisting of six interventional radiologists with at least two years of experience in hepatic thermoablation.

- Follow-up

Part of the follow-up of the patients was radiological with an imaging at 1 month, 3 months, 6 months and 1 year after the intervention, by cross-sectional imaging (MRI or CT) with injection of contrast agent and multiphase acquisition. These examinations were interpreted by radiologists with 1 to 20 years' experience in digestive and/or interventional imaging.

The other part of the follow-up was clinical through a consultation with a hepatogastroenterologist of the Nantes University Hospital department in the majority of cases.

- Data collected

All data were collected retrospectively using Powerchart Millennium (Oracle Cerner, Austin, Texas, USA), Clinicom and Carestream PACS (Carestream Health, Rochester, New York, USA) software.

Firstly, the age and sex of the patients; the etiology(ies) of their liver disease; their diabetes status; clinical data (jaundice, encephalopathy) and biological data from a blood sample taken the day before the intervention (bilirubinemia, albuminemia, creatinemia, PT, INR, ASAT, ALAT, GGT, ALP and AFP);

Others through the last abdomino-pelvic cross-sectional imaging before the operation available on the PACS : splenomegaly, ascites, dilatation of the bile ducts, diameter of the portal trunk and the hepatic artery.

CHILD-PUGH and MELD scores were calculated using Microsoft Excel (Redmond, Washington, USA).

The characteristics specific to the TIPS and its placement were also collected : the degree of urgency at the time of placement, the indication, the portal branch and the hepatic vein put in communication, the pre-TIPS and post-TIPS gradient as well as the diameter of the prosthesis.

Via the same software, characteristics specific to the nodules were collected : size; LI-RADS (classification carried out by a senior radiologist with particular expertise in digestive and/or interventional imaging); its location according to Couinaud's segmentation; whether a prior biopsy had been performed, and, if so, whether histological evidence of HCC was present; the distance between the nodule and the wall of the TIPS; possible vascular and/or biliary proximity of the nodule (less than or equal to 5 mm for a structure of 3 mm or more); prior therapeutic management of HCC (surgery, thermoablation, chemoembolization, radioembolization, external radiotherapy).

In the same way, several data were extracted concerning the procedure performed : the type of thermoablation (radiofrequency or microwaves); the surface area treated, measured on the immediate post-procedure images or the first imaging control if the previous option was not feasible (measurement performed by the surface area measurement tools integrated in the Carestream PACS); the type of needle used; the need for dissection whether hydric or gaseous; the need for a pleural pathway; the type of guidance (ultrasound and/or CT), the use of jet ventilation; the duration of the procedure and the duration of the general anaesthesia.

The occurrence of intra-procedural and immediate complications was recorded, as well as their type : TIPS complication, vascular thrombotic or haemorrhagic complication, biliary complication, and their severity was assessed according to the SIR score.

Clinical and biological follow-up were performed at 1, 3, 6 and 12 months. Jaundice, ascites and encephalopathy were investigated in consultation with the hepatogastroenterologist.

On imaging, the permeability of the TIPS was sought, as well as possible complications (thrombotic, haemorrhagic, biliary, other), always classified according to the SIR score; signs of recurrence were reported by distinguishing between local recurrence (thermoablation edges), hepatic recurrence (non-local) and distant recurrence (metastatic).

Thus, survival and recurrence-free survival were determined at each stage of follow-up. Cause of death was also sought where appropriate.

All data were collected in Microsoft Excel, and the collection was completed in April 2022.

- Statistical methodology

The characteristics of the populations were described using means and standard deviations for quantitative variables; the statistical test used was the Student's t test with calculation of the 95% confidence interval where appropriate. For qualitative variables, proportions were used; the statistical tests used were the Fisher and Chi-square tests with expression of the Odds ratio and the 95% confidence interval where appropriate.

Overall and disease-free survival analyses were performed using Kaplan-Meier curves and a log-rank test.

Overall survival, recurrence-free survival and complication statistical analyses were performed per-nodules. Treatment of lost to follow-up was done per-protocol. Survival and complication per-patient were treated only in a descriptive way.

The various statistical tests were carried out with the help of the BiostaTGV interface using the R software. Statistical significance was set a $p < 0.05$.

III - Results

- Flow chart

The Nantes University Hospital database contained 617 patients who underwent hepatic thermoablation between December 2008 and September 2020. Within this population 371 thermoablations were performed for histologically proven or suspected HCC on imaging criteria. Of these patients, 36 had TIPS and 335 did not.

Two of the 36 patients with TIPS had exclusion criteria related to a histological finding of an etiology other than HCC demonstrated after thermoablation.

The 34 patients meeting the criteria formed the TIPS group, in which there were 66 nodules treated in 51 procedures.

We selected the 34 patients treated consecutively to the TIPS group and meeting the criteria from the 335 patients mentioned above to form the n-TIPS group in which there were 84 nodules treated in 67 procedures.

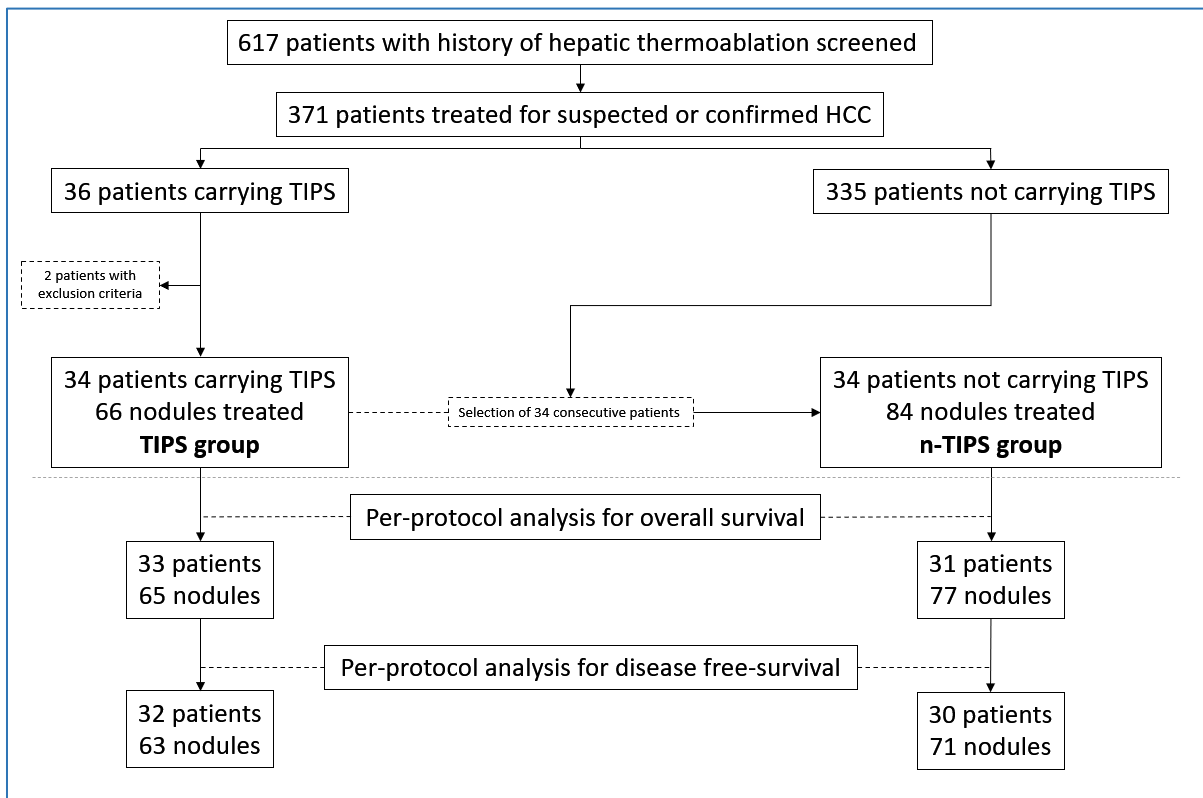

Figure 24 : Flow chart
TIPS : Transjugular intrahepatic porto-systemic shunt; HCC : Hepatocellular Carcinoma

The data set was processed to establish statistics on patient characteristics, nodules, thermoablation procedures, TIPS and complications.

In accordance with per-protocol analysis and management of missing data, the overall survival analysis was based on data from 33 patients and 65 nodules in the TIPS group and 31 patients and 77 nodules in the n-TIPS group. Following the same requirements, the analysis of recurrence-free survival is based on data from 32 patients and 63 nodules in the TIPS group and 30 patients and 71 nodules in the n-TIPS group.

- Population characteristics

Both populations showed a clear male predominance estimated at 95% in the TIPS group and 99% in the n-TIPS group ($p : 0.32$; OR : 0.25; 95% confidence interval (CI 95) [0.004; 3.26]). Regarding the etiology of cirrhosis, HBV and HCV infections were observed, with a prevalence of 4% and 8% respectively in the TIPS group and 4% and 10% in the n-TIPS group ($p : 0.51$ and 0.35 respectively). The n-TIPS group contained one patient with cirrhosis related to haemochromatosis, for whom 4 nodules were treated.

Concerning the biological data, AFP levels averaged 104 ng/mL in the TIPS group and 35 ng/mL in the n-TIPS group.

Regarding clinical data, for jaundice and hepatic encephalopathy, there were 1 and 3 cases respectively in the TIPS group versus none in the n-TIPS group (Jaundice : $p : 0.44$; Encephalopathy : $p : 0.08$).

Concerning radiological data, 1 patient in the TIPS group treated for 2 nodules had dilated intrahepatic bile ducts, compared to none in the n-TIPS group.

The mean age was 65 years in the TIPS group and 69 years in the n-TIPS group ($p < 0.05$; 95% confidence interval [-6.11; -1.80]). There was a higher proportion of alcoholic cirrhosis in the TIPS group estimated at 95% ($p < 0.05$), while there was a higher proportion of patients with NASH (39%) in the n-TIPS group ($p < 0.05$). There was also a higher proportion of diabetic patients in the n-TIPS group : 56% versus 30% in the TIPS group ($p < 0.05$).

Clinically, there were more patients with ascites and splenomegaly in the TIPS group, respectively 23% and 82% compared to 10% and 40% ($p < 0.05$ for these two factors).

Criteria		TIPS	n-TIPS	p-value	Odds-Ratio	CI 95
Population						
Age	n	65.03	68.98	0.0004*		[-6.11 ; -1.80]
Sex (M)	%	95	99	0.32	0.25	[0.004 ; 3.26]
Diabetes	%	30	56	0.002*		
Cirrhosis						
OH	%	95	73	0.0002*		
HBV	%	4	8	0.51	0.53	[0.08 ; 2.42]
HCV	%	4	10	0.35	0.45	[0.07 ; 1.99]
NASH	%	27	39	0.03*		
CHILD						
CHILD	Score	6.75	5.63	1.18 ⁻⁶ *		[0.69 ; 1.55]
CHILD A	%	67	89			
CHILD B	%	29	10			
CHILD C	%	4	1			
MELD	Score	11.32	9.40	0.0001*		[0.93 ; 2.91]
AFP	ng/mL	103.69	35.05			
Biological						
Total bilirubin	µmol/L	27,33	16,62			
ALAT	UI/L	33,83	57,18			
ASAT	UI/L	61,03	66,90			
GGT	UI/L	110,68	285,85			
APL	UI/L	130,48	106,12			
Clinical and Radiological						
Jaundice	%	1	0	0.44		[0.03 ; INF]
Encephalopathy	%	4	0	0.08		[0.56 ; INF]
Ascites	%	23	10	0.02*		
Splenomegaly	%	82	40	3.32 ⁻⁷ *		
Portal trunk diameter	mm	18.21	14.71	1.62 ⁻¹³ *		[2.69 ; 4.30]
Hepatic artery diameter	mm	7.22	5.33	3.92 ⁻¹⁵ *		[1.48 ; 2.31]

Figure 25 : Clinical, biological and radiological characteristics of patients in the TIPS and n-TIPS groups

This difference is also visible in the Child-Pugh and MELD scores, Child score being estimated at 6.75 in the TIPS group versus 5.63 in the n-TIPS group ($p < 0.05$; CI 95 [0.69; 1.55]), while the latter is estimated at 11.32 in the TIPS group versus 9.40 in the n-TIPS group ($p < 0.05$; CI 95 [0.93; 2.91]).

From a radiological point of view, the diameter of the portal trunk and the hepatic artery were more pronounced in the TIPS group, respectively 18.21 and 7.22 mm versus 14.71 and 5.33 mm ($p < 0.05$; Portal trunk : CI 95 [2.69; 4.30]; Hepatic artery : CI 95 [1.48; 2.31]).

- TIPS data

TIPS was performed as an emergency procedure in 9 of 34 patients. In 15 patients the indication was related to a bleeding complication of portal hypertension, while in the other 19 patients TIPS was performed because of ascites refractory to medical treatment. Only one patient had a portal thrombosis prior to TIPS placement.

The prosthesis connected the right portal branch with the right hepatic vein in 28 cases, the right portal branch with the middle hepatic vein in 5 cases and the left portal branch with the middle hepatic vein in 1 case.

The average pre-TIPS gradient was 17 mmHg and 6 mmHg for the post-TIPS gradient. In 7 cases the prosthesis used was an 8-mm Viatorr and in 27 cases a 10-mm Viatorr prosthesis.

TIPS		
Emergency procedure	n (%)	9(26%)
Scheduled procedure	n (%)	25(74%)
Indication		
Bleeding	n (%)	15(44%)
Ascites	n (%)	19(56%)
Path		
Right portal branch - Right hepatic vein	n (%)	28(82%)
Right portal branch - Middle hepatic vein	n (%)	5(15%)
Left portal branch - Middle hepatic vein	n (%)	1(3%)
Mean gradient		
Pre-TIPS	mmHg	17
Post-TIPS	mmHg	6
Prosthesis diameter		
8-mm	n (%)	7(20%)
10-mm	n (%)	27(80%)

Figure 26 : TIPS characteristics in TIPS group

- Data on treated nodules

The diagnosis of HCC occurred on average 34 months after TIPS procedure.

The largest diameter of the nodules was on average 18.75 mm in the TIPS group versus 17.29 mm in the n-TIPS group (p : 0.21; CI 95% [-0.82; 3.76]); concerning the proximity of nodules to biliary structures, there were 4 nodules at risk in the TIPS group compared with none in the n-TIPS group (p : 0.08). In terms of Li-Rads classification, the mean in the TIPS group was 4.45 versus 4.57 in the control group (p : 0.26), with 57% and 64% LR-5 nodules respectively. Histological evidence of HCC was obtained in 10 cases in the TIPS group versus 13 cases in the n-TIPS group (p : 0.96).

Concerning the proximity of nodules to vascular structures, it was 30% in the TIPS group and 15% in the n-TIPS group ($p < 0.05$).

There was a higher proportion of prior therapy in non-TIPS patients (67% vs. 19% in the TIPS group : $p < 0.05$). We considered as previously treated all nodules treated in a non-naive patient, even if the previous treatment did not target the nodule included in our study: the latter could correspond to a local recurrence but also to a de novo HCC at a distance from the former. Thus, 38 nodules in the n-TIPS group were treated in patients with a history of prior thermoablation compared with 7 in the TIPS group (45% vs. 11% : $p < 0.05$), 31 nodules in the n-TIPS group were treated in patients with a history of prior chemoembolisation versus 4 in the TIPS group (37% versus 6% : $p < 0.05$), similarly, 14 nodules in the control group were treated in patients with a history of surgical resection versus 2 in TIPS carriers (17% versus 3% : $p < 0.05$). Furthermore, in the n-TIPS group, 1 patient treated for a nodule had a history of previous treatment with radioembolisation, the same is true for previous treatment with stereotactic radiotherapy; no patient in the TIPS group had been previously treated with such techniques.

Nodule		TIPS	n-TIPS	p-value	CI 95
Mean size	mm	18.75	17.29	0.21	[-0.82 ; 3.76]
Nodule >3cm	%	1.5	1		
Li-Rads	Score	4.45	4.57	0.26	[-0.35 ; 0.09]
LR-5 nodule	%	57	64	0.34	
Vascular proximity	%	30	15	0.03*	
Biliary proximity	%	5	0	0.08	[0.53 ; INF]
Histological evidence	%	15	16	0.96	
Prior therapy	%	19	67	3.20 ⁻⁹ *	
Thermoablation	%	11	45	4.33 ⁻⁶ *	
Chemoembolisation	%	6	37	9.27 ⁻⁶	
Surgery	%	3	17	0.007*	

Figure 27 : Nodules characteristics in TIPS and n-TIPS groups

- Data on thermoablation procedures

Nodules were mainly treated by radiofrequency, used in 75% of cases for the TIPS group and 74% of cases in the n-TIPS group (p : 0.78). The ablation area was 895 mm² in the n-TIPS group versus 825 mm² in TIPS group (p : 0.30).

Ablation required the use of hydrodissection in 12% of cases in the TIPS group and 7% of cases in the n-TIPS group (p : 0.31) and carbodissection in 4% of cases in the former group and 2 cases (2%) in the control group (p : 0.65). A trans-pleural passage was necessary for the treatment of 5 nodules in the TIPS group (7%) and 9 nodules in the n-TIPS group (11%) (p : 0.51).

Ablation was mainly CT-guided, used in 75% of cases in the TIPS group and 73% of cases in the n-TIPS group (p : 0.66), while US-guidance was used in 35% of cases in each group (p : 0.97).

Thermoablation		TIPS	n-TIPS	p-value	CI 95
RF	%	75	74	0.78	
MWA	%	25	26		
Ablation area	mm ²	825	895	0.30	[-203,95 ; 63.05]
CT-guidance	%	75	73	0.66	
US-guidance	%	35	35	0.97	
Multiple nodule procedure	%	27	23	0.52	
Hydrodissection	%	12	7	0.31	
Carbodissection	%	4	2	0.65	[0.21 ; 23.63]
Trans-pleural passage	%	7	11	0.51	
Jet-Ventilation	%	59	70	0.15	
Average procedure time	mn	68	57	0.06	[-0.26 ; 21.52]
Average anaesthesia time	mn	141	133	0.28	[-6.48 ; 22.50]

Figure 28 : Thermoablation procedures characteristics in TIPS and n-TIPS group

Regarding anaesthetic parameters, jet ventilation was used in 59% of nodules treated in the TIPS group and 70% in the n-TIPS group (p : 0.15). The average procedure time was 68 minutes in the TIPS group and 57 minutes in the control group (p : 0.06) for a general anaesthesia time of 141 minutes versus 133 minutes (p : 0.28).

- Complications

Complications were classified according to Society of Interventional Radiology SIR Score.

Regarding immediate complications, there were 3 complications in the TIPS group and 4 in the n-TIPS group (p : 1; Odds Ratio : 0.95; CI 95 [0.13; 5.85]). In the TIPS group there were two complications classified as SIR B corresponding to two per-procedural liver bleeds, which did not require active management and did not prolong hospitalisation. The third complication, also classified as SIR B, corresponded to a haemothorax during a radiofrequency procedure, of small abundance, which also did not require active management. In the n-TIPS group, there was two hepatic bleeds classified as SIR B for the same reasons as mentioned above; there were also two per-procedure pneumothoraxes requiring drainage (SIR C).

Complications

Minor

- A. No therapy, no consequence
- B. Nominal therapy, no consequence; includes overnight admission for observation only

Major

- C. Require therapy, minor hospitalisation (<48h)
- D. Require major therapy, unplanned increase in level of care, prolonged hospitalisation (>48h)
- E. Permanent adverse sequelae
- F. Death

Figure 19 : SIR Score : Score established by the Society of Interventional Radiology for the classification of complications related to interventional radiology procedures according to their severity.

Two post-procedure complications were identified in the TIPS group at 1 month : one was thrombotic concerning a segmental portal branch (SIR C); the second was a bilioma that formed on a radiofrequency scar of the hepatic dome and then fistulated to the hepatic capsule, pleura and skin with several episodes of infection occurring over several months (SIR D). There was no TIPS thrombosis at 1 month after the operation.

In the control group, a diaphragmatic hernia, asymptomatic, secondary to a radiofrequency procedure was identified on a scan at 6 months (SIR A).

Complications		TIPS	n-TIPS	p-value	Odds-Ratio	CI 95
Immediate complications	n	3	4	1	0.95	[0.13 ; 5.85]
1 month complications	n	2	0			
6 month complications	n	0	1			
Total complications	n	5	5	0.75	1.29	[0.28 ; 5.89]
SIR A	n	0	1			
SIR B	n	3	2			
SIR C	n	1	2			
SIR D	n	1	0			
Bleeding	n	3	2	0.65	1.94	[0.21 ; 23.93]
Biliary complications	n	1	0	0.44		

Figure 30 : Complications characteristics in TIPS and n-TIPS groups

- Survival and recurrence

In terms of local control, local recurrence was observed at 1 year in 8 cases in the TIPS group (13%) as well as in the n-TIPS group (15%). In the 4 patients with TIPS whose treated nodule was located less than 10 mm from the TIPS, there was no recurrence at 1 year, either local or distant.

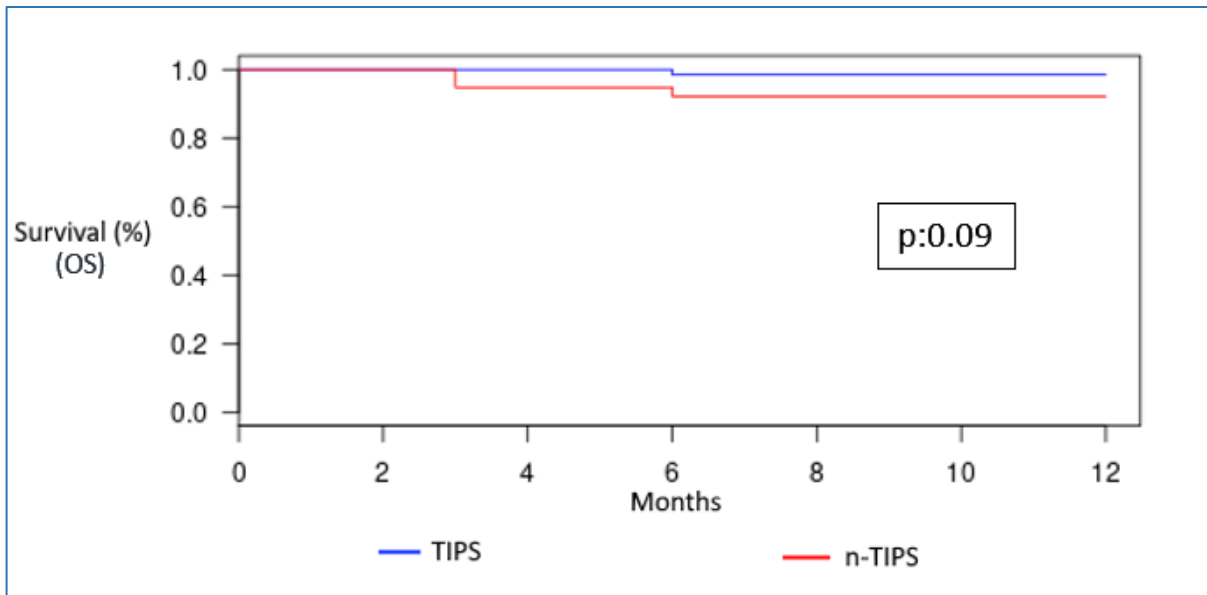

Figure 31 : Per-nodule overall survival in TIPS and n-TIPS groups during 1-year

Regarding 1-year overall survival, there was 1 death in the TIPS group (upper GI bleeding) and 3 in the n-TIPS group (oedema-ascitic decompensation, urinary sepsis and purulent pleurisy), *i.e.* an overall survival per-nodule of 98% and 92% respectively and per-patient of 97% and 90%.

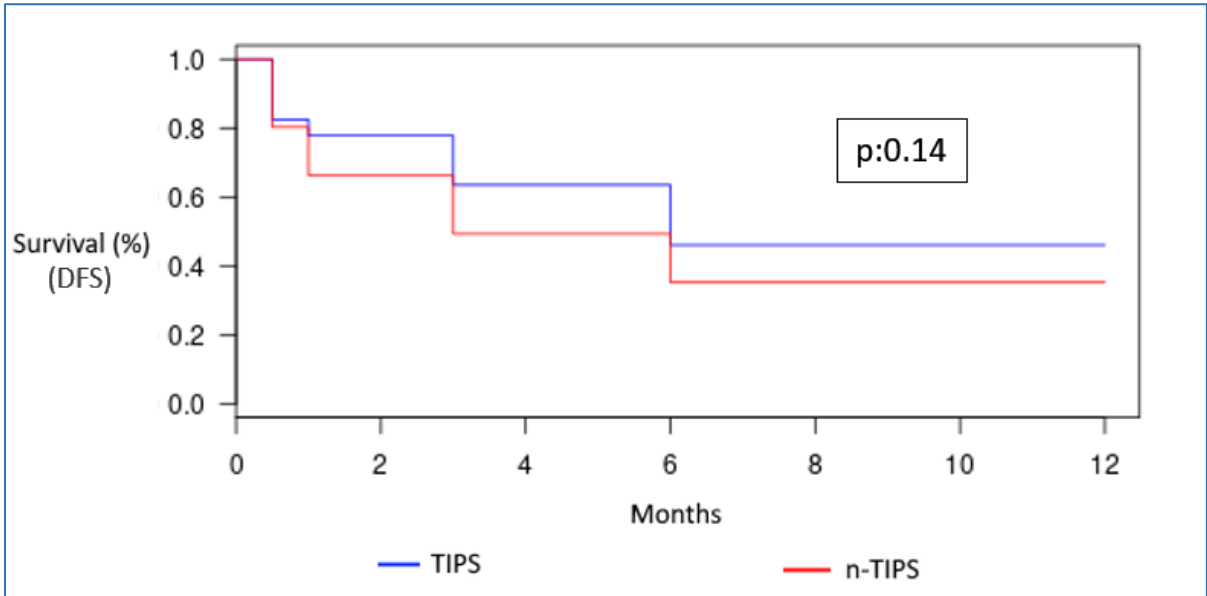

Figure 32 : Per-nodule disease-free survival in TIPS and n-TIPS groups during 1-year follow-up

Regarding 1-year disease-free survival, the rate per nodule was 46% in the TIPS group and 35% in the n-TIPS group and the rate per patient was respectively 59% and 50%.

IV - Discussion

- Comparability of patient characteristics

There is a homogeneity between our two groups concerning viral cirrhosis, whether related to HBV or HCV, which seems essential given that these are the etiologies considered to be the most carcinogenic¹⁹⁰.

Nevertheless, there is also some heterogeneity in other aspects, with a preponderance of ethylic cirrhosis in the TIPS group (95% versus 73% : $p < 0.05$) and a higher proportion of dysmetabolic cirrhosis in the n-TIPS group (39% versus 27% : $p < 0.05$). Similarly, the proportion of diabetic patients was significantly higher in the n-TIPS group. Although the literature does not show any major differences, it does seem that the carcinogenesis associated with dysmetabolic cirrhosis is greater than that associated with ethylic cirrhosis¹⁹¹. In addition, diabetes also appears to be an independent risk factor for HCC¹⁹². The impact of these latter elements may be balanced by some data arguing that non-oncological liver mortality is higher in cirrhotic patients of ethylic origin¹⁹³ and by assumption of increased cancerogenesis in TIPS carriers¹²⁵⁻¹³².

Logically, CHILD and MELD scores are significantly higher in patients with TIPS, since the indications for this device are much more frequent in patients with severe liver disease. It is for the same reasons that a higher proportion of signs of liver failure and portal hypertension are observed, and in particular because certain signs, often radiological, seem to decrease slowly or even incompletely even after reduction of the porto-systemic gradient as suggested by certain publications in transplanted patients¹⁹⁴⁻¹⁹⁶.

The average age of the n-TIPS group was higher (68.98 compared with 65.03 : $p < 0.05$), which could be explained by a potential reluctance to treat elderly patients with TIPS, whose severe liver disease already makes them more fragile and at greater risk of complications.

- TIPS

Concerning TIPS procedure, the data from our study are entirely in line with the standards in the literature, both in terms of the material used, with the use of 8- or 10-mm Viatorr prostheses, the topography of the prostheses with a connection between the right portal branch and the right hepatic vein in 82% of cases, and the results of the procedure with an average porto-systemic gradient estimated at 6 mmHg once TIPS has been put in place^{197,198}.

- Comparability of treated nodules

On many criteria the treated nodules appear comparable between our two groups, first of all concerning their average size, but also concerning their pejorative aspect on imaging with similar mean Li-Rads classifications and a similar rate of nodules classified LR-5.

There was a significant predominance of nodules of perivascular topography in the TIPS group, which are potential vectors of treatment failure and complications.

However, there was a significant difference in prior therapy with only 33% of nodules naïve to treatment in the n-TIPS group versus 81% in the TIPS group ($p < 0.05$) and a trend that was found for each type of management among TACE, thermoablation and surgery. If the hypothesis of sampling variation is the main one, we can try to see other reasons for such differences in proportions.

Regarding surgical resection, it is known that one of the main contraindications is the presence of portal hypertension, which at the same time is one of the main problems in patients requiring TIPS.

Concerning TACE, embolising the arterial network of a liver without portal network has raised questions of safety for several years, especially concerning biliary complications. The data are still discordant in the literature, and although selective TACE appears to be legal, there is still a potential reluctance and a reduction in the theoretical indications for less selective embolisations.

With regard to thermoablation, the indications may have been tempered by the lack of data, as these were published several years after the start of our recruitment.

- Comparability of thermoablation procedures

Thermoablation procedures were comparable in both groups with similar proportions of thermoablation techniques, imaging modalities used for guidance and procedure times.

- Complications

Regarding induced mortality, we did not observe any deaths, neither per-procedurally nor within 30 days after the procedure, in the TIPS group or in the n-TIPS group. This result is in line with what has been observed in the literature, with mortality rates induced by the procedure estimated between 0.15 and 1.4%¹⁹⁹⁻²⁰¹.

Morbidity also appears to be quite comparable between the two groups. Our overall complication rate was 7.5% in the TIPS group and 6% in the n-TIPS group (p : 0.75), which seems to correspond to the average complication rate described in the literature, which is estimated at between 4.1 and 12%²⁰⁰⁻²⁰².

Regarding bleeding complications, there were 3 events in the TIPS group (2 hepatic and 1 thoracic) and 2 hepatic events in the n-TIPS group, *i.e.* rates of 4.5 and 2.5% (p : 0.65). None of these events required active therapy. The comparison of these rates does not show any major difference, despite the predominance of perivascular nodule in TIPS group and global liver hyperarterialisation^{121,122}, but they should obviously be interpreted with caution given the small total number of events.

If we compare our rates with those provided in the literature, they appear to be in the middle range with an estimated bleeding complication rate of between 0.8 and 4.9%^{201,203-208}. This is particularly true as all bleeding complications are recorded in our study, whereas some publications only report bleeding complications considered severe and requiring specific management^{209,210}. Thus, the percentage of haemorrhagic complications requiring embolization or surgical management is estimated at between 0.2 and 2.4%^{211,212}.

Regarding biliary complications, there was one event in the TIPS group, *i.e.* a rate of 1.5%, compared with no cases in the n-TIPS group. Here again, there is no significant

difference between the two groups, despite excess risk of ischemia in a deportalized liver and questions about a potential increased risk of biliary complication. Nonetheless, due to the small number of events, this result should be interpreted with caution.

If we refer to the data in the literature, the rate of biliary complications is estimated to be between 0.5 and 4.2%^{201,207,213-216}, again with disparities between the studies concerning the complications reported, some omitting biliomas and only reporting abscesses for which they observe rates of between 0.3 and 2%^{217,219} and up to 1% of cases of drainage for this complication²¹¹.

Finally, there were no TIPS-related complications, including thrombosis, in the first month post-procedure, which could be reassuring about the risk of damage caused by thermal ablation methods although few nodules were treated close to the TIPS in our study.

- Survival and recurrence

Regarding local control, there was no significant difference between the two groups with a local recurrence rate of 13% in the TIPS group and 15% in the n-TIPS group. This result is consistent with the absence of local recurrence at 1 year in the 4 patients carrying TIPS for whom a nodule located less than 10 mm from the device was treated. This might suggest with great caution that the risk of insufficient treatment and local recurrence induced by the heat-sink effect of TIPS could be put into perspective.

Concerning overall and recurrence-free survival at 1 year, the Kaplan-Meier curves do not appear to differ significantly between the two groups ($p : 0.08$ and $p : 0.14$ respectively). These results appear encouraging concerning the potential risk of excess mortality in patients with TIPS who often have more severe liver disease severity score¹⁰⁸, but also concerning the potential excess risk of recurrence in the latter¹²⁵⁻¹³². Nevertheless, these results must be put into perspective, particularly because of the heterogeneity of our groups with regard to prior treatment which is probably detrimental to the survival and recurrence-free survival of patients in the n-TIPS group.

If the choice of a follow-up by nodule makes it possible to gain in power by an increase in numbers, it is more convenient to express survival per patient rather than per nodule to evaluate our results with the literature. The overall and recurrence-free survival rates at 1 year are respectively 97% and 59% in the TIPS group and 90% and 50% in the n-TIPS group. The literature provides us with an estimated overall survival rate at 1 year of between 87% and 100% while the recurrence-free survival rate is estimated to be between 63.2 and 85.4%^{160,161,165,215,219-223}.

If our rates appear to be lower than those in the literature, it may be due to the fact that the inclusion and exclusion criteria are quite different. Indeed, in our study 25% of our patients underwent thermoablation in a context of multiple nodules (27% in TIPS group and 22% in n-TIPS group ; p : 0.52) whereas many studies only include patients with a single nodule^{161,165,219,220} ; 18% of patients had a CHILD B score (10% in the n-TIPS group) and 3% a CHILD C score (1 patient in the n-TIPS group) whereas many studies only include CHILD A patients and exclude those with signs of portal hypertension^{160,219,220} ; our study did not impose an age restriction whereas some studies select younger patients¹⁶⁰ ; all treated nodules were included regardless of their location, including more unfavourable locations such as perivascular or peribiliary nodules, whereas some studies exclude them or only include nodules that might also be eligible for surgical resection^{160,165,219} ; one study excluded patients with recurrence within 2 months of ablation¹⁶⁰ ; finally, most studies only included patients who were naïve to any treatment for HCC, whereas this represented 54% of the nodules treated in our study (33% in the n-TIPS group)^{161,141,165,219-222}.

V - Conclusion

The management of HCC in patients with TIPS has been the subject of debate for almost 25 years and is expected to become a major issue due to the increasing prevalence of both cirrhosis, HCC and patients with TIPS, especially due to better management of cirrhotic patients.

Hepatic thermoablation is a major radical treatment for BCLC 0- and A-HCC, and our data indicate that it is safe in patients carrying TIPS, including for the device itself.

Fears of undertreatment or early local recurrence in nodules located near the TIPS due to the heat-sink effect do not appear to be verified in this study and thus corroborate the latest data from Yan and *al*²²⁴.

Finally, concerning survival and recurrence-free survival, the efficacy of thermoablation in patients with TIPS does not seem to differ from the efficacy of the same technique in patients without this device.

Thus, this evidence suggests that the management of HCC by thermoablation in patients carrying TIPS should be similar to that in TIPS-naive patients.

Nevertheless, these data need to be confirmed by studies that do not suffer from heterogeneity concerning prior treatments, and, ideally, by larger prospective studies with prolonged follow-up.

REFERENCES

- 1 - GBD 2017 Cirrhosis Collaborators. The global, regional, and national burden of cirrhosis by cause in 195 countries and territories, 1990-2017: a systematic analysis for the Global Burden of Disease Study 2017. *Lancet Gastroenterol Hepatol*. 2020 Mar;5(3):245-266. doi: 10.1016/S2468-1253(19)30349-8. Epub 2020 Jan 22. PMID: 31981519; PMCID: PMC7026710.
- 2 - Poynard T, Lebray P, Ingiliz P, Varaut A, Varsat B, Ngo Y, Norha P, Munteanu M, Drane F, Messous D, Bismut FI, Carrau JP, Massard J, Ratzu V, Giordanella JP. Prevalence of liver fibrosis and risk factors in a general population using non-invasive biomarkers (FibroTest). *BMC Gastroenterol*. 2010 Apr 22;10:40. doi: 10.1186/1471-230X-10-40. PMID: 20412588; PMCID: PMC2864202.
- 3 - Sicras-Mainar A, Aller R, Crespo J, Calleja JL, Turnes J, Romero Gómez M, Agustín S. Overall clinical and economic impact of non-alcoholic fatty liver disease. *Rev Esp Enferm Dig*. 2021 Jun;113(6):396-403. doi: 10.17235/reed.2020.7238/2020. PMID: 33222473.
- 4 - Van der Hilst CS, Ijtsma AJ, Slooff MJ, Tenvergert EM. Cost of liver transplantation: a systematic review and meta-analysis comparing the United States with other OECD countries. *Med Care Res Rev*. 2009 Feb;66(1):3-22. doi: 10.1177/1077558708324299. Epub 2008 Nov 3. PMID: 18981263.
- 5 - <https://www.legifrance.gouv.fr/loda/id/JORFTEXT000038880874/>
- 6 - <https://solidarites-sante.gouv.fr/prevention-en-sante/addictions/article/l-addiction-a-l-alcool>
- 7 - Emdin CA, Haas M, Ajmera V, et al. Association of genetic variation with cirrhosis: a multi-trait genome-wide association and gene-environment interaction study. *Gastroenterology* 2020; 160: 1620–33.
- 8 - Carlsson B, Lindén D, Brolén G, et al. Review article: the emerging role of genetics in precision medicine for patients with non-alcoholic steatohepatitis. *Aliment Pharmacol Ther* 2020; 51: 1305–20.
- 9 - Stickel F, Moreno C, Hampe J, Morgan MY. The genetics of alcohol dependence and alcohol-related liver disease. *J Hepatol* 2017; 66: 195–211
- 10 - Abul-Husn NS, Cheng X, Li AH, et al. A protein-truncating HSD17B13 variant and protection from chronic liver disease. *N Engl J Med* 2018; 378: 1096–106.
- 11 - European Association for the Study of the Liver (EASL); European Association for the Study of Diabetes (EASD); European Association for the Study of Obesity (EASO). EASL-EASD-EASO Clinical Practice Guidelines for the management of non-alcoholic fatty liver disease. *J Hepatol*.

2016 Jun;64(6):1388-402. doi: 10.1016/j.jhep.2015.11.004. Epub 2016 Apr 7. PMID: 27062661.

12 - Okanoue T, Mori T, Sakamoto S, Itoh Y. Role of sinusoidal endothelial cells in liver disease. *J Gastroenterol Hepatol.* 1995;10 Suppl 1:S35-7. doi: 10.1111/j.1440-1746.1995.tb01794.x. PMID: 8589339.

13 - Mori T, Okanoue T, Sawa Y, Hori N, Ohta M, Kagawa K. Defenestration of the sinusoidal endothelial cell in a rat model of cirrhosis. *Hepatology.* 1993 May;17(5):891-7. PMID: 8491454.

14 - Wisse E. An electron microscopic study of the fenestrated endothelial lining of rat liver sinusoids. *J Ultrastruct Res.* 1970 Apr;31(1):125-50. doi: 10.1016/s0022-5320(70)90150-4. PMID: 5442603.

15 - Ferrell L. Liver pathology: cirrhosis, hepatitis, and primary liver tumors. Update and diagnostic problems. *Mod Pathol.* 2000 Jun;13(6):679-704. doi: 10.1038/modpathol.3880119. PMID: 10874674.

16 - Iwakiri Y, Groszmann RJ. Vascular endothelial dysfunction in cirrhosis. *J Hepatol.* 2007 May;46(5):927-34. doi: 10.1016/j.jhep.2007.02.006. Epub 2007 Mar 5. PMID: 17391799.

17 - Shah V, Haddad FG, Garcia-Cardena G, Frangos JA, Mennone A, Groszmann RJ, Sessa WC. Liver sinusoidal endothelial cells are responsible for nitric oxide modulation of resistance in the hepatic sinusoids. *J Clin Invest.* 1997 Dec 1;100(11):2923-30. doi: 10.1172/JCI119842. PMID: 9389760; PMCID: PMC508500.

18 - Gupta TK, Toruner M, Chung MK, Groszmann RJ. Endothelial dysfunction and decreased production of nitric oxide in the intrahepatic microcirculation of cirrhotic rats. *Hepatology.* 1998 Oct;28(4):926-31. doi: 10.1002/hep.510280405. PMID: 9755227.

19 - Usami M, Miyoshi M, Yamashita H. Gut microbiota and host metabolism in liver cirrhosis. *World J Gastroenterol.* 2015 Nov 7;21(41):11597-608. doi: 10.3748/wjg.v21.i41.11597. PMID: 26556989; PMCID: PMC4631963.

20 - Gibert-Ramos A, Sanfeliu-Redondo D, Aristu-Zabalza P, Martínez-Alcocer A, Gracia-Sancho J, Guixé-Muntet S, Fernández-Iglesias A. The Hepatic Sinusoid in Chronic Liver Disease: The Optimal Milieu for Cancer. *Cancers (Basel).* 2021 Nov 15;13(22):5719. doi: 10.3390/cancers13225719. PMID: 34830874; PMCID: PMC8616349.

21 - Fraser R, Bosanquet AG, Day WA. Filtration of chylomicrons by the liver may influence cholesterol metabolism and atherosclerosis. *Atherosclerosis.* 1978 Feb;29(2):113-23. doi: 10.1016/0021-9150(78)90001-1. PMID: 206268.

22 - Li R, Oteiza A, Sørensen KK, McCourt P, Olsen R, Smedsrød B, Svistounov D. Role of liver sinusoidal endothelial cells and stabilins in elimination of oxidized low-density lipoproteins. *Am J Physiol Gastrointest Liver Physiol.* 2011 Jan;300(1):G71-81. doi: 10.1152/ajpgi.00215.2010. Epub 2010 Oct 28. PMID: 21030611; PMCID: PMC3025507.

- 23 - Ganesan LP, Mates JM, Cheplowitz AM, Avila CL, Zimmerer JM, Yao Z, Maiseyeu A, Rajaram MV, Robinson JM, Anderson CL. Scavenger receptor B1, the HDL receptor, is expressed abundantly in liver sinusoidal endothelial cells. *Sci Rep*. 2016 Feb 11;6:20646. doi: 10.1038/srep20646. PMID: 26865459; PMCID: PMC4749959.
- 24 - Ganesan LP, Kim J, Wu Y, Mohanty S, Phillips GS, Birmingham DJ, Robinson JM, Anderson CL. FcγRIIb on liver sinusoidal endothelium clears small immune complexes. *J Immunol*. 2012 Nov 15;189(10):4981-8. doi: 10.4049/jimmunol.1202017. Epub 2012 Oct 10. PMID: 23053513; PMCID: PMC4381350.
- 25 - Wu J, Meng Z, Jiang M, Zhang E, Tripler M, Broering R, Bucchi A, Krux F, Dittmer U, Yang D, Roggendorf M, Gerken G, Lu M, Schlaak JF. Toll-like receptor-induced innate immune responses in non-parenchymal liver cells are cell type-specific. *Immunology*. 2010 Mar;129(3):363-74. doi: 10.1111/j.1365-2567.2009.03179.x. Epub 2009 Nov 16. PMID: 19922426; PMCID: PMC2826681.
- 26 - Wittlich M, Dudek M, Böttcher JP, Schanz O, Hegenbarth S, Bopp T, Schmitt E, Kurts C, Garbers C, Rose John S, Knolle PA, Wöhleber D. Liver sinusoidal endothelial cell cross-priming is supported by CD4 T cell-derived IL-2. *J Hepatol*. 2017 May;66(5):978-986. doi: 10.1016/j.jhep.2016.12.015. Epub 2016 Dec 23. PMID: 28025060.
- 27 - Limmer A, Ohl J, Wingender G, Berg M, Jüngerkes F, Schumak B, Djandji D, Scholz K, Klevenz A, Hegenbarth S, Momburg F, Hämmerling GJ, Arnold B, Knolle PA. Cross-presentation of oral antigens by liver sinusoidal endothelial cells leads to CD8 T cell tolerance. *Eur J Immunol*. 2005 Oct;35(10):2970-81. doi: 10.1002/eji.200526034. PMID: 16163670.
- 28 - Dixon LJ, Barnes M, Tang H, Pritchard MT, Nagy LE. Kupffer cells in the liver. *Compr Physiol*. 2013 Apr;3(2):785-97. doi: 10.1002/cphy.c120026. PMID: 23720329; PMCID: PMC4748178.
- 29 - Tsuchida T, Friedman SL. Mechanisms of hepatic stellate cell activation. *Nat Rev Gastroenterol Hepatol*. 2017 Jul;14(7):397-411. doi: 10.1038/nrgastro.2017.38. Epub 2017 May 10. PMID: 28487545.
- 30 - Bhunchet E, Fujieda K. Capillarization and venularization of hepatic sinusoids in porcine serum-induced rat liver fibrosis: a mechanism to maintain liver blood flow. *Hepatology*. 1993 Dec;18(6):1450-8. PMID: 7694897.
- 31 - Marvie P, Lisbonne M, L'helgoualc'h A, Rauch M, Turlin B, Preisser L, Bourd-Boittin K, Théret N, Gascan H, Piquet-Pellorce C, Samson M. Interleukin-33 overexpression is associated with liver fibrosis in mice and humans. *J Cell Mol Med*. 2010 Jun;14(6B):1726-39. doi: 10.1111/j.1582-4934.2009.00801.x. Epub 2009 Jun 5. PMID: 19508382; PMCID: PMC3829034.
- 32 - Yokomori H, Oda M, Yoshimura K, Hibi T. Recent advances in liver sinusoidal endothelial ultrastructure and fine structure immunocytochemistry. *Micron*. 2012 Feb;43(2-3):129-34. doi: 10.1016/j.micron.2011.08.002. Epub 2011 Aug 11. PMID: 21906955.

- 33 - Kolios G, Valatas V, Kouroumalis E. Role of Kupffer cells in the pathogenesis of liver disease. *World J Gastroenterol*. 2006 Dec 14;12(46):7413-20. doi: 10.3748/wjg.v12.i46.7413. PMID: 17167827; PMCID: PMC4087584.
- 34 - Matsuoka M, Tsukamoto H. Stimulation of hepatic lipocyte collagen production by Kupffer cell-derived transforming growth factor beta: implication for a pathogenetic role in alcoholic liver fibrogenesis. *Hepatology*. 1990 Apr;11(4):599-605. doi: 10.1002/hep.1840110412. PMID: 2328954.
- 35 - Canbay A, Feldstein AE, Higuchi H, Werneburg N, Grambihler A, Bronk SF, Gores GJ. Kupffer cell engulfment of apoptotic bodies stimulates death ligand and cytokine expression. *Hepatology*. 2003 Nov;38(5):1188-98. doi: 10.1053/jhep.2003.50472. PMID: 14578857.
- 36 - Gressner AM, Weiskirchen R. Modern pathogenetic concepts of liver fibrosis suggest stellate cells and TGF-beta as major players and therapeutic targets. *J Cell Mol Med*. 2006 Jan-Mar;10(1):76-99. doi: 10.1111/j.1582-4934.2006.tb00292.x. PMID: 16563223; PMCID: PMC3933103.
- 37 - Schattenberg JM, Nagel M, Kim YO, Kohl T, Wörns MA, Zimmermann T, Schad A, Longerich T, Schuppan D, He YW, Galle PR, Schuchmann M. Increased hepatic fibrosis and JNK2-dependent liver injury in mice exhibiting hepatocyte-specific deletion of cFLIP. *Am J Physiol Gastrointest Liver Physiol*. 2012 Aug 15;303(4):G498-506. doi: 10.1152/ajpgi.00525.2011. Epub 2012 Jun 14. PMID: 22700824.
- 38 - Brenner DA. Liver fibrosis. *J Clin Invest*. 2005 Feb;115(2):209-18. doi: 10.1172/JCI24282. Erratum in: *J Clin Invest*. 2005 Apr;115(4):1100. PMID: 15690074; PMCID: PMC546435.
- 39 - Bosch J, Groszmann RJ, Shah VH. Evolution in the understanding of the pathophysiological basis of portal hypertension: How changes in paradigm are leading to successful new treatments. *J Hepatol*. 2015 Apr;62(1 Suppl):S121-30. doi: 10.1016/j.jhep.2015.01.003. PMID: 25920081; PMCID: PMC4519833.
- 40 - Rockey DC, Housset CN, Friedman SL. Activation-dependent contractility of rat hepatic lipocytes in culture and in vivo. *J Clin Invest*. 1993 Oct;92(4):1795-804. doi: 10.1172/JCI116769. PMID: 8408632; PMCID: PMC288342.
- 41 - Graupera M, García-Pagán JC, Abraldes JG, Peralta C, Bragulat M, Corominola H, Bosch J, Rodés J. Cyclooxygenase-derived products modulate the increased intrahepatic resistance of cirrhotic rat livers. *Hepatology*. 2003 Jan;37(1):172-81. doi: 10.1053/jhep.2003.50004. PMID: 12500202.
- 42 - Schrier RW, Arroyo V, Bernardi M, Epstein M, Henriksen JH, Rodés J. Peripheral arterial vasodilation hypothesis: a proposal for the initiation of renal sodium and water retention in cirrhosis. *Hepatology*. 1988 Sep-Oct;8(5):1151-7. doi: 10.1002/hep.1840080532. PMID: 2971015.

43 - Gine`s P, Ferná´ndez-Esperrach G, Arroyo V. Ascites and renal functional abnormalities in cirrhosis: pathogenesis and treatment. *Baillie`re Clin Gastroenterol* 1997; 11:365–85

44 - Davies T, Wythe S, O'Beirne J, Martin D, Gilbert-Kawai E. Review article: the role of the microcirculation in liver cirrhosis. *Aliment Pharmacol Ther.* 2017 Nov;46(9):825-835. doi: 10.1111/apt.14279. PMID: 29023881.

45 - Guevara M, Bru C, Ginès P, Fernández-Esparrach G, Sort P, Bataller R, Jiménez W, Arroyo V, Rodés. Increased cerebrovascular resistance in cirrhotic patients with ascites. *Hepatology.* 1998 Jul;28(1):39-44. doi: 10.1002/hep.510280107. PMID: 9657094.

46 - Newby DE, Hayes PC. Hyperdynamic circulation in liver cirrhosis: not peripheral vasodilatation but 'splanchnic steal'. *QJM.* 2002 Dec;95(12):827-30. doi: 10.1093/qjmed/95.12.827. PMID: 12454326.

47 - Sung H, Ferlay J, Siegel RL, Laversanne M, Soerjomataram I, Jemal A, Bray F. Global Cancer Statistics 2020: GLOBOCAN Estimates of Incidence and Mortality Worldwide for 36 Cancers in 185 Countries. *CA Cancer J Clin.* 2021 May;71(3):209-249. doi: 10.3322/caac.21660. Epub 2021 Feb 4. PMID: 33538338.

48 - Llovet JM, Zucman-Rossi J, Pikarsky E, Sangro B, Schwartz M, Sherman M, Gores G. Hepatocellular carcinoma. *Nat Rev Dis Primers.* 2016 Apr 14;2:16018. doi: 10.1038/nrdp.2016.18. PMID: 27158749.

49 - Sartorius K, Sartorius B, Aldous C, Govender PS, Madiba TE. Global and country underestimation of hepatocellular carcinoma (HCC) in 2012 and its implications. *Cancer Epidemiol.* 2015 Jun;39(3):284-90. doi: 10.1016/j.canep.2015.04.006. Epub 2015 Apr 25. PMID: 25922178.

50 - Nault JC, Datta S, Imbeaud S, Franconi A, Mallet M, Couchy G, Letouzé E, Pilati C, Verret B, Blanc JF, Balabaud C, Calderaro J, Laurent A, Letexier M, Bioulac-Sage P, Calvo F, Zucman-Rossi J. Recurrent AAV2-related insertional mutagenesis in human hepatocellular carcinomas. *Nat Genet.* 2015 Oct;47(10):1187-93. doi: 10.1038/ng.3389. Epub 2015 Aug 24. PMID: 26301494.

51 - Fattovich G, Stroffolini T, Zagni I, Donato F. Hepatocellular carcinoma in cirrhosis: incidence and risk factors. *Gastroenterology.* 2004 Nov;127(5 Suppl 1):S35-50. doi: 10.1053/j.gastro.2004.09.014. PMID: 15508101.

52 - White DL, Li D, Nurgalieva Z, El-Serag HB. Genetic variants of glutathione S-transferase as possible risk factors for hepatocellular carcinoma: a HuGE systematic review and meta-analysis. *Am J Epidemiol.* 2008 Feb 15;167(4):377-89. doi: 10.1093/aje/kwm315. Epub 2007 Dec 7. PMID: 18065725.

53 - El-Serag HB, Rudolph KL. Hepatocellular carcinoma: epidemiology and molecular carcinogenesis. *Gastroenterology.* 2007 Jun;132(7):2557-76. doi: 10.1053/j.gastro.2007.04.061. PMID: 17570226.

54 - Van Gijssel HE, Maassen CB, Mulder GJ, Meerman JH. p53 protein expression by hepatocarcinogens in the rat liver and its potential role in mitoinhibition of normal hepatocytes as a mechanism of hepatic tumour promotion. *Carcinogenesis*. 1997 May;18(5):1027-33. doi: 10.1093/carcin/18.5.1027. PMID: 9163691.

55 - Choudhury AR, Ju Z, Djojotubroto MW, Schienke A, Lechel A, Schaetzlein S, Jiang H, Stepczynska A, Wang C, Buer J, Lee HW, von Zglinicki T, Ganser A, Schirmacher P, Nakauchi H, Rudolph KL. Cdkn1a deletion improves stem cell function and lifespan of mice with dysfunctional telomeres without accelerating cancer formation. *Nat Genet*. 2007 Jan;39(1):99-105. doi: 10.1038/ng1937. Epub 2006 Dec 3. Erratum in: *Nat Genet*. 2020 May;52(5):548. PMID: 17143283.

56 - Wright WE, Shay JW. The two-stage mechanism controlling cellular senescence and immortalization. *Exp Gerontol*. 1992 Jul-Aug;27(4):383-9. doi: 10.1016/0531-5565(92)90069-c. PMID: 1333985.

57 - d'Adda di Fagagna F, Reaper PM, Clay-Farrace L, Fiegler H, Carr P, Von Zglinicki T, Saretzki G, Carter NP, Jackson SP. A DNA damage checkpoint response in telomere-initiated senescence. *Nature*. 2003 Nov 13;426(6963):194-8. doi: 10.1038/nature02118. Epub 2003 Nov 5. PMID: 14608368.

58 - Llovet JM, Zucman-Rossi J, Pikarsky E, Sangro B, Schwartz M, Sherman M, Gores G. Hepatocellular carcinoma. *Nat Rev Dis Primers*. 2016 Apr 14;2:16018. doi: 10.1038/nrdp.2016.18. PMID: 27158749.

59 - Zhang BH, Yang BH, Tang ZY. Randomized controlled trial of screening for hepatocellular carcinoma. *J Cancer Res Clin Oncol*. 2004 Jul;130(7):417-22. doi: 10.1007/s00432-004-0552-0. PMID: 15042359.

60 - Llovet JM, Kelley RK, Villanueva A, Singal AG, Pikarsky E, Roayaie S, Lencioni R, Koike K, Zucman-Rossi J, Finn RS. Hepatocellular carcinoma. *Nat Rev Dis Primers*. 2021 Jan 21;7(1):6. doi: 10.1038/s41572-020-00240-3. PMID: 33479224.

61 - Andersson KL, Salomon JA, Goldie SJ, Chung RT. Cost effectiveness of alternative surveillance strategies for hepatocellular carcinoma in patients with cirrhosis. *Clin Gastroenterol Hepatol*. 2008 Dec;6(12):1418-24. doi: 10.1016/j.cgh.2008.08.005. Epub 2008 Aug 19. PMID: 18848905; PMCID: PMC4340842.

62 - Joshi K, Mendler M, Gish R, Loomba R, Kuo A, Patton H, Kono Y. Hepatocellular carcinoma surveillance: a national survey of current practices in the USA. *Dig Dis Sci*. 2014 Dec;59(12):3073-7. doi: 10.1007/s10620-014-3256-6. Epub 2014 Jul 16. PMID: 25027206.

63 - Kim SY, An J, Lim YS, Han S, Lee JY, Byun JH, Won HJ, Lee SJ, Lee HC, Lee YS. MRI With Liver-Specific Contrast for Surveillance of Patients With Cirrhosis at High Risk of Hepatocellular Carcinoma. *JAMA Oncol*. 2017 Apr 1;3(4):456-463. doi: 10.1001/jamaoncol.2016.3147. PMID: 27657493; PMCID: PMC5470420.

64 - Tzartzeva K, Obi J, Rich NE, Parikh ND, Marrero JA, Yopp A, Waljee AK, Singal AG. Surveillance Imaging and Alpha Fetoprotein for Early Detection of Hepatocellular Carcinoma in Patients With Cirrhosis: A Meta-analysis. *Gastroenterology*. 2018 May;154(6):1706-1718.e1. doi: 10.1053/j.gastro.2018.01.064. Epub 2018 Feb 6. PMID: 29425931; PMCID: PMC5927818.

65 - Zhang B, Yang B. Combined alpha fetoprotein testing and ultrasonography as a screening test for primary liver cancer. *J Med Screen*. 1999;6(2):108-10. doi: 10.1136/jms.6.2.108. PMID: 10444731.

66 - Johnson PJ, Pirrie SJ, Cox TF, Berhane S, Teng M, Palmer D, Morse J, Hull D, Patman G, Kagebayashi C, Hussain S, Graham J, Reeves H, Satomura S. The detection of hepatocellular carcinoma using a prospectively developed and validated model based on serological biomarkers. *Cancer Epidemiol Biomarkers Prev*. 2014 Jan;23(1):144-53. doi: 10.1158/1055-9965.EPI-13-0870. Epub 2013 Nov 12. PMID: 24220911.

67 - Best J, Bechmann LP, Sowa JP, Sydor S, Dechêne A, Pflanz K, Bedreli S, Schotten C, Geier A, Berg T, Fischer J, Vogel A, Bantel H, Weinmann A, Schattenberg JM, Huber Y, Wege H, von Felden J, Schulze K, Bettinger D, Thimme R, Sinner F, Schütte K, Weiss KH, Toyoda H, Yasuda S, Kumada T, Berhane S, Wichert M, Heider D, Gerken G, Johnson P, Canbay A. GALAD Score Detects Early Hepatocellular Carcinoma in an International Cohort of Patients With Nonalcoholic Steatohepatitis. *Clin Gastroenterol Hepatol*. 2020 Mar;18(3):728-735.e4. doi: 10.1016/j.cgh.2019.11.012. Epub 2019 Nov 8. PMID: 31712073.

68 - Schotten C, Ostertag B, Sowa JP, Manka P, Bechmann LP, Hilgard G, Marquardt C, Wichert M, Toyoda H, Lange CM, Canbay A, Johnson P, Wedemeyer H, Best J. GALAD Score Detects Early-Stage Hepatocellular Carcinoma in a European Cohort of Chronic Hepatitis B and C Patients. *Pharmaceuticals (Basel)*. 2021 Jul 27;14(8):735. doi: 10.3390/ph14080735. PMID: 34451832; PMCID: PMC8401792.

69 - Yang JD, Addissie BD, Mara KC, Harmsen WS, Dai J, Zhang N, Wongjarupong N, Ali HM, Ali HA, Hassan FA, Lavu S, Cvinar JL, Giama NH, Moser CD, Miyabe K, Allotey LK, Algeciras-Schimmich A, Theobald JP, Ward MM, Nguyen MH, Befeler AS, Reddy KR, Schwartz M, Harnois DM, Yamada H, Srivastava S, Rinaudo JA, Gores GJ, Feng Z, Marrero JA, Roberts LR. GALAD Score for Hepatocellular Carcinoma Detection in Comparison with Liver Ultrasound and Proposal of GALADUS Score. *Cancer Epidemiol Biomarkers Prev*. 2019 Mar;28(3):531-538. doi: 10.1158/1055-9965.EPI-18-0281. Epub 2018 Nov 21. PMID: 30464023; PMCID: PMC6401221.

70 - European Association for the Study of the Liver. EASL Clinical Practice Guidelines: Management of hepatocellular carcinoma. *J Hepatol*. 2018 Jul;69(1):182-236. doi: 10.1016/j.jhep.2018.03.019. Epub 2018 Apr 5. Erratum in: *J Hepatol*. 2019 Apr;70(4):817. PMID: 29628281.

71 - Bruix J, Sherman M, Llovet JM, Beaugrand M, Lencioni R, Burroughs AK, Christensen E, Pagliaro L, Colombo M, Rodés J; EASL Panel of Experts on HCC. Clinical management of hepatocellular carcinoma. Conclusions of the Barcelona-2000 EASL conference. *European*

Association for the Study of the Liver. *J Hepatol*. 2001 Sep;35(3):421-30. doi: 10.1016/s0168-8278(01)00130-1. PMID: 11592607.

72 - Bruix J, Sherman M; Practice Guidelines Committee, American Association for the Study of Liver Diseases. Management of hepatocellular carcinoma. *Hepatology*. 2005 Nov;42(5):1208-36. doi: 10.1002/hep.20933. PMID: 16250051.

73 - Matsui O, Kobayashi S, Sanada J, Kouda W, Ryu Y, Kozaka K, Kitao A, Nakamura K, Gabata T. Hepatocellular nodules in liver cirrhosis: hemodynamic evaluation (angiography-assisted CT) with special reference to multi-step hepatocarcinogenesis. *Abdom Imaging*. 2011 Jun;36(3):264-72. doi: 10.1007/s00261-011-9685-1. PMID: 21267562; PMCID: PMC3102849.

74 - Forner A, Vilana R, Ayuso C, Bianchi L, Solé M, Ayuso JR, Boix L, Sala M, Varela M, Llovet JM, Brú C, Bruix J. Diagnosis of hepatic nodules 20 mm or smaller in cirrhosis: Prospective validation of the noninvasive diagnostic criteria for hepatocellular carcinoma. *Hepatology*. 2008 Jan;47(1):97-104. doi: 10.1002/hep.21966. Erratum in: *Hepatology*. 2008 Feb;47(2):769. PMID: 18069697.

75 - Lee YJ, Lee JM, Lee JS, Lee HY, Park BH, Kim YH, Han JK, Choi BI. Hepatocellular carcinoma: diagnostic performance of multidetector CT and MR imaging-a systematic review and meta-analysis. *Radiology*. 2015 Apr;275(1):97-109. doi: 10.1148/radiol.14140690. Epub 2015 Jan 5. PMID: 25559230.

76 - Yu MH, Kim JH, Yoon JH, Kim HC, Chung JW, Han JK, Choi BI. Small (≤ 1 -cm) hepatocellular carcinoma: diagnostic performance and imaging features at gadoxetic acid-enhanced MR imaging. *Radiology*. 2014 Jun;271(3):748-60. doi: 10.1148/radiol.14131996. Epub 2014 Feb 1. PMID: 24588677.

77 - Kim HD, Lim YS, Han S, An J, Kim GA, Kim SY, Lee SJ, Won HJ, Byun JH. Evaluation of early-stage hepatocellular carcinoma by magnetic resonance imaging with gadoxetic acid detects additional lesions and increases overall survival. *Gastroenterology*. 2015 Jun;148(7):1371-82. doi: 10.1053/j.gastro.2015.02.051. Epub 2015 Feb 28. PMID: 25733098.

78 - Park YS, Lee CH, Yoo JL, Kim IS, Kiefer B, Woo ST, Kim KA, Park CM. Hepatic Arterial Phase in Gadoxetic Acid-Enhanced Liver Magnetic Resonance Imaging: Analysis of Respiratory Patterns and Their Effect on Image Quality. *Invest Radiol*. 2016 Feb;51(2):127-33. doi: 10.1097/RLI.0000000000000211. PMID: 26418367.

79 - Wildner D, Bernatik T, Greis C, Seitz K, Neurath MF, Strobel D. CEUS in hepatocellular carcinoma and intrahepatic cholangiocellular carcinoma in 320 patients - early or late washout matters: a subanalysis of the DEGUM multicenter trial. *Ultraschall Med*. 2015 Apr;36(2):132-9. doi: 10.1055/s-0034-1399147. Epub 2015 Mar 26. PMID: 25812115.

80 - Wildner D, Pfeifer L, Goertz RS, Bernatik T, Sturm J, Neurath MF, Strobel D. Dynamic contrast-enhanced ultrasound (DCE-US) for the characterization of hepatocellular carcinoma and cholangiocellular carcinoma. *Ultraschall Med*. 2014 Dec;35(6):522-7. doi: 10.1055/s-0034-1385170. Epub 2014 Sep 9. PMID: 25202903.

- 81 - Renzulli M, Clemente A, Brocchi S, Milandri M, Lucidi V, Vukotic R, Cappabianca S, Golfieri R. LI-RADS: a great opportunity not to be missed. *Eur J Gastroenterol Hepatol*. 2019 Mar;31(3):283-288. doi: 10.1097/MEG.0000000000001269. PMID: 30234643.
- 82 - Llovet JM, Brú C, Bruix J. Prognosis of hepatocellular carcinoma: the BCLC staging classification. *Semin Liver Dis*. 1999;19(3):329-38. doi: 10.1055/s-2007-1007122. PMID: 10518312.
- 83 - Reig M, Forner A, Rimola J, Ferrer-Fàbrega J, Burrel M, Garcia-Criado Á, Kelley RK, Galle PR, Mazzaferro V, Salem R, Sangro B, Singal AG, Vogel A, Fuster J, Ayuso C, Bruix J. BCLC strategy for prognosis prediction and treatment recommendation: The 2022 update. *J Hepatol*. 2022 Mar;76(3):681-693. doi: 10.1016/j.jhep.2021.11.018. Epub 2021 Nov 19. PMID: 34801630; PMCID: PMC8866082.
- 84 - Berzigotti A, Reig M, Abraldes JG, Bosch J, Bruix J. Portal hypertension and the outcome of surgery for hepatocellular carcinoma in compensated cirrhosis: a systematic review and meta-analysis. *Hepatology*. 2015 Feb;61(2):526-36. doi: 10.1002/hep.27431. Epub 2015 Jan 5. Erratum in: *Hepatology*. 2016 Jan;63(1):349. PMID: 25212123.
- 85 - Finn RS, Qin S, Ikeda M, Galle PR, Ducreux M, Kim TY, Kudo M, Breder V, Merle P, Kaseb AO, Li D, Verret W, Xu DZ, Hernandez S, Liu J, Huang C, Mulla S, Wang Y, Lim HY, Zhu AX, Cheng AL; IMbrave150 Investigators. Atezolizumab plus Bevacizumab in Unresectable Hepatocellular Carcinoma. *N Engl J Med*. 2020 May 14;382(20):1894-1905. doi: 10.1056/NEJMoa1915745. PMID: 32402160.
- 86 - Abou-Alfa GK, Chan SL, Kudo M, Lau G, Kelley RK, Furuse J, et al. Phase 3 randomized, open-label, multicenter study of tremelimumab (T) and durvalumab (D) as first-line therapy in patients (pts) with unresectable hepatocellular carcinoma (uHCC): HIMALAYA. *J Clin Oncol* 2022;40(4 Suppl.):379
- 87 - Wahl DR, Stenmark MH, Tao Y, Pollom EL, Caoili EM, Lawrence TS, Schipper MJ, Feng M. Outcomes After Stereotactic Body Radiotherapy or Radiofrequency Ablation for Hepatocellular Carcinoma. *J Clin Oncol*. 2016 Feb 10;34(5):452-9. doi: 10.1200/JCO.2015.61.4925. Epub 2015 Nov 30. PMID: 26628466; PMCID: PMC4872011.
- 88 - Lee J, Shin IS, Yoon WS, Koom WS, Rim CH. Comparisons between radiofrequency ablation and stereotactic body radiotherapy for liver malignancies: Meta-analyses and a systematic review. *Radiother Oncol*. 2020 Apr;145:63-70. doi: 10.1016/j.radonc.2019.12.004. Epub 2020 Jan 7. PMID: 31923711.
- 89 - Cardarelli-Leite L, Chung J, Klass D, Marquez V, Chou F, Ho S, Walton H, Lim H, Tae Wan Kim P, Hadjivassiliou A, Liu DM. Ablative Transarterial Radioembolization Improves Survival in Patients with HCC and Portal Vein Tumor Thrombus. *Cardiovasc Intervent Radiol*. 2020 Mar;43(3):411-422. doi: 10.1007/s00270-019-02404-5. Epub 2020 Jan 6. PMID: 31909439.

- 90 - Salem R, Johnson GE, Kim E, Riaz A, Bishay V, Boucher E, Fowers K, Lewandowski R, Padia SA. Yttrium-90 Radioembolization for the Treatment of Solitary, Unresectable HCC: The LEGACY Study. *Hepatology*. 2021 Nov;74(5):2342-2352. doi: 10.1002/hep.31819. Epub 2021 Jun 11. PMID: 33739462; PMCID: PMC8596669.
- 91 - Shiina S, Sato K, Tateishi R, Shimizu M, Ohama H, Hatanaka T, Takawa M, Nagamatsu H, Imai Y. Percutaneous Ablation for Hepatocellular Carcinoma: Comparison of Various Ablation Techniques and Surgery. *Can J Gastroenterol Hepatol*. 2018 Jun 3;2018:4756147. doi: 10.1155/2018/4756147. PMID: 29974040; PMCID: PMC6008833.
- 92 - Zimmerman A, Grand D, Charpentier KP. Irreversible electroporation of hepatocellular carcinoma: patient selection and perspectives. *J Hepatocell Carcinoma*. 2017 Mar 13;4:49-58. doi: 10.2147/JHC.S129063. PMID: 28331845; PMCID: PMC5357069.
- 93 - Freeman E, Cheung W, Ferdousi S, Kavnaudias H, Majeed A, Kemp W, Roberts SK. Irreversible electroporation versus radiofrequency ablation for hepatocellular carcinoma: a single centre propensity-matched comparison. *Scand J Gastroenterol*. 2021 Aug;56(8):942-947. doi: 10.1080/00365521.2021.1930145. Epub 2021 May 30. PMID: 34057003.
- 94 - Freeman E, Cheung W, Kavnaudias H, Majeed A, Kemp W, Roberts SK. Irreversible Electroporation For Hepatocellular Carcinoma: Longer-Term Outcomes At A Single Centre. *Cardiovasc Intervent Radiol*. 2021 Feb;44(2):247-253. doi: 10.1007/s00270-020-02666-4. Epub 2020 Oct 13. Erratum in: *Cardiovasc Intervent Radiol*. 2020 Nov 16;: PMID: 33051707.
- 95 - Shi X, O'Neill C, Wang X, Chen Y, Yu Y, Tan M, Lv G, Li Y, Martin RC. Irreversible electroporation enhances immunotherapeutic effect in the off-target tumor in a murine model of orthotopic HCC. *Am J Cancer Res*. 2021 Jun 15;11(6):3304-3319. PMID: 34249464; PMCID: PMC8263666.
- 96 - Guo X, Du F, Liu Q, Guo Y, Wang Q, Huang W, Wang Z, Ding X, Wu Z. Immunological effect of irreversible electroporation on hepatocellular carcinoma. *BMC Cancer*. 2021 Apr 21;21(1):443. doi: 10.1186/s12885-021-08176-x. PMID: 33882892; PMCID: PMC8061072.
- 97 - Orloff MJ. Emergency treatment of bleeding esophageal varices in cirrhosis. *Curr Probl Surg*. 1966 Jul:13-28. doi: 10.1016/s0011-3840(66)80003-5. PMID: 5296199.
- 98 - Piccone VA Jr, LeVein HH. Transumbilical portal decompression. *Surg Forum*. 1966;17:372-4. PMID: 5920968.
- 99 - White JJ, Slapak M, MacLean LD: Extracorporeal portosystemic shunt for portal hypertension. *Surgery* 63: 17, 1968.
- 100 - Rösch J, Hanafee W, Snow H, Barenfus M, Gray R. Transjugular intrahepatic portacaval shunt. An experimental work. *Am J Surg*. 1971 May;121(5):588-92. doi: 10.1016/0002-9610(71)90147-4. PMID: 5105031.

101 - Tripathi D, Redhead D. Transjugular intrahepatic portosystemic stent-shunt: technical factors and new developments. *Eur J Gastroenterol Hepatol*. 2006 Nov;18(11):1127-33. doi: 10.1097/01.meg.0000236871.78280.a7. PMID: 17033430.

102 - Burgener FA, Gutierrez OH. Experimental intrahepatic portocaval shunts created in portal hypertension by balloon angioplasty catheters. *Invest Radiol*. 1988 Jan;23(1):24-9. doi: 10.1097/00004424-198801000-00006. PMID: 2962965.

103 - Palmaz JC, Garcia F, Sibbitt RR, Tio FO, Kopp DT, Schwesinger W, Lancaster JL, Chang P. Expandable intrahepatic portacaval shunt stents in dogs with chronic portal hypertension. *AJR Am J Roentgenol*. 1986 Dec;147(6):1251-4. doi: 10.2214/ajr.147.6.1251. PMID: 3490761.

104 - Maleux G, Nevens F, Wilmer A, Heye S, Verslype C, Thijs M, Wilms G. Early and long-term clinical and radiological follow-up results of expanded-polytetrafluoroethylene-covered stent-grafts for transjugular intrahepatic portosystemic shunt procedures. *Eur Radiol*. 2004 Oct;14(10):1842-50. doi: 10.1007/s00330-004-2359-4. Epub 2004 Jun 25. PMID: 15221261.

105 - Rajesh S, George T, Philips CA, Ahamed R, Kumbar S, Mohan N, Mohanan M, Augustine P. Transjugular intrahepatic portosystemic shunt in cirrhosis: An exhaustive critical update. *World J Gastroenterol*. 2020 Oct 7;26(37):5561-5596. doi: 10.3748/wjg.v26.i37.5561. PMID: 33088154; PMCID: PMC7545393.

106 - Boyer TD, Haskal ZJ; American Association for the Study of Liver Diseases. The Role of Transjugular Intrahepatic Portosystemic Shunt (TIPS) in the Management of Portal Hypertension: update 2009. *Hepatology*. 2010 Jan;51(1):306. doi: 10.1002/hep.23383. PMID: 19902484.

107 - Tripathi D, Stanley AJ, Hayes PC, Travis S, Armstrong MJ, Tsochatzis EA, Rowe IA, Roslund N, Ireland H, Lomax M, Leithead JA, Mehrzad H, Aspinall RJ, McDonagh J, Patch D. Transjugular intrahepatic portosystemic stent-shunt in the management of portal hypertension. *Gut*. 2020 Jul;69(7):1173-1192. doi: 10.1136/gutjnl-2019-320221. Epub 2020 Feb 29. PMID: 32114503; PMCID: PMC7306985.

108 - De Franchis R, Bosch J, Garcia-Tsao G, Reiberger T, Ripoll C; Baveno VII Faculty. Baveno VII - Renewing consensus in portal hypertension. *J Hepatol*. 2022 Apr;76(4):959-974. doi: 10.1016/j.jhep.2021.12.022. Epub 2021 Dec 30. Erratum in: *J Hepatol*. 2022 Apr 14;: PMID: 35120736.

109 - Sonavane AD, Amarapurkar DN, Rathod KR, Punamiya SJ. Long Term Survival of Patients Undergoing TIPS in Budd-Chiari Syndrome. *J Clin Exp Hepatol*. 2019 Jan-Feb;9(1):56-61. doi: 10.1016/j.jceh.2018.02.008. Epub 2018 Mar 1. PMID: 30765940; PMCID: PMC6363956.

110 - Oey RC, de Wit K, Moelker A, Atalik T, van Delden OM, Maleux G, Erler NS, Takkenberg RB, de Man RA, Nevens F, van Buuren HR. Variable efficacy of TIPSS in the management of ectopic variceal bleeding: a multicentre retrospective study. *Aliment Pharmacol Ther*. 2018 Nov;48(9):975-983. doi: 10.1111/apt.14947. Epub 2018 Aug 22. PMID: 30136292; PMCID: PMC6221146.

- 111 - Ditah IC, Al Bawardy BF, Saberi B, Ditah C, Kamath PS. Transjugular intrahepatic portosystemic stent shunt for medically refractory hepatic hydrothorax: A systematic review and cumulative meta-analysis. *World J Hepatol.* 2015 Jul 8;7(13):1797-806. doi: 10.4254/wjh.v7.i13.1797. PMID: 26167253; PMCID: PMC4491909.
- 112 - Vignaux O, Gouya H, Dousset B, Mazuir E, Buffet C, Calmus Y, Legmann P. Refractory chylothorax in hepatic cirrhosis: successful treatment by transjugular intrahepatic portosystemic shunt. *J Thorac Imaging.* 2002 Jul;17(3):233-6. doi: 10.1097/00005382-200207000-00010. PMID: 12082377.
- 113 - De Vries GJ, Ryan BM, de Bièvre M, Driessen A, Stockbrugger RW, Koek GH. Cirrhosis related chylous ascites successfully treated with TIPS. *Eur J Gastroenterol Hepatol.* 2005 Apr;17(4):463-6. doi: 10.1097/00042737-200504000-00013. PMID: 15756102.
- 114 - Song T, Rössle M, He F, Liu F, Guo X, Qi X. Transjugular intrahepatic portosystemic shunt for hepatorenal syndrome: A systematic review and meta-analysis. *Dig Liver Dis.* 2018 Apr;50(4):323-330. doi: 10.1016/j.dld.2018.01.123. Epub 2018 Feb 17. PMID: 29422242.
- 115 - Zhao H, Liu F, Yue Z, Wang L, Fan Z, He F. Clinical efficacy of transjugular intrahepatic portosystemic shunt in the treatment of hepatopulmonary syndrome. *Medicine (Baltimore).* 2017 Dec;96(49):e9080. doi: 10.1097/MD.0000000000009080. PMID: 29245324; PMCID: PMC5728939.
- 116 - Van Ha TG, Hodge J, Funaki B, Lorenz J, Rosenblum J, Straus C, Leef J. Transjugular intrahepatic portosystemic shunt placement in patients with cirrhosis and concomitant portal vein thrombosis. *Cardiovasc Intervent Radiol* 200
- 117 - Fagioli S, Bruno R, Debernardi Venon W, Schepis F, Vizzutti F, Toniutto P, Senzolo M, Caraceni P, Salerno F, Angeli P, Cioni R, Vitale A, Grosso M, De Gasperi A, D'Amico G, Marzano A; AISF TIPS Special Conference. Consensus conference on TIPS management: Techniques, indications, contraindications. *Dig Liver Dis.* 2017 Feb;49(2):121-137. doi: 10.1016/j.dld.2016.10.011. Epub 2016 Oct 29. PMID: 27884494.
- 118 - Saad N, Rude MK, Darcy M, Hanin JB, Wentworth A, Korenblat KM. Older age is associated with increased early mortality after transjugular intrahepatic portosystemic shunt. *Ann Hepatol.* 2016 Mar-Apr;15(2):215-221. doi: 10.5604/16652681.1193716. PMID: 31196403.
- 119 - Lattanzi B, D'Ambrosio D, Merli M. Hepatic Encephalopathy and Sarcopenia: Two Faces of the Same Metabolic Alteration. *J Clin Exp Hepatol.* 2019 Jan-Feb;9(1):125-130. doi: 10.1016/j.jceh.2018.04.007. Epub 2018 May 5. PMID: 30765945; PMCID: PMC6363954.
- 120 - David A, Liberge R, Meyer J, Morla O, Leaute F, Archambeaud I, Gournay J, Trewick D, Frampas E, Perret C, Douane F. Ultrasonographic guidance for portal vein access during transjugular intrahepatic portosystemic shunt (TIPS) placement. *Diagn Interv Imaging.* 2019

Jul-Aug;100(7-8):445-453. doi: 10.1016/j.diii.2019.01.004. Epub 2019 Jan 31. PMID: 30711496.

121 - Preibsch H, Spira D, Thaïss WM, Syha R, Nikolaou K, Ketelsen D, Lauer UM, Horger M. Impact of transjugular intrahepatic portosystemic shunt implantation on liver perfusion measured by volume perfusion CT. *Acta Radiol.* 2017 Oct;58(10):1167-1173. doi: 10.1177/0284185116685922. Epub 2017 Jan 13. PMID: 28084812.

122 - Radeleff B, Sommer CM, Heye T, Lopez-Benitez R, Sauer P, Schmidt J, Kauczor HU, Richter GM. Acute increase in hepatic arterial flow during TIPS identified by intravascular flow measurements. *Cardiovasc Intervent Radiol.* 2009 Jan;32(1):32-7. doi: 10.1007/s00270-008-9435-0. Epub 2008 Oct 2. PMID: 18830743.

123 - Itkin M, Trerotola SO, Stavropoulos SW, Patel A, Mondschein JI, Soulen MC, Tuite CM, Shlansky-Goldberg RD, Faust TW, Reddy KR, Solomon JA, Clark TW. Portal flow and arterioportal shunting after transjugular intrahepatic portosystemic shunt creation. *J Vasc Interv Radiol.* 2006 Jan;17(1):55-62. doi: 10.1097/01.RVI.0000191362.75969.F6. PMID: 16415133.

124 - Strunk H, Marinova M. Transjugular Intrahepatic Portosystemic Shunt (TIPS): Pathophysiologic Basics, Actual Indications and Results with Review of the Literature. *Rofo.* 2018 Aug;190(8):701-711. English, German. doi: 10.1055/a-0628-7347. Epub 2018 Jul 25. PMID: 30045395.

125 - Franco D, Morin J, Szekely AM, Bismuth H. Enhancement of Aflatoxin B1 induced liver carcinogenesis by portal diversion in the rat. *Biomedicine.* 1981 Oct;35(5):162-5. PMID: 6172161.

126 - Weinbren K, Washington SL. Hyperplastic nodules after portacaval anastomosis in rats. *Nature.* 1976 Dec 2;264(5585):440-2. doi: 10.1038/264440a0. PMID: 1004573.

127 - Bañares R, Núñez O, Escudero M, Fernández C, Vaquero J, Beceiro I, Echenagusía A, Clemente G, Santos L. Patients with cirrhosis and bare-stent TIPS may have increased risk of hepatocellular carcinoma. *Hepatology.* 2005 Mar;41(3):566-71. doi: 10.1002/hep.20576. PMID: 15726654.

128 - Bjørneboe M, Andersen JR, Christensen U, Skinhøj P, Jensen OM. Does a portal-systemic shunt increase the risk of primary hepatic carcinoma in cirrhosis of the liver? *Scand J Gastroenterol.* 1985 Jan;20(1):59-64. doi: 10.3109/00365528509089633. PMID: 3992164.

129 - Libbrecht L, Maleux G, Verslype C, Nevens F, Roskams T. Influence of TIPS on development of hepatocellular carcinoma in cirrhosis. *Hepatology.* 2005 Jul;42(1):236; author reply 236-7. doi: 10.1002/hep.20745. PMID: 15892064.

130 - Borentain P, Garcia S, Gregoire E, Vidal V, Ananian P, Ressiot E, Hardwigsen J, Bartoli JM, Moulin G, Botta-Fridlund D, Le Treut YP, Gerolami R. Transjugular intrahepatic porto-systemic shunt is a risk factor for liver dysplasia but not hepatocellular carcinoma: a retrospective study

of explanted livers. *Dig Liver Dis.* 2015 Jan;47(1):57-61. doi: 10.1016/j.dld.2014.09.009. Epub 2014 Oct 11. PMID: 25308609.

131 - De Santis A, Iegri C, Kondili L, Riggio O, Salvatori FM, Catalano C, Di Martino M, Bassanelli C, Lupo M, Lucatelli P, Attili AF. Hepatocellular carcinoma in cirrhotic patients with transjugular intrahepatic portosystemic shunt: a retrospective case-control study. *Dig Liver Dis.* 2014 Aug;46(8):726-30. doi: 10.1016/j.dld.2014.04.009. Epub 2014 Jun 2. PMID: 24893685.

132 - Chen B, Pang L, Chen HB, Wu DB, Wang YH, Chen EQ. TIPS Is Not Associated with a Higher Risk of Developing HCC in Cirrhotic Patients: A Systematic Review and Meta-analysis. *J Clin Transl Hepatol.* 2019 Sep 28;7(3):232-237. doi: 10.14218/JCTH.2019.00007. Epub 2019 Jun 14. PMID: 31608215; PMCID: PMC6783677.

133 - Hornback NB, Shupe R, Shidnia H, Joe BT, Sayoc E, George R, Marshall C. Radiation and microwave therapy in the treatment of advanced cancer. *Radiology.* 1979 Feb;130(2):459-64. doi: 10.1148/130.2.459. PMID: 760164.

134 - Seki T, Kunieda K, Sato M, et al. Local treatment for large hepatocellular carcinoma: combination therapy with percutaneous microwave coagulation therapy and percutaneous ethanol injection therapy. (In Japanese.) *Acta Hepatol Jpn* 1992;33:466-472

135 - Murakami R, Yoshimatsu S, Yamashita Y, Matsukawa T, Takahashi M, Sagara K. Treatment of hepatocellular carcinoma: value of percutaneous microwave coagulation. *AJR Am J Roentgenol.* 1995 May;164(5):1159-64. doi: 10.2214/ajr.164.5.7717224. PMID: 7717224.

136 - McKenzie S. Stereotaxic radiofrequency coagulation: a treatment for trigeminal neuralgia. *J Neurosurg Nurs.* 1972 Jul;4(1):75-81. doi: 10.1097/01376517-197207000-00010. PMID: 4557389.

137 - McGahan JP, Browning PD, Brock JM, Tesluk H. Hepatic ablation using radiofrequency electrocautery. *Invest Radiol.* 1990 Mar;25(3):267-70. doi: 10.1097/00004424-199003000-00011. PMID: 2185179.

138 - Rossi S, Di Stasi M, Buscarini E, Cavanna L, Quaretti P, Squassante E, Garbagnati F, Buscarini L. Percutaneous radiofrequency interstitial thermal ablation in the treatment of small hepatocellular carcinoma. *Cancer J Sci Am.* 1995 May-Jun;1(1):73-81. PMID: 9166457.

139 - Izzo F, Granata V, Grassi R, Fusco R, Palaia R, Delrio P, Carrafiello G, Azoulay D, Petrillo A, Curley SA. Radiofrequency Ablation and Microwave Ablation in Liver Tumors: An Update. *Oncologist.* 2019 Oct;24(10):e990-e1005. doi: 10.1634/theoncologist.2018-0337. Epub 2019 Jun 19. PMID: 31217342; PMCID: PMC6795153.

140 - Crocetti L, de Baere T, Lencioni R. Quality improvement guidelines for radiofrequency ablation of liver tumours. *Cardiovasc Intervent Radiol.* 2010 Feb;33(1):11-7. doi: 10.1007/s00270-009-9736-y. PMID: 19924474; PMCID: PMC2816824.

- 141 - Roemer RB. The local tissue cooling coefficient: a unified approach to thermal washout and steady-state 'perfusion' calculations. *Int J Hyperthermia*. 1990 Mar-Apr;6(2):421-30. doi: 10.3109/02656739009141148. PMID: 2182747.
- 142 - Lemons DE, Chien S, Crawshaw LI, Weinbaum S, Jiji LM. Significance of vessel size and type in vascular heat transfer. *Am J Physiol*. 1987 Jul;253(1 Pt 2):R128-35. doi: 10.1152/ajpregu.1987.253.1.R128. PMID: 3605377.
- 143 - Levin W, Sherar MD, Cooper B, Hill RP, Hunt JW, Liu FF. Effect of vascular occlusion on tumour temperatures during superficial hyperthermia. *Int J Hyperthermia*. 1994 Jul-Aug;10(4):495-505. doi: 10.3109/02656739409009353. PMID: 7963806.
- 144 - Kolios MC, Sherar MD, Hunt JW. Large blood vessel cooling in heated tissues: a numerical study. *Phys Med Biol*. 1995 Apr;40(4):477-94. doi: 10.1088/0031-9155/40/4/001. PMID: 7610110.
- 145 - Goldberg SN, Hahn PF, Halpern EF, Fogle RM, Gazelle GS. Radio-frequency tissue ablation: effect of pharmacologic modulation of blood flow on coagulation diameter. *Radiology*. 1998 Dec;209(3):761-7. doi: 10.1148/radiology.209.3.9844671. PMID: 9844671.
- 146 - Rossi S, Garbagnati F, De Francesco I, Accocella F, Leonardi L, Quaretti P, Zangrandi A, Paties C, Lencioni R. Relationship between the shape and size of radiofrequency induced thermal lesions and hepatic vascularization. *Tumori*. 1999 Mar-Apr;85(2):128-32. PMID: 10363079.
- 147 - Patterson EJ, Scudamore CH, Owen DA, Nagy AG, Buczkowski AK. Radiofrequency ablation of porcine liver in vivo: effects of blood flow and treatment time on lesion size. *Ann Surg*. 1998 Apr;227(4):559-65. doi: 10.1097/00000658-199804000-00018. PMID: 9563546; PMCID: PMC1191313.
- 148 - Goldberg SN, Hahn PF, Tanabe KK, Mueller PR, Schima W, Athanasoulis CA, Compton CC, Solbiati L, Gazelle GS. Percutaneous radiofrequency tissue ablation: does perfusion-mediated tissue cooling limit coagulation necrosis? *J Vasc Interv Radiol*. 1998 Jan-Feb;9(1 Pt 1):101-11. doi: 10.1016/s1051-0443(98)70491-9. PMID: 9468403.
- 149 - Lu DS, Raman SS, Vodopich DJ, Wang M, Sayre J, Lassman C. Effect of vessel size on creation of hepatic radiofrequency lesions in pigs: assessment of the "heat sink" effect. *AJR Am J Roentgenol*. 2002 Jan;178(1):47-51. doi: 10.2214/ajr.178.1.1780047. PMID: 11756085.
- 150 - Cartier V, Boursier J, Lebigot J, Oberti F, Fouchard-Hubert I, Aubé C. Radiofrequency ablation of hepatocellular carcinoma: Mono or multipolar? *J Gastroenterol Hepatol*. 2016 Mar;31(3):654-60. doi: 10.1111/jgh.13179. PMID: 26414644.
- 151 - Chen CK, Chou HP, Sheu MH. Image-guided lung tumor ablation: principle, technique, and current status. *J Chin Med Assoc*. 2013 Jun;76(6):303-11. doi: 10.1016/j.jcma.2013.03.004. Epub 2013 Apr 20. PMID: 23608075.

152 - Brace CL. Radiofrequency and microwave ablation of the liver, lung, kidney, and bone: what are the differences? *Curr Probl Diagn Radiol*. 2009 May-Jun;38(3):135-43. doi: 10.1067/j.cpradiol.2007.10.001. PMID: 19298912; PMCID: PMC2941203.

153 - Bouda D, Barrau V, Raynaud L, Dioguardi Burgio M, Paulatto L, Roche V, Sibert A, Moussa N, Vilgrain V, Ronot M. Factors Associated with Tumor Progression After Percutaneous Ablation of Hepatocellular Carcinoma: Comparison Between Monopolar Radiofrequency and Microwaves. Results of a Propensity Score Matching Analysis. *Cardiovasc Intervent Radiol*. 2020 Nov;43(11):1608-1618. doi: 10.1007/s00270-020-02549-8. Epub 2020 Jun 12. PMID: 32533309.

154 - Spiliotis AE, Gäbelein G, Holländer S, Scherber PR, Glanemann M, Patel B. Microwave ablation compared with radiofrequency ablation for the treatment of liver cancer: a systematic review and meta-analysis. *Radiol Oncol*. 2021 Jun 25;55(3):247-258. doi: 10.2478/raon-2021-0030. PMID: 34167181; PMCID: PMC8366737.

155 - Gupta P, Maralakunte M, Kumar-M P, Chandel K, Chaluvashetty SB, Bhujade H, Kalra N, Sandhu MS. Overall survival and local recurrence following RFA, MWA, and cryoablation of very early and early HCC: a systematic review and Bayesian network meta-analysis. *Eur Radiol*. 2021 Jul;31(7):5400-5408. doi: 10.1007/s00330-020-07610-1. Epub 2021 Jan 13. PMID: 33439319.

156 - Mulier S, Ni Y, Jamart J, Ruers T, Marchal G, Michel L. Local recurrence after hepatic radiofrequency coagulation: multivariate meta-analysis and review of contributing factors. *Ann Surg*. 2005 Aug;242(2):158-71. doi: 10.1097/01.sla.0000171032.99149.fe. PMID: 16041205; PMCID: PMC1357720.

157 - Vietti Violi N, Duran R, Guiu B, Cercueil JP, Aubé C, Digklia A, Pache I, Deltenre P, Knebel JF, Denys A. Efficacy of microwave ablation versus radiofrequency ablation for the treatment of hepatocellular carcinoma in patients with chronic liver disease: a randomised controlled phase 2 trial. *Lancet Gastroenterol Hepatol*. 2018 May;3(5):317-325. doi: 10.1016/S2468-1253(18)30029-3. Epub 2018 Mar 2. PMID: 29503247.

158 - Thamtorawat S, Hicks RM, Yu J, Siripongsakun S, Lin WC, Raman SS, McWilliams JP, Douek M, Bahrami S, Lu DS. Preliminary Outcome of Microwave Ablation of Hepatocellular Carcinoma: Breaking the 3-cm Barrier? *J Vasc Interv Radiol*. 2016 May;27(5):623-30. doi: 10.1016/j.jvir.2016.01.011. Epub 2016 Mar 21. PMID: 27013403.

159 - Guiu B. MWA Versus RFA in HCC: Superior? Equivalent? Will We Ever Know? *Cardiovasc Intervent Radiol*. 2020 Nov;43(11):1619-1620. doi: 10.1007/s00270-020-02635-x. Epub 2020 Sep 9. PMID: 32909065.

160 - Xia Y, Li J, Liu G, Wang K, Qian G, Lu Z, Yang T, Yan Z, Lei Z, Si A, Wan X, Zhang H, Gao C, Cheng Z, Pawlik TM, Wang H, Lau WY, Wu M, Shen F. Long-term Effects of Repeat Hepatectomy vs Percutaneous Radiofrequency Ablation Among Patients With Recurrent Hepatocellular Carcinoma: A Randomized Clinical Trial. *JAMA Oncol*. 2020 Feb 1;6(2):255-263.

doi: 10.1001/jamaoncol.2019.4477. Erratum in: JAMA Oncol. 2020 Jan 9;; PMID: 31774468; PMCID: PMC6902111.

161 - Wang Z, Liu M, Zhang DZ, Wu SS, Hong ZX, He GB, Yang H, Xiang BD, Li X, Jiang TA, Li K, Tang Z, Huang F, Lu M, Chen JA, Lin YC, Lu X, Wu YQ, Zhang XW, Zhang YF, Cheng C, Ye HL, Wang LT, Zhong HG, Zhong JH, Wang L, Chen M, Liang FF, Chen Y, Xu YS, Yu XL, Cheng ZG, Liu FY, Han ZY, Tang WZ, Yu J, Liang P. Microwave ablation versus laparoscopic resection as first-line therapy for solitary 3-5-cm HCC. *Hepatology*. 2022 Jul;76(1):66-77. doi: 10.1002/hep.32323. Epub 2022 Jan 28. PMID: 35007334.

162 - Conticchio M, Inchingolo R, Delvecchio A, Laera L, Ratti F, Gelli M, Anelli F, Laurent A, Vitali G, Magistri P, Assirati G, Felli E, Wakabayashi T, Pessaux P, Piardi T, di Benedetto F, de'Angelis N, Briceño J, Rampoldi A, Adam R, Cherqui D, Aldrighetti LA, Memeo R. Radiofrequency ablation vs surgical resection in elderly patients with hepatocellular carcinoma in Milan criteria. *World J Gastroenterol*. 2021 May 14;27(18):2205-2218. doi: 10.3748/wjg.v27.i18.2205. PMID: 34025074; PMCID: PMC8117730.

163 - Xu XL, Liu XD, Liang M, Luo BM. Radiofrequency Ablation versus Hepatic Resection for Small Hepatocellular Carcinoma: Systematic Review of Randomized Controlled Trials with Meta-Analysis and Trial Sequential Analysis. *Radiology*. 2018 May;287(2):461-472. doi: 10.1148/radiol.2017162756. Epub 2017 Nov 13. PMID: 29135366.

164 - Fang Y, Chen W, Liang X, Li D, Lou H, Chen R, Wang K, Pan H. Comparison of long-term effectiveness and complications of radiofrequency ablation with hepatectomy for small hepatocellular carcinoma. *J Gastroenterol Hepatol*. 2014 Jan;29(1):193-200. doi: 10.1111/jgh.12441. PMID: 24224779.

165 - Peng ZW, Lin XJ, Zhang YJ, Liang HH, Guo RP, Shi M, Chen MS. Radiofrequency ablation versus hepatic resection for the treatment of hepatocellular carcinomas 2 cm or smaller: a retrospective comparative study. *Radiology*. 2012 Mar;262(3):1022-33. doi: 10.1148/radiol.11110817. PMID: 22357902.

166 - Livraghi T, Goldberg SN, Lazzaroni S, Meloni F, Ierace T, Solbiati L, Gazelle GS. Hepatocellular carcinoma: radio-frequency ablation of medium and large lesions. *Radiology*. 2000 Mar;214(3):761-8. doi: 10.1148/radiology.214.3.r00mr02761. PMID: 10715043.

167 - Jiang C, Cheng G, Liao M, Huang J. Individual or combined transcatheter arterial chemoembolization and radiofrequency ablation for hepatocellular carcinoma: a time-to-event meta-analysis. *World J Surg Oncol*. 2021 Mar 19;19(1):81. doi: 10.1186/s12957-021-02188-4. PMID: 33741001; PMCID: PMC7980330.

168 - Kim W, Cho SK, Shin SW, Hyun D, Lee MW, Rhim H. Combination therapy of transarterial chemoembolization (TACE) and radiofrequency ablation (RFA) for small hepatocellular carcinoma: comparison with TACE or RFA monotherapy. *Abdom Radiol (NY)*. 2019 Jun;44(6):2283-2292. doi: 10.1007/s00261-019-01952-1. PMID: 30806742.

169 - Morimoto M, Numata K, Kondou M, Nozaki A, Morita S, Tanaka K. Midterm outcomes in patients with intermediate-sized hepatocellular carcinoma: a randomized controlled trial for determining the efficacy of radiofrequency ablation combined with transcatheter arterial chemoembolization. *Cancer*. 2010 Dec 1;116(23):5452-60. doi: 10.1002/cncr.25314. Epub 2010 Jul 29. PMID: 20672352.

170 - Yamakado K, Nakatsuka A, Ohmori S, Shiraki K, Nakano T, Ikoma J, Adachi Y, Takeda K. Radiofrequency ablation combined with chemoembolization in hepatocellular carcinoma: treatment response based on tumor size and morphology. *J Vasc Interv Radiol*. 2002 Dec;13(12):1225-32. doi: 10.1016/s1051-0443(07)61969-1. PMID: 12471186.

171 - Veltri A, Moretto P, Doriguzzi A, Pagano E, Carrara G, Gandini G. Radiofrequency thermal ablation (RFA) after transarterial chemoembolization (TACE) as a combined therapy for unresectable non-early hepatocellular carcinoma (HCC). *Eur Radiol*. 2006 Mar;16(3):661-9. doi: 10.1007/s00330-005-0029-9. Epub 2005 Oct 14. PMID: 16228211.

172 - Liu W, Xu H, Ying X, Zhang D, Lai L, Wang L, Tu J, Ji J. Radiofrequency Ablation (RFA) Combined with Transcatheter Arterial Chemoembolization (TACE) for Patients with Medium-to-Large Hepatocellular Carcinoma: A Retrospective Analysis of Long-Term Outcome. *Med Sci Monit*. 2020 Jul 15;26:e923263. doi: 10.12659/MSM.923263. PMID: 32667906; PMCID: PMC7382301.

173 - Duan F, Bai YH, Cui L, Li XH, Yan JY, Wang MQ. Simultaneous transarterial chemoembolization and radiofrequency ablation for large hepatocellular carcinoma. *World J Gastrointest Oncol*. 2020 Jan 15;12(1):92-100. doi: 10.4251/wjgo.v12.i1.92. PMID: 31966917; PMCID: PMC6960077.

174 - Younossi ZM. Non-alcoholic fatty liver disease - A global public health perspective. *J Hepatol*. 2019 Mar;70(3):531-544. doi: 10.1016/j.jhep.2018.10.033. Epub 2018 Nov 9. PMID: 30414863.

175 - Bray, F., Ferlay, J., Soerjomataram, I., Siegel, R.L., Torre, L.A. and Jemal, A. (2018), Global cancer statistics 2018: GLOBOCAN estimates of incidence and mortality worldwide for 36 cancers in 185 countries. *CA: A Cancer Journal for Clinicians*, 68: 394-424. <https://doi.org/10.3322/caac.21492>

176 - Thian YL, Low AS, Chow PK, Ooi LL, Chung AY, Low SC, Xie W, Thng CH. Atypical enhancement pattern of hepatocellular carcinoma with portal vein thrombosis on multiphasic CT. *Ann Acad Med Singap*. 2011 Oct;40(10):454-9. PMID: 22206054.

177 - Wong K, Ozeki K, Kwong A, Patel BN, Kwo P. The effects of a transjugular intrahepatic portosystemic shunt on the diagnosis of hepatocellular cancer. *PLoS One*. 2018 Dec 28;13(12):e0208233. doi: 10.1371/journal.pone.0208233. PMID: 30592722; PMCID: PMC6310280.

178 - Krumeich LN, Mancinelli J, Cucchiara A, Eddinger K, Aufhauser D Jr, Goldberg DW, Siegelman ES, Rosen M, Reddy KR, Hoteit M, Furth EE, Olthoff KM, Shaked A, Levine M, Abt P.

Occult Hepatocellular Carcinoma Associated With Transjugular Intrahepatic Portosystemic Shunts in Liver Transplant Recipients. *Liver Transpl.* 2021 Sep;27(9):1248-1261. doi: 10.1002/lt.26073. Epub 2021 Jul 21. PMID: 33853207; PMCID: PMC8429178.

179 - Umar NK, Badshah MB, Sandrasegaran K, Ghabril M, Agarwal S, Tann M, Lacerda M, Kwo PY. The Presence of Portal Vein Thrombosis Alters the Classic Enhancement Associated with Diagnosis of Hepatocellular Carcinoma. *Dig Dis Sci.* 2015 Jul;60(7):2196-200. doi: 10.1007/s10620-015-3587-y. Epub 2015 Mar 17. PMID: 25777258.

180 - Kang JW, Kim JH, Ko GY, Gwon DI, Yoon HK, Sung KB. Transarterial chemoembolization for hepatocellular carcinoma after transjugular intrahepatic portosystemic shunt. *Acta Radiol.* 2012 Jun 1;53(5):545-50. doi: 10.1258/ar.2012.110476. Epub 2012 Apr 30. PMID: 22547388.

181 - Knüppel E, Bettinger D, Euringer W, Thimme R, Roessle M, Spangenberg HC, Schultheiß M. Influence of the transjugular intrahepatic portosystemic stent on firstline treatment of hepatocellular carcinoma. *Hepatology.* 2013 Dec;58(6):2211-2. doi: 10.1002/hep.26406. Epub 2013 Oct 21. PMID: 23519917.

182 - Qiu B, Zhao MF, Yue ZD, Zhao HW, Wang L, Fan ZH, He FL, Dai S, Yao JN, Liu FQ. Combined transjugular intrahepatic portosystemic shunt and other interventions for hepatocellular carcinoma with portal hypertension. *World J Gastroenterol.* 2015 Nov 21;21(43):12439-47. doi: 10.3748/wjg.v21.i43.12439. PMID: 26604651; PMCID: PMC4649127.

183 - Padia SA, Chewning RH, Kogut MJ, Ingraham CR, Johnson GE, Bhattacharya R, Kwan SW, Monsky WL, Vaidya S, Hippe DS, Valji K. Outcomes of Locoregional Tumor Therapy for Patients with Hepatocellular Carcinoma and Transjugular Intrahepatic Portosystemic Shunts. *Cardiovasc Intervent Radiol.* 2015 Aug;38(4):913-21. doi: 10.1007/s00270-014-1009-8. Epub 2014 Nov 7. PMID: 25373795.

184 - Georgiades CS, Hong K, D'Angelo M, Geschwind JF. Safety and efficacy of transarterial chemoembolization in patients with unresectable hepatocellular carcinoma and portal vein thrombosis. *J Vasc Interv Radiol.* 2005 Dec;16(12):1653-9. doi: 10.1097/01.RVI.0000182185.47500.7A. PMID: 16371532.

185 - Kohi MP, Fidelman N, Naeger DM, LaBerge JM, Gordon RL, Kerlan RK Jr. Hepatotoxicity after transarterial chemoembolization and transjugular intrahepatic portosystemic shunt: do two rights make a wrong? *J Vasc Interv Radiol.* 2013 Jan;24(1):68-73. doi: 10.1016/j.jvir.2012.08.032. Epub 2012 Nov 22. PMID: 23176968.

186 - Kuo YC, Kohi MP, Naeger DM, Tong RT, Kolli KP, Taylor AG, Laberge JM, Kerlan RK Jr, Fidelman N. Efficacy of TACE in TIPS patients: comparison of treatment response to chemoembolization for hepatocellular carcinoma in patients with and without a transjugular intrahepatic portosystemic shunt. *Cardiovasc Intervent Radiol.* 2013 Oct;36(5):1336-43. doi: 10.1007/s00270-013-0698-8. Epub 2013 Jul 18. PMID: 23864021; PMCID: PMC3870189.

187 - Niessen C, Jung EM, Wohlgemuth WA, Trabold B, Haimerl M, Schreyer A, Stroszczynski C, Wiggermann P. Irreversible electroporation of a hepatocellular carcinoma lesion adjacent

to a transjugular intrahepatic portosystemic shunt stent graft. *Korean J Radiol.* 2013 Sep-Oct;14(5):797-800. doi: 10.3348/kjr.2013.14.5.797. Epub 2013 Aug 30. PMID: 24043975; PMCID: PMC3772261.

188 - Pua U, Punamiya S. Transjugular intrahepatic portosystemic shunt occlusion via modified pringle maneuver for radiofrequency ablation of nearby tumor. *J Vasc Interv Radiol.* 2012 Apr;23(4):563-5. doi: 10.1016/j.jvir.2011.12.505. PMID: 22464718.

189 - Park JK, Al-Tariq QZ, Zaw TM, Raman SS, Lu DS. Radiofrequency Ablation for the Treatment of Hepatocellular Carcinoma in Patients with Transjugular Intrahepatic Portosystemic Shunts. *Cardiovasc Intervent Radiol.* 2015 Oct;38(5):1211-7. doi: 10.1007/s00270-015-1050-2. Epub 2015 Feb 12. PMID: 25670215.

190 - Bengtsson B, Widman L, Wahlin S, Stål P, Björkström NK, Hagström H. The risk of hepatocellular carcinoma in cirrhosis differs by etiology, age and sex: A Swedish nationwide population-based cohort study. *United European Gastroenterol J.* 2022 Jun;10(5):465-476. doi: 10.1002/ueg2.12238. Epub 2022 May 1. PMID: 35491484; PMCID: PMC9189467.

191 - Fattovich, G., Stroffolini, T., Zagni, I., & Donato, F. (2004). Hepatocellular carcinoma in cirrhosis: Incidence and risk factors. *Gastroenterology*, 127(5), S35–S50. doi:10.1053/j.gastro.2004.09.014

192 - Wang C, Wang X, Gong G, Ben Q, Qiu W, Chen Y, Li G, Wang L. Increased risk of hepatocellular carcinoma in patients with diabetes mellitus: a systematic review and meta-analysis of cohort studies. *Int J Cancer.* 2012 Apr 1;130(7):1639-48. doi: 10.1002/ijc.26165. Epub 2011 Jul 28. PMID: 21544812.

193 - Marot A, Henrion J, Knebel JF, Moreno C, Deltenre P. Alcoholic liver disease confers a worse prognosis than HCV infection and non-alcoholic fatty liver disease among patients with cirrhosis: An observational study. *PLoS One.* 2017 Oct 27;12(10):e0186715. doi: 10.1371/journal.pone.0186715. PMID: 29077714; PMCID: PMC5659599.

194 - Eyraud D, Granger B, Ionescu C, Fratéa S, Darnat S, Vaillant JC, Siksik JM, Hannoun L, Coriat P. Thrombocytopenia, splenomegaly, and portal blood flow in patients who have undergone liver transplantation for cirrhosis. *Liver Transpl.* 2012 Mar;18(3):340-6. doi: 10.1002/lt.22456. PMID: 22006447.

195 - Matsuura T, Hayashida M, Saeki I, Taguchi T. The risk factors of persistent thrombocytopenia and splenomegaly after liver transplantation. *Pediatr Surg Int.* 2010 Oct;26(10):1007-10. doi: 10.1007/s00383-010-2660-z. PMID: 20652708.

196 - Nam NH, Taura K, Yao S, Kaido T, Uemoto Y, Kimura Y, Anazawa T, Fukumitsu K, Ito T, Yagi S, Kamo N, Hata K, Uemoto S. Pretransplantation splenomegaly frequently persists after liver transplantation and can manifest as hypersplenism and graft fibrosis - a retrospective study. *Transpl Int.* 2020 Dec;33(12):1807-1820. doi: 10.1111/tri.13761. Epub 2020 Nov 9. PMID: 33166011.

197 - Miraglia R, Maruzzelli L, Di Piazza A, Mamone G, Caruso S, Gentile G, Tuzzolino F, Florida G, Petridis I, Volpes R, Luca A. Transjugular Intrahepatic Portosystemic Shunt Using the New Gore Viatorr Controlled Expansion Endoprosthesis: Prospective, Single-Center, Preliminary Experience. *Cardiovasc Intervent Radiol*. 2019 Jan;42(1):78-86. doi: 10.1007/s00270-018-2040-y. Epub 2018 Aug 2. PMID: 30073477.

198 - Boike JR, Thornburg BG, Asrani SK, Fallon MB, Fortune BE, Izzy MJ, Verna EC, Abraldes JG, Allegretti AS, Bajaj JS, Biggins SW, Darcy MD, Farr MA, Farsad K, Garcia-Tsao G, Hall SA, Jadowiec CC, Krowka MJ, Laberge J, Lee EW, Mulligan DC, Nadim MK, Northup PG, Salem R, Shatzel JJ, Shaw CJ, Simonetto DA, Susman J, Kolli KP, VanWagner LB; Advancing Liver Therapeutic Approaches (ALTA) Consortium. North American Practice-Based Recommendations for Transjugular Intrahepatic Portosystemic Shunts in Portal Hypertension. *Clin Gastroenterol Hepatol*. 2022 Aug;20(8):1636-1662.e36. doi: 10.1016/j.cgh.2021.07.018. Epub 2021 Jul 15. PMID: 34274511; PMCID: PMC8760361.

199 - Schullian P, Johnston E, Laimer G, Putzer D, Eberle G, Amann A, Effenberger M, Maglione M, Freund MC, Loizides A, Bale R. Frequency and risk factors for major complications after stereotactic radiofrequency ablation of liver tumors in 1235 ablation sessions: a 15-year experience. *Eur Radiol*. 2021 May;31(5):3042-3052. doi: 10.1007/s00330-020-07409-0. Epub 2020 Oct 30. PMID: 33125554; PMCID: PMC8043912.

200 - Lahat E, Eshkenazy R, Zendel A, Zakai BB, Maor M, Dreznik Y, Ariche A. Complications after percutaneous ablation of liver tumors: a systematic review. *Hepatobiliary Surg Nutr*. 2014 Oct;3(5):317-23. doi: 10.3978/j.issn.2304-3881.2014.09.07. PMID: 25392844; PMCID: PMC4207846.

201 - De Baère T, Risse O, Kuoch V, Dromain C, Sengel C, Smayra T, Gamal El Din M, Letoublon C, Elias D. Adverse events during radiofrequency treatment of 582 hepatic tumors. *AJR Am J Roentgenol*. 2003 Sep;181(3):695-700. doi: 10.2214/ajr.181.3.1810695. PMID: 12933462.

202 - Xu XL, Liu XD, Liang M, Luo BM. Radiofrequency Ablation versus Hepatic Resection for Small Hepatocellular Carcinoma: Systematic Review of Randomized Controlled Trials with Meta-Analysis and Trial Sequential Analysis. *Radiology*. 2018 May;287(2):461-472. doi: 10.1148/radiol.2017162756. Epub 2017 Nov 13. PMID: 29135366.

203 - Kim JW, Shin JH, Kim PN, Shin YM, Won HJ, Ko GY, Yoon HK. Embolization for Bleeding after Hepatic Radiofrequency Ablation. *J Vasc Interv Radiol*. 2017 Mar;28(3):356-365.e2. doi: 10.1016/j.jvir.2016.09.031. Epub 2016 Dec 21. PMID: 28012690.

204 - Song KD, Lee MW, Rhim H, Kang TW. Hemostasis using re-radiofrequency ablation for hepatic tract bleeding after ultrasound-guided percutaneous radiofrequency ablation of hepatic tumors. *Br J Radiol*. 2021 Dec;94(1128):20210353. doi: 10.1259/bjr.20210353. Epub 2021 Sep 19. PMID: 34538063; PMCID: PMC8631032.

205 - Tateishi R, Shiina S, Teratani T, Obi S, Sato S, Koike Y, Fujishima T, Yoshida H, Kawabe T, Omata M. Percutaneous radiofrequency ablation for hepatocellular carcinoma. An analysis of 1000 cases. *Cancer*. 2005 Mar 15;103(6):1201-9. doi: 10.1002/cncr.20892. PMID: 15690326

- 206 - Goto E, Tateishi R, Shiina S, Masuzaki R, Enooku K, Sato T, Ohki T, Kondo Y, Goto T, Yoshida H, Omata M. Hemorrhagic complications of percutaneous radiofrequency ablation for liver tumors. *J Clin Gastroenterol*. 2010 May-Jun;44(5):374-80. doi: 10.1097/MCG.0b013e3181b7ed76. PMID: 19809357.
- 207 - Kasugai H, Osaki Y, Oka H, Kudo M, Seki T; Osaka Liver Cancer Study Group. Severe complications of radiofrequency ablation therapy for hepatocellular carcinoma: an analysis of 3,891 ablations in 2,614 patients. *Oncology*. 2007;72 Suppl 1:72-5. doi: 10.1159/000111710. Epub 2007 Dec 13. PMID: 18087185.
- 208 - Livraghi T, Meloni F, Solbiati L, Zanus G; Collaborative Italian Group using AMICA system. Complications of microwave ablation for liver tumors: results of a multicenter study. *Cardiovasc Intervent Radiol*. 2012 Aug;35(4):868-74. doi: 10.1007/s00270-011-0241-8. Epub 2011 Aug 11. PMID: 21833809.
- 209 - Liang P, Wang Y, Yu X, Dong B. Malignant liver tumors: treatment with percutaneous microwave ablation--complications among cohort of 1136 patients. *Radiology*. 2009 Jun;251(3):933-40. doi: 10.1148/radiol.2513081740. Epub 2009 Mar 20. PMID: 19304921.
- 210 - Fang C, Cortis K, Yusuf GT, Gregory S, Lewis D, Kane P, Peddu P. Complications from percutaneous microwave ablation of liver tumours: a pictorial review. *Br J Radiol*. 2019 Jul;92(1099):20180864. doi: 10.1259/bjr.20180864. Epub 2019 May 13. PMID: 30845823; PMCID: PMC6636263.
- 211 - Schullian P, Johnston E, Laimer G, Putzer D, Eberle G, Amann A, Effenberger M, Maglione M, Freund MC, Loizides A, Bale R. Frequency and risk factors for major complications after stereotactic radiofrequency ablation of liver tumors in 1235 ablation sessions: a 15-year experience. *Eur Radiol*. 2021 May;31(5):3042-3052. doi: 10.1007/s00330-020-07409-0. Epub 2020 Oct 30. PMID: 33125554; PMCID: PMC8043912.
- 212 - Yu Q, Liu C, Navuluri R, Ahmed O. Percutaneous microwave ablation versus radiofrequency ablation of hepatocellular carcinoma: a meta-analysis of randomized controlled trials. *Abdom Radiol (NY)*. 2021 Sep;46(9):4467-4475. doi: 10.1007/s00261-021-03080-1. Epub 2021 Apr 18. PMID: 33870454.
- 213 - Choi D, Lim HK, Kim MJ, Kim SJ, Kim SH, Lee WJ, Lim JH, Paik SW, Yoo BC, Choi MS, Kim S. Liver abscess after percutaneous radiofrequency ablation for hepatocellular carcinomas: frequency and risk factors. *AJR Am J Roentgenol*. 2005 Jun;184(6):1860-7. doi: 10.2214/ajr.184.6.01841860. PMID: 15908543.
- 214 - Akahane M, Koga H, Kato N, Yamada H, Uozumi K, Tateishi R, Teratani T, Shiina S, Ohtomo K. Complications of percutaneous radiofrequency ablation for hepato-cellular carcinoma: imaging spectrum and management. *Radiographics*. 2005 Oct;25 Suppl 1:S57-68. doi: 10.1148/rg.25si055505. PMID: 16227497.

215 - Tateishi R, Shiina S, Teratani T, Obi S, Sato S, Koike Y, Fujishima T, Yoshida H, Kawabe T, Omata M. Percutaneous radiofrequency ablation for hepatocellular carcinoma. An analysis of 1000 cases. *Cancer*. 2005 Mar 15;103(6):1201-9. doi: 10.1002/cncr.20892. PMID: 15690326.

216 - Chang IS, Rhim H, Kim SH, Kim YS, Choi D, Park Y, Lim HK. Biloma formation after radiofrequency ablation of hepatocellular carcinoma: incidence, imaging features, and clinical significance. *AJR Am J Roentgenol*. 2010 Nov;195(5):1131-6. doi: 10.2214/AJR.09.3946. Erratum in: *AJR Am J Roentgenol*. 2010 Dec;195(6):1292. PMID: 20966318.

217 - Su XF, Li N, Chen XF, Zhang L, Yan M. Incidence and Risk Factors for Liver Abscess After Thermal Ablation of Liver Neoplasm. *Hepat Mon*. 2016 May 23;16(7):e34588. doi: 10.5812/hepatmon.34588. PMID: 27642345; PMCID: PMC5018304.

218 - De Muzio F, Cutolo C, Dell'Aversana F, Grassi F, Ravo L, Ferrante M, Danti G, Flammia F, Simonetti I, Palumbo P, Bruno F, Pierpaoli L, Fusco R, Giovagnoni A, Miele V, Barile A, Granata V. Complications after Thermal Ablation of Hepatocellular Carcinoma and Liver Metastases: Imaging Findings. *Diagnostics (Basel)*. 2022 May 5;12(5):1151. doi: 10.3390/diagnostics12051151. PMID: 35626306; PMCID: PMC9139664.

219 - Lee DH, Kim JW, Lee JM, Kim JM, Lee MW, Rhim H, Hur YH, Suh KS. Laparoscopic Liver Resection versus Percutaneous Radiofrequency Ablation for Small Single Nodular Hepatocellular Carcinoma: Comparison of Treatment Outcomes. *Liver Cancer*. 2021 Feb;10(1):25-37. doi: 10.1159/000510909. Epub 2021 Jan 14. PMID: 33708637; PMCID: PMC7923879.

220 - Lee HW, Lee JM, Yoon JH, Kim YJ, Park JW, Park SJ, Kim SH, Yi NJ, Suh KS. A prospective randomized study comparing radiofrequency ablation and hepatic resection for hepatocellular carcinoma. *Ann Surg Treat Res*. 2018 Feb;94(2):74-82. doi: 10.4174/astr.2018.94.2.74. Epub 2018 Jan 30. PMID: 29441336; PMCID: PMC5801331.

221 - Huang : Huang J, Yan L, Cheng Z, Wu H, Du L, Wang J, Xu Y, Zeng Y. A randomized trial comparing radiofrequency ablation and surgical resection for HCC conforming to the Milan criteria. *Ann Surg*. 2010 Dec;252(6):903-12. doi: 10.1097/SLA.0b013e3181efc656. PMID: 21107100.

222 - Park EK, Kim HJ, Kim CY, Hur YH, Koh YS, Kim JC, Kim HJ, Kim JW, Cho CK. A comparison between surgical resection and radiofrequency ablation in the treatment of hepatocellular carcinoma. *Ann Surg Treat Res*. 2014 Aug;87(2):72-80. doi: 10.4174/astr.2014.87.2.72. Epub 2014 Jul 29. PMID: 25114886; PMCID: PMC4127905.

223 - Yu Q, Liu C, Navuluri R, Ahmed O. Percutaneous microwave ablation versus radiofrequency ablation of hepatocellular carcinoma: a meta-analysis of randomized controlled trials. *Abdom Radiol (NY)*. 2021 Sep;46(9):4467-4475. doi: 10.1007/s00261-021-03080-1. Epub 2021 Apr 18. PMID: 33870454

224 - Yan J, Ying X, Malhotra A, Talenfeld A, Charalel R, Lee KS, Trost D, Kesselman A. Safety and Efficacy of Microwave Ablation for Hepatocellular Carcinoma in the Setting of Transjugular

Intrahepatic Portosystemic Shunt. *Cardiovasc Intervent Radiol.* 2022 May;45(5):578-581. doi: 10.1007/s00270-021-03012-y. Epub 2021 Dec 2. PMID: 34859308.

ANNEXES

LIST OF FIGURES

Figure 1 : *Number of deaths and age-standardised death rates at the global level by cause of cirrhosis, 1990–2017 From GBD 2017 Cirrhosis Collaborators¹*

Figure 2 (top) : *Representation of an hepatic acinus (left) and an hepatic sinusoid (right), from Gibert-Ramos and al²⁰*

Figure 3 (bottom) : *Electron microscopic study of an hepatic sinusoid (x16 000), from Wisse and al¹⁴*

Figure 4 (top) : *Electron microscopic study of an hepatic sinusoid (x37 000), longitudinal view of pores(*) and sieve plates on an hepatic endothelial cell*

Figure 5 (bottom left) : *Electron microscopic study of an hepatic sinusoid (x40 000), transversal view of pores(*) and sieve plates on an hepatic endothelial cell*

Figure 6 (bottom right) : *Electron microscopic study of an hepatic sinusoid (x41 500), transversal view of pores(*) and sieve plates on an hepatic endothelial cell From Wisse and al¹⁴*

Figure 7 : *Modification in an hepatic sinusoid architecture in a liver with fibrosis, from Bataller and al³⁸*

Figure 8 : *Portal anatomy, from medicalart.johnshopkins.edu, by Natalie Koscal*

Figure 9 : *Etiologies of portal hypertension, from humanbodyanddiseases.com*

Figure 10 : *Representation of splanchnic steal phenomena according to Newby and Hayes theory, with normal circulation (on the left) and steal phenomena in patients with cirrhosis and portal hypertension (on the right), from Newby and al⁴⁶*

Figure 11 : *Portal hypertension : Porto-systemic venous shunts via gastric and oesophageal varices seen in CT (left) and portography (right).*

Figure 12 : *Portal hypertension : Pre-TIPS scan of one of the patients in our cohort showing right hydrothorax (arrowhead), diffuse ascites (asterisks) and splenomegaly (arrow).*

Figure 13 : *66-year-old patient known for alcoholic cirrhosis: Discovery of a hypoechogenic nodule >10mm during ultrasound surveillance (top) which justified a multiphasic CT scan showing a hypervascular liver nodule in arterial time (bottom left), with a washout in portal time (bottom right) This nodule is highly suspicious of HCC.*

Figure 14 : *68-year-old patient followed for alcoholic and dysmetabolic cirrhosis: MRI discovery of a hypervascular liver nodule at arterial time (left) with washout at portal time and capsular enhancement (right)*

Figure 15 : A 63 year old patient with viral cirrhosis, whose ultrasound revealed a hypoechoic nodule >10mm (top). In the absence of a contributory result on cross-sectional imaging, a contrast ultrasound was performed and found a hypervascular nodule (bottom) without typical washout. Biopsy will provide histological evidence of HCC.

Figure 16 : Diagnostic algorithm for HCC in cirrhotic liver referring to EASL 2018 recommendations, from EASL Clinical Practice Guidelines⁷⁰

Figure 17 : Li-Rads classification (2018), using major and ancillary criteria to classify nodule from LR-1 to LR-5, from ACR Li-Rads V2018 core.

Figure 18 : BCLC staging and treatment strategy in 2022 concerning HCC.

Figure 19 : TIPS : Diagram of an internal porto-caval shunt in a dog (left) and a portal phlebography after the placement of an internal porto-caval shunt (arrowheads) in a dog (right), from Rösch and al¹⁰⁰

Figure 20 : Evolution of TIPS : Spring coil tubing coated with silicone-based co-polymer used by Rösch in animal experimentation (left) and Gore Viatorr expanded polytetrafluoroethylene covered stent (right), from Rösch and al⁹ and Gore Medical internet website.

Figure 21 : TIPS: On the left, opacification of the TIPS, the portal network and the right heart cavities by portography. On the right, opacification of the TIPS on a CT scan acquired at portal time.

Figure 22 : Radiofrequency thermoablation procedure using two straight needles. The needles are positioned within the nodule to be treated; in this case the nodule is positioned near a TIPS.

Figure 23 : Radiofrequency ablation needles : Leveen umbrella-shaped (up) and Cool-tip straight (down), from Chen and al¹⁵¹

Figure 24 : Flow chart

Figure 25 : Clinical, biological and radiological characteristics of patients in the TIPS and n-TIPS groups

Figure 26 : TIPS characteristics in TIPS group

Figure 27 : Nodules characteristics in TIPS and n-TIPS groups

Figure 28 : Thermoablation procedures characteristics in TIPS and n-TIPS group

Figure 29 : SIR Score : Score established by the Society of Interventional Radiology for the classification of complications related to interventional radiology procedures according to their severity.

Figure 30 : Complications characteristics in TIPS and n-TIPS groups

Figure 31 : Overall survival in TIPS and n-TIPS groups during 1-year follow-up.

Figure 32 : Disease-Free Survival in TIPS and n-TIPS groups during 1-year follow-up

Vu, le Président du Jury,
(tampon et signature)



Professeur Éric FRAMPAS

Vu, le Directeur de Thèse,
(tampon et signature)



Docteur Aymeric NICOLAS

Vu, le Doyen de la Faculté,



Professeur Pascale JOLLIET

Titre de Thèse : EFFICACITE ET SECURITE DE LA THERMOABLATION PERCUTANEE DU CARCINOME HEPATOCELLULAIRE CHEZ LES PATIENTS PORTEURS DE TIPS : UNE ETUDE MONOCENTRIQUE RETROSPECTIVE CONTROLEE

RESUME

Introduction : La thermoablation hépatique du CHC chez les patients porteurs de TIPS est une technique qui pose aujourd'hui encore la question de sa sûreté sur un foie déportalisé et hyperartérialisé. Par ailleurs, l'efficacité de la thermoablation du CHC chez les patients porteurs de TIPS n'a jamais été investiguée par des études contrôlées malgré plusieurs hypothèses physiopathologiques pouvant faire suspecter une insuffisance de traitement ou une récurrence exacerbée dans cette population.

Matériel et méthodes : Entre Décembre 2008 et Septembre 2020, 34 patients porteurs de TIPS (66 nodules) et 34 patients non-porteurs de TIPS (84 nodules) ayant été traités par thermoablation hépatique pour un CHC ont été inclus et répartis en deux groupes. Les complications per et post-procédures, la survie et la survie sans récurrence ont été recueillies et analysées rétrospectivement.

Résultats : Le taux de complications était de 7.5% dans le groupe TIPS et 6% dans le groupe n-TIPS (p :0,75). Les courbes de Kaplan-Meier ne montraient pas de différence significative de survie et de survie sans récurrence à 1an entre les deux groupes (respectivement p : 0,09 et p : 0,14).

Conclusion : La thermoablation du CHC chez les patients porteurs de TIPS apparaît comme une technique sûre dont l'efficacité ne semble pas différer de celle observée chez les patients naïfs de TIPS.

MOTS-CLES

CHC (Carcinome Hépatocellulaire) ; TIPS (Transjugular Intrahepatic Portosystemic Shunt) ; Thermoablation percutanée ; Radiofréquence ; Micro-ondes ; Heat-sink effect